

THE CERVICAL SYNDROME

Publication Number 334
AMERICAN LECTURE SERIES®

A Monograph in
The BANNERSTONE Division of
AMERICAN LECTURES IN ORTHOPAEDIC SURGERY

Edited by
CHARLES WELER GOFF M.D.
Associate Clinical Professor Orthopaedic Surgery
and
Lecturer in Anatomy
Yale University School of Medicine
Visiting Orthopaedic Surgeon Newington Hospital
for Crippled Children
Visiting Professor Physical Anthropology
Hartford Seminary Foundation, Hartford

(Second Edition)

THE CERVICAL SYNDROME

By

RUTH JACKSON, B.A., M.D., F.A.C.S.

*Clinical Assistant Professor
of Orthopaedic Surgery
The University of Texas
Southwestern Medical School, Dallas
Attending Orthopaedic Surgeon
Baylor University Hospital
Formerly Chief of Orthopaedic Surgery
Parkland Hospital
and
Instructor in Orthopaedic Surgery
Baylor University College of Medicine
Dallas, Texas*



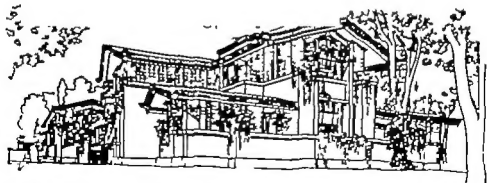

CHARLES C THOMAS PUBLISHER
Springfield Illinois U.S.A

CHARLES C THOMAS PUBLISHER

BANNERSTONE HOUSE

301 327 East Lawrence Avenue, Springfield, Illinois, U.S.A.

Published simultaneously in the British Commonwealth of Nations by
BLACKWELL SCIENTIFIC PUBLICATIONS, LTD OXFORD, ENGLAND

Published simultaneously in Canada by
THE RYERSON PRESS, TORONTO

This book is protected by copyright. No part
of it may be reproduced in any manner with-
out written permission from the publisher

©1956 and 1958 by CHARLES C THOMAS PUBLISHER

First Edition, January 1956

Second Edition, July 1958

Library of Congress Catalog Card Number 58-10274

With THOMAS BOOKS careful attention is given to all details
of manufacturing and design. It is the Publisher's desire to
present books that are satisfactory as to their physical qualities
and artistic possibilities and appropriate for their particular use.
THOMAS BOOKS will be true to those laws of quality that
assure a good name and good will.

Printed in Fort Worth Texas in the United States of America

FOREWORD

THERE are few problems of greater complexity than what the author calls the cervical syndrome. It is truly kaleidoscopic in its ramified clinical manifestations. Many men might have yielded to the temptation of a purely descriptive approach and to handcuff the subject by extensive subdivisions on purely observational grounds. It is in this particular aspect that Dr Jackson's monograph is notably different. In her quest to give the mass of symptoms which meet the eye interpretative meaning she not only draws heavily upon information furnished by the basic sciences, but the whole structure of the work is built upon basic and recognized factors in the field of anatomy and kinetics. In her attempt to establish the causal connections between basic facts and clinical manifestations, she succeeds uncommonly well.

One of these facts is the relation of the much ignored unco-vertebral articulation to foraminal compression. Another is the anatomical relations which the sympathetic nervous system of the cervical spine bears to certain projected localizations of pain.

In perusing the book carefully, as the writer has done, one cannot help but credit Dr Jackson of having developed on the foundation of basic facts a clear cut pattern of logical coherence between the manifestation and background which should do much for the understanding of a most difficult clinical entity.

This present monograph is preceded by a number of publications and instructional courses pertaining to this subject which Dr Jackson has given for a number of years. Her very large clinical experience well documented in this

book enjoins the reader to give serious consideration to her statements.

It has been my privilege to know Dr Jackson for many years and to follow the keen interest she has taken in this subject and the earnest and intensive studies she has devoted to it. They have made her one of the foremost authorities in this specific field

A. STEINDLER, M D

Iowa City, Iowa

CONTENTS

	<i>Page</i>
FOREWORD	v
<i>Chapter</i>	
1 INTRODUCTION	3
2 ANATOMY	4
Mobility	4
Joints	11
Bodies of the Cervical Vertebrae	18
Areas of Greatest Stress and Strain	20
The Intervertebral Foramina	26
The Cervical Nerves	28
The Sympathetic Nervous System	30
The Vertebral Artery	32
The Dura Mater Spinalis	33
3 THE MECHANISM OF CERVICAL NERVE ROOT IRRITATION	35
Subluxations	35
Foraminal Spurs	37
Fractures	40
Dislocations	44
The Role of the Cervical Disc	45
Other Factors	51
Location and Degree of Irritation	54
4 ETIOLOGY	58
The Whip-lash Injury	59
Unilateral Subluxations	64
Fractures and Dislocations	64
Abnormal Laxness of Joint Structures	65
Postural and Occupational Attitudes	66
Degenerative Changes	66
Inflammatory Conditions	69
Anomalies	78
Other Factors	79

5	DIAGNOSIS	81
	History and Symptoms	81
	Classification of Patients	85
	Examination	86
	X Ray Findings	94
	Lateral Views	94
	Oblique Views	111
	Anteroposterior Views	114
	Myelographs	118
	Shoulder Films	121
6	DIFFERENTIAL DIAGNOSIS	124
7	TREATMENT	135
	Measures Used in Treatment	137
	Heat	137
	Massage	138
	The Injection of a Local Anesthetic	138
	Traction	140
	Motorized Intermittent Traction	141
	Hand Controlled Intermittent Traction	146
	Continuous Traction	149
	Immobilization	152
	Posture Correction	153
	The Cervical Contour Pillow	157
	Drugs	157
	Psychotherapy	162
	Treatment of Specific Conditions	162
	CONCLUSIONS	173
	REFERENCES	175
	INDEX	178

THE CERVICAL SYNDROME

INTRODUCTION

THE term *Cervical Syndrome* is used to signify a group of symptoms and clinical findings which occurs as a result of irritation or compression of the cervical nerve roots in or about the intervertebral foramina before they divide into anterior and posterior primary rami. The word *syndrome* has been used with many other descriptive words to indicate special conditions at specific locations when in reality the true pathology involves the nerve roots themselves. The vast number of these syndromes which are concerned with head, neck, shoulder and arm pain and disabilities are somewhat confusing if one attempts to rationalize concerning their etiological significance.

An understanding of the anatomy of the cervical spine and of the mechanism involved in cervical nerve root irritation will clarify some of the confusion and will assure treatment directed toward the true causative factors.

The development of the cervical portion of the spine and the many congenital anomalies which occur are well described by Hadley in his book *The Spine*¹⁰. The excellent anatomico-radiographic reproductions in this book should be studied by all who are interested in the cervical spine.

Chapter 2

ANATOMY

THE cervical spine has certain definite characteristics which make it more subject to injury than any other portion of the vertebral column. It is vulnerably placed between the dorsal spine, which is relatively immobile, and the skull which is a weight that must be balanced on the cervical spine and which is held in place by the supporting capsular ligamentous and muscular structures. It is necessary because of the special sense organs of sight and hearing that the neck have a great range of motion in all directions. The position and the mobility of the neck are therefore two important factors in its vulnerability to injury.

MOBILITY

The mobility of the cervical spine is dependent upon the composite motion between all the vertebrae and not upon the small amount of motion which occurs between any two of them. The slight flexibility of the intervertebral discs, the shape and inclination of the primary articular processes and their incomplete apposition as well as the slight laxity of the ligamentous and capsular structures determine the range of normal motion.

The special architectural design of the atlas and axis, or the first two cervical vertebrae, permits nodding rotation and lateral bending movements of the head. The head and atlas move primarily as one unit on the axis in rotation and lateral bending movements. Due to the shape of the atlanto-occipital articulations and the laxness of their joint capsules

nodding movements are fairly free. The range of backward movement is greater than the range of forward movement.

The motion between the atlanto-axial joints takes place around transverse, anteroposterior and vertical axes. Nodding or bending the head forward and backward, occurs about the transverse axis. Bending the head sideways occurs about an anteroposterior axis which is inclined upwards and forwards so that when the head is bent to one side the face is slightly turned towards the opposite side. Rotation of the head occurs around a vertical axis (Figure 1)

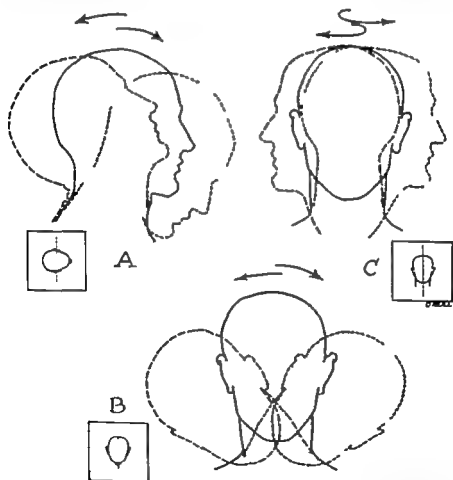

FIGURE 1. Axes of motion (A) Nodding occurs about a transverse axis. (B) Lateral bending occurs about an anteroposterior axis. (C) Rotation occurs about a vertical axis.



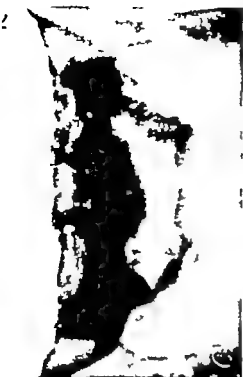

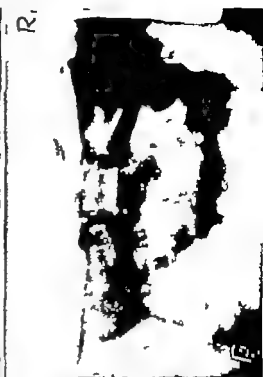

←FIGURE 2 Radiographs of the first two cervical vertebrae which show the relationship of the lateral masses of the atlas to the odontoid process of the axis. The heads are straight in (A) and (C). The head is rotated to the left in (B) and in (D) the head is rotated to the right. There is no change in the relationship of the atlanto-axial joints, and the lateral masses maintain a constant relationship with the odontoid process in radiographs.

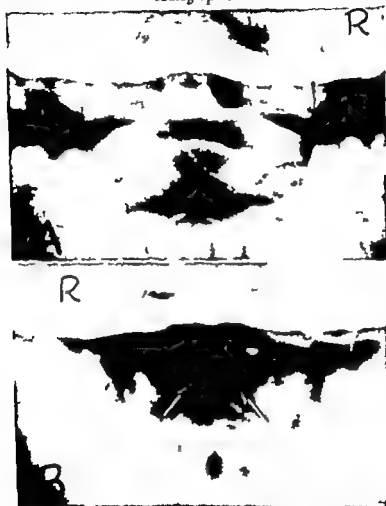

FIGURE 3 Fracture of the base of the odontoid process with lateral tilting toward the left lateral mass of the atlas is shown in the radiograph in (A). This patient, age nine, was hit in the back of the neck with a stick when he was in a stooped position. It was necessary eventually to fuse the first and second vertebrae.

A rudimentary disc between the odontoid process and the body of the axis is shown in (B). This patient, age eight and a brother of the patient shown in (A), fell out of bed. Note the line of decreased density at the base of the odontoid, the shape of the odontoid and the relationship of the lateral masses to the odontoid and to each other.

As rotation of the head and atlas takes place upon the axis the inferior facets of the atlas slip forward and backward over the superior facets of the axis. As one watches this rotatory movement it can be seen that the lateral masses of the atlas change their relationship to the odontoid process. Turning the head to the left, let us say, causes the anteromedial surface of the right lateral mass, or articular process of the atlas to approach the odontoid process, while on the left side the posteromedial surface of the left lateral mass approaches the odontoid process. In radiographic films the relationship of the lateral masses of the atlas to the odontoid process appears the same as if the head and atlas had not been rotated (Figure 2). Any appreciable disproportion between the lateral masses of the atlas and the odontoid process of the axis as seen in radiographs is due to a lateral subluxation of the atlas on the axis, to a fracture-displacement of the odontoid process or to a congenital anomaly (Figure 3(A)&(B)).

The articular surfaces of the lateral masses of the atlas and the superior articular processes of the axis are not at full apposition when the head is facing straight forward, so that slight tilting of the head to one side is the position of greatest ease and stability.²

Motion in the other cervical joints consists of forward flexion, hyperextension, lateral bending and rotation. Here, also the primary or posterior articulations are not in true apposition when the head faces straight ahead so that the position of ease and stability occurs when the head and neck are tilted slightly to one side.

Movement in the cervical area is very free when that portion of the spine is considered as a whole. The plane of the articular surfaces facilitates flexion and hyperextension but prevents lateral bending to occur without some degree of rotation, or rotation to occur without some degree of lateral bending (Figure 4A&B). Forward bending of the neck causes each of the spinous processes to separate

from each other, whereas hyperextension causes them to approximate each other. Fielding⁸ has shown by cineradiography that there appears to be a gliding movement between the vertebral bodies, which is due, of course, to the elasticity of the nucleus pulposus of the intervertebral disc which tends to equalize the pressure in each disc as the bending movements take place.⁸ The arrangement of the



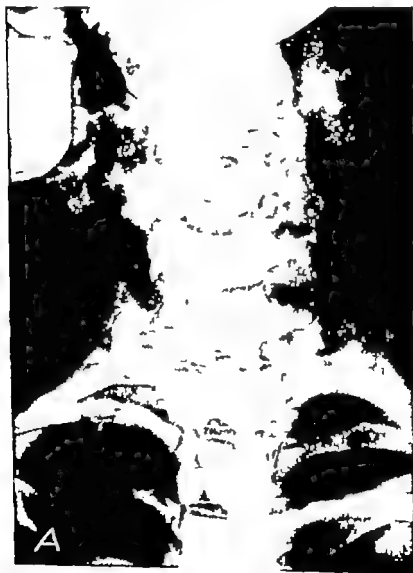

FIGURE 4A. Anteroposterior x-ray film of cervical spine made with the neck in rotation. Rotation is accompanied by lateral bending.

As rotation of the head and atlas takes place upon the axis the inferior facets of the atlas slip forward and backward over the superior facets of the axis. As one watches this rotatory movement it can be seen that the lateral masses of the atlas change their relationship to the odontoid process. Turning the head to the left let us say, causes the anteromedial surface of the right lateral mass, or articular process of the atlas, to approach the odontoid process, while on the left side the posteromedial surface of the left lateral mass approaches the odontoid process. In radiographic films the relationship of the lateral masses of the atlas to the odontoid process appears the same as if the head and atlas had not been rotated (Figure 2). Any appreciable disproportion between the lateral masses of the atlas and the odontoid process of the axis as seen in radiographs is due to a lateral subluxation of the atlas on the axis, to a fracture-displacement of the odontoid process or to a congenital anomaly (Figure 3(A)&(B)).

The articular surfaces of the lateral masses of the atlas and the superior articular processes of the axis are not at full apposition when the head is facing straight forward, so that slight tilting of the head to one side is the position of greatest ease and stability.*

Motion in the other cervical joints consists of forward flexion, hyperextension, lateral bending and rotation. Here, also the primary or posterior articulations are not in true apposition when the head faces straight ahead, so that the position of ease and stability occurs when the head and neck are tilted slightly to one side.

Movement in the cervical area is very free when that portion of the spine is considered as a whole. The plane of the articular surfaces facilitates flexion and hyperextension but prevents lateral bending to occur without some degree of rotation or rotation to occur without some degree of lateral bending (Figure 4A&B). Forward bending of the neck causes each of the spinous processes to separate

abnormal range of motion or slipping between the articular surfaces.

JOINTS

The lateral atlanto-axial joints are inclined slightly laterally and downward and are known as plane joints (Figure 5). The inferior articular surface of each lateral mass of the atlas is somewhat concave to conform to the convex articular surface of the superior facets of the axis. The superior facets of the axis are placed on the body and pedicles and it is through them that the weight of the head is transmitted from the lateral masses to the vertebral bodies below.

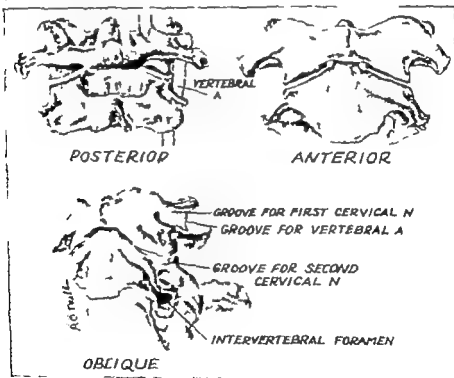

FIGURE 5 Atlanto-axial articulations.

The medial atlanto-axial joint or the articulation of the odontoid process with the atlas, is a pivot joint with two synovial cavities, one between the anterior arch of the atlas and the odontoid process and the other between the pos-

fibers within the discs definitely restricts movement between adjacent vertebral bodies, but a minimum amount of motion does occur in all directions.

The ligamentous and capsular structures are somewhat lax to permit a normal range of motion. Undue laxness gives rise to subluxations of the articulations, or allows an



FIGURE 4B. Anteroposterior x ray film of cervical spine made with the neck in lateral bending. Lateral bending is accompanied by rotation.

toid process which occur as a result of minimum trauma, as well as for the so-called epiphyseal separations of the odontoid processes which occur in children (Figure 3(B)). Other congenital anomalies of these two vertebrae are well described and illustrated in Hadley's book *The Spine*.¹⁰

The joints of the cervical spine below the atlanto-axial articulations are of special design. In the dorsal and lumbar areas of the spine there are three articulations between each two adjacent vertebrae: the two posterior or apophyseal joints and the secondary cartilaginous joint or the intervertebral disc. In the cervical area, however, there are two interbody articulations. Or a total of five articulations between each two vertebrae (Figure 9).

The posterior joints are formed by the articular processes of the vertebral arches. The articular surfaces of these joints are almost flat and the planes of the joints face obliquely upward at an angle of approximately forty-five degrees, except between the second and third vertebrae where the angle of inclination varies (Figure 7).

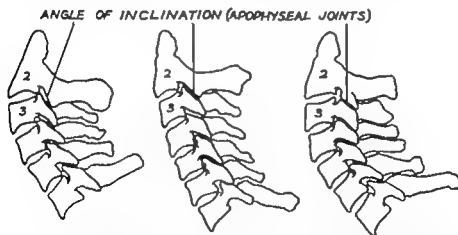

FIGURE 7 Angle of inclination of the posterior or apophyseal joints. Note variations between C2 and 3 (Tracings of x-ray films.)

The intervertebral discs are unusual in the cervical area. The vertical diameter or the height of the discs is two or three times greater at the anterior margins than at the pos-

terior surface of the odontoid and the transverse ligament of the axis (Figure 6)

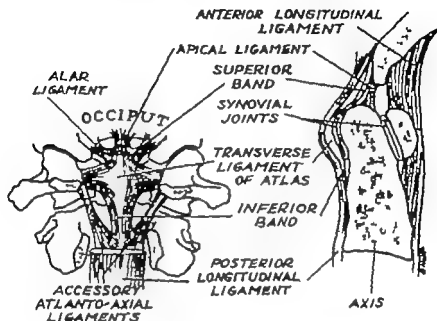

FIGURE 6. Atlanto-axial ligaments. Note the thickness of the transverse ligament.

Excessive movement in the atlanto-axial joints in any direction is checked by the special ligaments of these vertebrae (Figure 6). These check ligaments, including the capsular ligaments, are very strong and are responsible for maintaining the head and atlas in their proper relationship to the axis. The odontoid process of the axis provides a pivot primarily and does not by itself prevent luxation of the head and atlas on the axis. Anterior dislocation of the atlas on the axis can occur only when the restraining ligamentous and capsular structures are torn. Posterior dislocation can occur only if these structures are torn and there is a fracture of the anterior arch of the atlas, or if there is a fracture of the odontoid process.

A rudimentary disc may be found between the odontoid process and the body of the axis in some instances. This accounts for some of the fracture-dislocations of the odo-

bodies of the vertebrae and the corresponding beveled areas on the inferior surfaces (Figure 9)

Von Luschka³⁰ described these articulations in 1858 as true joints with capsules, synovial linings and articular cartilage. He gave them the name of hemiarthroses inter-

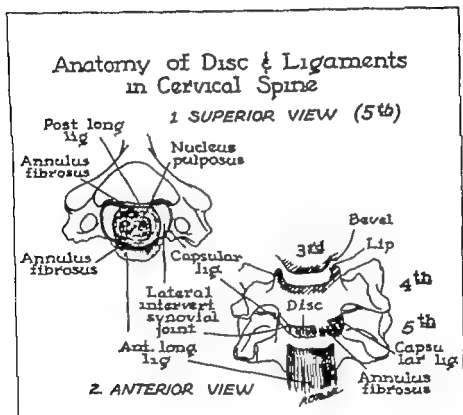

FIGURE 9 Intervertebral disc and lateral intervertebral joints. Disc does not extend to lateral side of vertebral bodies because of the lateral intervertebral joints.

vertebrales laterales." Trolard³¹ described them in 1892 and called them articulations uncovertebrales. Cunningham's *Text Book of Anatomy*³ points out that the articular processes of the atlas and the superior articular processes of the axis are placed on the body and pedicles rather than at the junction of the pedicles and laminae as they are in the other areas of the spine. The atlanto-occipital and the

terior margins, which permits a normal forward curve in the cervical area of the spine and permits the discs to conform to the contour of the vertebral bodies. This characteristic occurs in the lumbar area, but for the most part to a lesser degree (Figure 8)

The nucleus pulposus of a cervical disc is placed slightly anterior to the middle of the disc. The annulus fibrosus of the disc is thicker posteriorly than it is anteriorly and it bulges or protrudes anteriorly beyond the adjacent vertebral bodies (Figure 8)

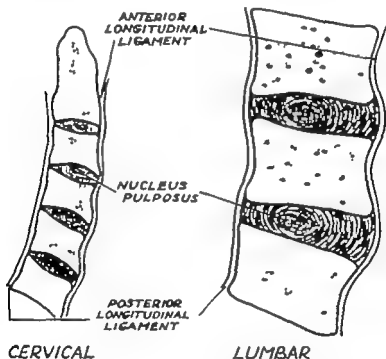

FIGURE 8 Median section of cervical and lumbar vertebrae to show position of nucleus pulposus and vertical diameter of discs.

The cervical discs do not extend to the lateral and posterolateral margins of the vertebral bodies, in as much as there are interbody articulations located at these areas. These interbody articulations are formed by the upward posterolateral projections on the superior surfaces of the

ligament extends across their curved posterolateral margins. The capsular ligaments arise from the posterolateral surfaces of the vertebral bodies and from the deep layer of the posterior longitudinal ligament which is a strong two-layered structure in the cervical area. The superficial layer of the posterior longitudinal ligament covers the capsular ligaments posteriorly and laterally. The capsular ligament passes obliquely across the margins of the interbody joints to gain attachment close to the margin of the upward lateral projection of the adjacent distal vertebra (Figure 11). This provides for a more extensive proximal attachment of the ligament than distal attachment. The capsular ligaments are short and taut, and therefore, lack the laxity which is characteristic of the capsules of the posterior joints.

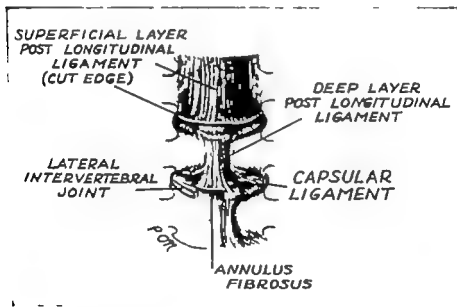

FIGURE 11 The two-layered posterior longitudinal ligament and the capsular ligaments of the lateral intervertebral joints.

The presence of a space between the articular surfaces of the posterolateral areas of the vertebral bodies is shown in Figure 12. A radio-opaque material was injected into some of the interbody articulations of a specimen and then

atlanto-axial joints correspond to the small joints between the bodies of the other cervical vertebrae rather than to the posterior articular processes. This arrangement leaves the first and second nerve roots lying posterior to the lateral joints without intervertebral foramina (Figure 10A). The other nerve roots lie anterior to the posterior articulations and posterior to the joints between the lateral portion of the vertebral bodies or within definite foramina or canals (Figure 10(B)).

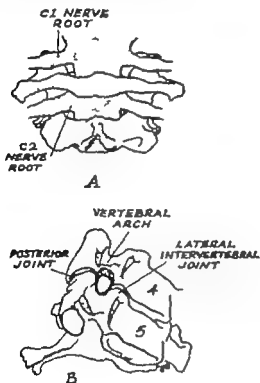

FIGURE 10. Intervertebral foramina (A) First and second nerve roots have no foramina. (B) Typical foramen showing the boundaries of a nerve root.

Bovill,³ in 1950 attempted to refute the existence of these lateral interbody joints as true synovial joints. However a study of gross specimens reveals the presence of articular cartilage on the adjacent surfaces of the upward posterolateral projections and the beveled inferior areas of the vertebral bodies. The medial boundary of these articular areas is the intervertebral disc, and a well defined capsular

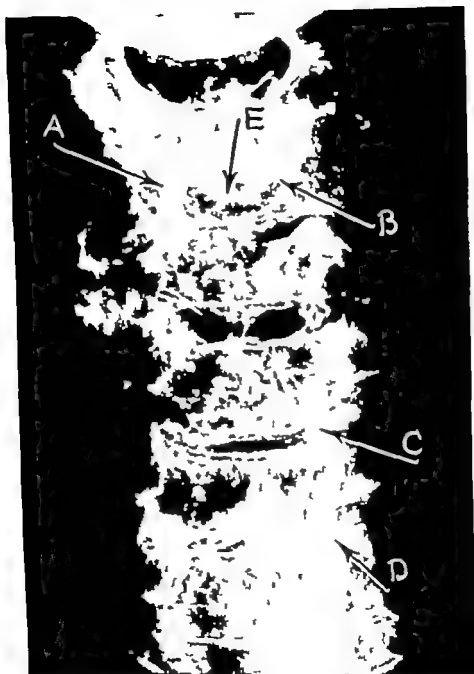

FIGURE 12 Arthrograph of a cervical spine. Radio-opaque material was injected into the lateral interbody joints at (A) (B) (C) and (D). The material has remained within the joints at (A) (B) and (C). At (D) the material has spread into the crevices of the degenerated disc. The material was injected into the disc at (E).

radiographs were made of the specimen. Marked degenerative changes of the disc between the sixth and seventh vertebrae can be seen. Here the radio-opaque material has spread through the crevices of the disc, indicating that marked degenerative changes in a disc disrupt the medial boundaries of the corresponding interbody joints. Later dissection of this area revealed the marked degeneration of the disc and of the interbody joints. The articular surfaces of the joints presented a typical gross picture of chondromalacia, and there were spur formations at the margins of the joints.

These joints are of great significance in the mechanism of cervical nerve root irritation because of their close proximity to the nerve roots as they pass through the intervertebral canals (Figure 10(B)).

The author prefers to call these articulations between the posterolateral surfaces of the bodies of the vertebrae the lateral intervertebral joints" or the lateral interbody joints to distinguish them from the posterior or apophyseal joints. It is possible that these interbody joints are evolutionary remnants of the synovial joints between the cervical vertebrae of lower vertebrates such as birds. They do not occur in the Canidae but they are present in the Primates.

BODIES OF THE CERVICAL VERTEBRAE

The bodies of the cervical vertebrae are flat posteriorly between the lateral intervertebral joints, whereas the anterior surfaces are curved with the inferior margins jutting downward (Figure 13).

The vertical diameter of the posterior portion of the bodies is slightly greater than the vertical diameter of the anterior portion. This is a contributing factor in the difference between the vertical diameter anteriorly and posteriorly of the intervertebral discs. To assure a forward curve of the cervical spine it is necessary that the vertical

posterior surface of the body of the second cervical vertebra and a line $A'B'$ drawn parallel to the posterior surface of the body of the seventh cervical vertebra intersect each other at the level of the interspace between the fourth and fifth vertebrae. This indicates that the point of greatest stress and strain occurs at the level of the fourth and fifth articulations in hyperextension. In the flexed position the line AB and the line $A'B'$ intersect each other at the level of the interspace between the fifth and sixth cervical vertebrae.



FIGURE 14A Areas of greatest stress and strain. Point of intersection of lines AB and $A'B'$ indicates level of greatest stress and strain in hyperextension (A)

A SURFACES OF 4th CERVICAL VERTEBRA

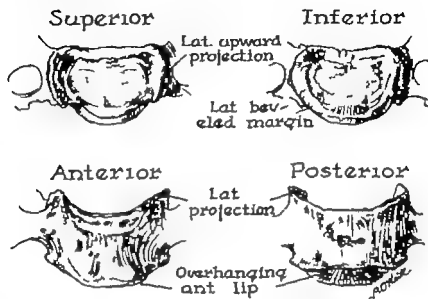

FIGURE 13 Vertebral bodies.

diameter of the anterior portion of the disc be two or three times greater than it is posteriorly (Figure 8)

AREAS OF GREATEST STRESS AND STRAIN

The joints between the sixth and seventh cervical vertebrae are the first freely movable joints above the dorsal area, but the joints between the sixth and fifth and between the fifth and fourth vertebrae are more vulnerable to stress and strain and to injury than are any of the other joints. This can be illustrated on lateral x ray films made with the neck in hyperextension and in flexion (Figure 14A&B). In the position of hyperextension the joints between the fourth and fifth vertebrae are at the apex of the forward curve of the cervical spine, whereas the joints between the fifth and sixth vertebrae are at the apex of the backward curve of the cervical spine when the neck is in flexion. In the hyperextended position a line AB drawn parallel to the



FIGURE 15 (A) and (B) Areas of maximum stress and strain altered by fixation of vertebrae. Films (A) and (B) were made in 1946. Films (C) and (D) (See page 24) were made in 1953. Films (E) and (F) (See page 25) were made in 1957. Note progressive hypertrophic and degenerative changes and alteration in the points of maximum stress and strain as further fixation has occurred.

brae, which indicates that the greatest amount of stress and strain occurs at this level when the neck is in flexion.

Limitation of motion of the cervical spine from muscle spasm or fixation however, will alter the point of greatest stress and strain depending on the degree and level of motion and the area of fixation. In Figure 15(A)&(B) it can be seen that there is degeneration of the intervertebral discs between C4 and C5, and C5 and C6 with narrowing of the discs and hypertrophic changes. In hyperextension the apex of the forward curve is at the body of C4. There



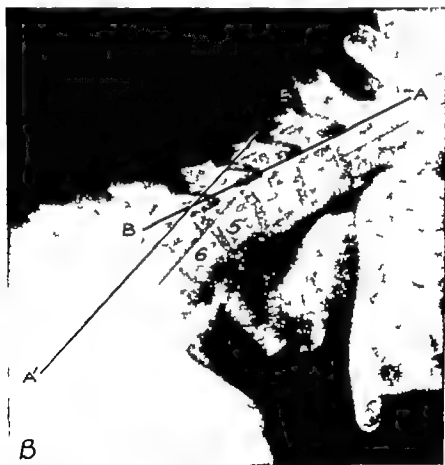

FIGURE 14B. Areas of greatest stress and strain. Point of intersection of lines AB and A'B indicates level of greatest stress and strain in flexion (B)

FIGURE 15 (E) and (F) (See legend page 33)

FIGURE 15 (C) and (D) (See legend page 23)

be considered under mechanism of cervical nerve root irritation.

The second cervical nerve, as it leaves the dura, passes

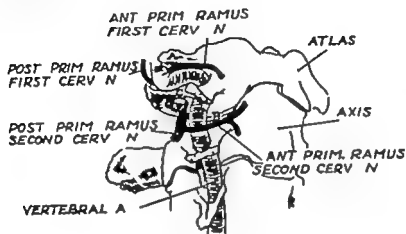

FIGURE 16. Relationships of first and second nerve roots.

laterally for a short distance of approximately one quarter of an inch. Here it rests on the midportion of the medial margin of the atlanto-axial articulation. It then follows the margins of this joint laterally and slightly downward. It lies beneath the posterior arch of the atlas until it turns posteriorly within the upper neck muscles. Its close proximity to the lateral joint and the posterior arch make it potentially vulnerable to irritation or compression as can be seen in Figure 16.

The intervertebral foramina formed by the other cervical vertebrae are bony canals which are somewhat ovoid in shape and which have greater vertical diameters than anteroposterior diameters. The roofs and floors of the foramina are formed by the grooves in the roots of the adjacent vertebral arches. The inferior groove of the proximal root is wider than the superior groove of the inferior root so that the roofs are definitely wider than the floors (Figure 10(B)). The posterior walls of the canals are formed by the adjacent posterior articular processes but primarily by the superior articular processes of the distal vertebrae. The

is fixation of C4, 5 and 6 which decreases the backward curve when the neck is in flexion so that the point of greatest stress and strain falls at the level of C6 and 7. However as the degenerative processes progress one can see that the points of greatest stress and strain are altered again, and ligamentous instability is demonstrable above the area of fixation (Figure 15(C) and (D)). This may be due to sprain of the ligamentous and capsular structures at this area, as was true in this case, or it may be due to a compensatory mechanism resulting from an attempt by these joints to take over the function of the fixed areas of the neck.

Radiographs of this cervical spine made in 1957 illustrate further degenerative changes and fixation. The only demonstrable motion present occurs between the atlanto-occipital joints and perhaps a very minimal amount between the atlanto-axial joints. The points of maximum stress and strain with further fixation have shifted upward (Figure 15 (E) and (F)).

THE INTERVERTEBRAL FORAMINA

The absence of posterior articulations between the head and atlas and between the atlas and axis leaves the first two nerves without actual intervertebral foramina, as stated above. However their relationship to adjacent bony structures is important.

The first nerve root leaves the dura at right angles and the nerve passes immediately over the lateral portion of the posterior arch of the atlas. It lies directly beneath the vertebral artery for a short distance as the artery courses around the base of the lateral mass of the atlas to enter the dura. It then lies behind the artery before it turns backward to supply the sub-occipital muscles (Figure 16). The superior articulation of the atlas overhangs the artery and nerve root posteriorly—an important anatomical fact to

be considered under mechanism of cervical nerve root irritation

The second cervical nerve, as it leaves the dura, passes

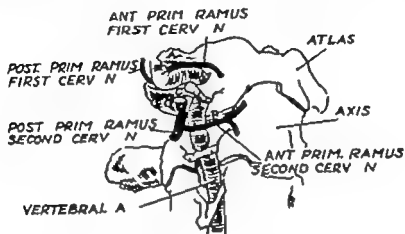

FIGURE 16. Relationships of first and second nerve roots.

laterally for a short distance of approximately one quarter of an inch. Here it rests on the midportion of the medial margin of the atlanto-axial articulation. It then follows the margins of this joint laterally and slightly downward. It lies beneath the posterior arch of the atlas until it turns posteriorly within the upper neck muscles. Its close proximity to the lateral joint and the posterior arch make it potentially vulnerable to irritation or compression as can be seen in Figure 16.

The intervertebral foramina formed by the other cervical vertebrae are bony canals which are somewhat ovoid in shape and which have greater vertical diameters than anteroposterior diameters. The roofs and floors of the foramina are formed by the grooves in the roots of the adjacent vertebral arches. The inferior groove of the proximal root is wider than the superior groove of the inferior root so that the roofs are definitely wider than the floors (Figure 10(B)). The posterior walls of the canals are formed by the adjacent posterior articular processes but primarily by the superior articular processes of the distal vertebrae. The

anterior walls are formed by the lateral portion of the bodies of the adjacent vertebrae and the margins of the intervening interbody articulations. The anterior walls are of great significance from a mechanical standpoint, in as much as the nerve roots pass directly over and are in intimate contact with the margins of the lateral interbody joints. The gliding motion which occurs between these joints whenever the head and neck are turned or moved in any direction subjects the nerve roots to irritation if there is any mechanical derangement present.

The nerve roots lie on the floor of the canals and fill their anteroposterior diameter completely. The upper one-eighth to one fourth of the foramina, or the canals, is filled with areolar and fatty tissues and small veins. Small spinal arteries which are branches from the vertebral artery pass back through the intervertebral foramina to enter the vertebral canal. Minute branches from the spinal nerves, which are known as recurrent meningeal nerves, pass back through the intervertebral foramina, also.

THE CERVICAL NERVES

The cervical nerves are formed by the union of dorsal and ventral fibers, or roots, which arise on the corresponding surfaces of the spinal cord. These fibers, for the most part, leave the cord within the spinal canal on a level with the body of the corresponding vertebra. This means that there is not usually a continuous flow of nerve fibers from the cord but a short interval between each group of fibers. These short intervals or spaces are on a level with the intervertebral discs.

Figure 17 is a sketch of the ventral and dorsal surfaces of the cervical spinal cord and the corresponding nerve roots. It can be seen that the upper fibers of each nerve root pass obliquely downward with decreasing degrees of obliquity to join the lower fibers at the lateral portion of the spinal canal where the ventral and dorsal fibers pierce

VENTRAL NERVE ROOTS

Anterior
median
fissure

Dura
mater

Arachnoid

Dural sheath
of nerve

*Patricia
O'Neill*

DORSAL NERVE ROOTS

FIGURE 17 Ventral and dorsal nerve roots. Note intercommunication of nerve root fibers.

anterior walls are formed by the lateral portion of the bodies of the adjacent vertebrae and the margins of the intervening interbody articulations. The anterior walls are of great significance from a mechanical standpoint, in as much as the nerve roots pass directly over and are in intimate contact with the margins of the lateral interbody joints. The gliding motion which occurs between these joints whenever the head and neck are turned or moved in any direction subjects the nerve roots to irritation if there is any mechanical derangement present.

The nerve roots lie on the floor of the canals and fill their anteroposterior diameter completely. The upper one eighth to one fourth of the foramina, or the canals, is filled with areolar and fatty tissues and small veins. Small spinal arteries which are branches from the vertebral artery pass back through the intervertebral foramina to enter the vertebral canal. Minute branches from the spinal nerves, which are known as recurrent meningeal nerves, pass back through the intervertebral foramina, also.

THE CERVICAL NERVES

The cervical nerves are formed by the union of dorsal and ventral fibers, or roots, which arise on the corresponding surfaces of the spinal cord. These fibers, for the most part leave the cord within the spinal canal on a level with the body of the corresponding vertebra. This means that there is not usually a continuous flow of nerve fibers from the cord but a short interval between each group of fibers. These short intervals or spaces are on a level with the intervertebral discs.

Figure 17 is a sketch of the ventral and dorsal surfaces of the cervical spinal cord and the corresponding nerve roots. It can be seen that the upper fibers of each nerve root pass obliquely downward with decreasing degrees of obliquity to join the lower fibers at the lateral portion of the spinal canal where the ventral and dorsal fibers pierce

VENTRAL NERVE ROOTS

Anterior
median
fissure

Dura
mater

Arachnoid

Dural sheath
of nerve

Atwood
O'Neill

DORSAL NERVE ROOTS

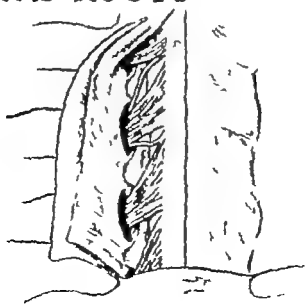

FIGURE 17 Ventral and dorsal nerve roots. Note intercommunication of nerve root fibers.

the dura mater separately. Both sets of fibers are invested with a common dural sheath as they leave the spinal canal. The third to eighth, inclusive, enter the intervertebral foramina immediately. As they enter the openings of the intervertebral canals they are at right angles to the cord. The ventral fibers, or the ventral nerve roots, are in intimate contact with the margins of the lateral intervertebral joints. The posterior fibers, or the posterior nerve roots, are in intimate contact with the posterior superior articular processes of the adjacent distal vertebrae.

Because of their close proximity to the anterior and posterior walls of the intervertebral foramina the cervical nerve roots are extremely vulnerable to compression or to irritation from any mechanical derangement or inflammatory condition in or about the foramina. Such irritation or compression may cause pain and/or sensory and motor disturbances anywhere along the segmental distribution of the nerves.¹⁰

THE SYMPATHETIC NERVOUS SYSTEM

The sympathetic nervous system plays a definite role in the picture of cervical nerve root irritation, also. The cervical nerve roots are composed of motor and sensory fibers only; whereas the dorsal and upper two lumbar nerve roots contain white rami communicantes of the sympathetic nervous system as well. The cervical nerves have their connection with the sympathetic nervous system through the white rami communicantes of the upper two dorsal nerves which join the sympathetic trunk by way of their anterior primary rami and proceed upward to the cervical ganglia. Gray rami communicantes or postganglionic fibers pass from the cervical ganglia to the anterior primary rami of the cervical nerves and are distributed with the divisions of the nerves. Other gray rami communicantes pass directly or indirectly to most of the cranial

nerves and peripheral branches pass to the pharynx, to the heart as cardiomotor nerves, and to the arteries of the head, neck and arms (Figure 18) ^a

Other postganglionic fibers make a communication with the recurrent spinal meningeal nerves before these nerves

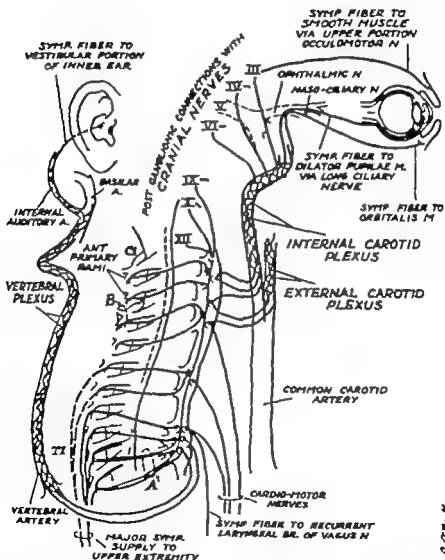

FIGURE 18. The cervical sympathetics. Preganglionic fibers—green. Postganglionic fibers—red. Interruption of preganglionic fibers at A will give paralysis of the cervical sympathetic supply. Irritation at B may cause reflex stimulation of the cervical sympathetics.

P. O. T. R. L.

pass back through the intervertebral foramina to supply the dura and ligamentous structures (Figure 19)

The postganglionic fibers which invest the internal carotid artery give branches to the back of the orbit, the dilator muscle of the pupil and the smooth muscle of the

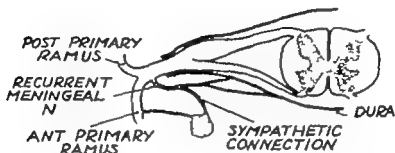

FIGURE 19 A recurrent spinal meningeal nerve and its sympathetic communication.

upper eyelid. Still other postganglionic fibers which surround the vertebral arteries and its branches reach the vestibular portion of the ear (Figure 18) ⁸

It must be remembered that pain-conducting afferent spinal nerve fibers from the blood vessels of the head, neck and upper extremities traverse the sympathetic trunk and communicating rami, also ¹⁸

In the consideration of cervical nerve root irritation these facts are of importance in as much as reflex stimulation of the sympathetics may give rise to symptoms and clinical findings which are secondary to irritation of the cervical nerve roots and which at first thought may confuse the picture.

THE VERTEBRAL ARTERY

The anatomy of the vertebral artery should be considered in this study because of its close relationship to the cervical nerves and to the cervical vertebrae. It is the first branch from the subclavian trunk. It reaches the transverse foramen of the sixth cervical vertebra by passing upwards

and backwards between the scalenus anticus muscle and the lateral border of the longus colli muscle. As it passes through the transverse foramina of the sixth to the second cervical vertebrae it lies directly anterior to the trunks of the cervical nerves and medial to the intertransverse muscles. As soon as the artery has passed through the transverse foramen of the atlas it turns sharply backwards and runs medially around the posterolateral aspect of the superior articular process of the atlas which overhangs it. It then lies in the groove on the upper surface of the posterior arch of the atlas. It then enters the vertebral canal and runs upward through the foramen magnum into the cranial cavity where it pierces the arachnoid and passes to the lower border of the pons to unite with its mate from the opposite side to form the basilar artery.*

The vertebral artery is vulnerable to injury throughout its course in the cervical area when any trauma to the cervical spine occurs. In as much as it is surrounded by a plexus of postganglionic sympathetic nerve fibers, injury to it may give rise to what might seem confusing symptoms.

THE DURA MATER SPINALIS

The dural covering of the spinal cord is firmly fixed at the margins of the foramen magnum to the second cervical vertebra and to the third cervical vertebra. The distal portion of the dural covering blends with the filum terminale externum and extends downward to the back of the coccyx where it is fixed to the periosteum of this bone. Normally it is not fixed to any other part of the spine and it is separated from the walls of the vertebral canal by a space called the *cavum epidurale* which is filled with soft fat and a plexus of thin-walled veins. The spinal dura is, therefore, fairly free and its attachments do not interfere with the free movement of the vertebral column. On either side the spinal nerve roots pierce the dura and carry with

them tubular coverings of the dura mater spinalis, which are called the dural sleeves of the nerve roots

Injuries or inflammatory reactions of the nerve roots or the adjacent structures may result in the formation of adhesions between the dural sleeves and the capsular ligaments adjacent to the nerve roots. The significance of this fact is important in the consideration of the mechanism of cervical nerve root irritation.

Chapter 3

THE MECHANISM OF CERVICAL NERVE ROOT IRRITATION

THE mechanism of cervical nerve root irritation can be understood easily if one keeps in mind this brief review of some of the pertinent anatomical facts concerning the cervical spine.

SUBLUXATIONS

The capsular structures and the accessory ligaments which include the supraspinous ligament, the ligamenta flava, and the anterior and posterior longitudinal ligaments have sufficient laxity to permit a normal range of motion in the joints of the cervical spine. Any undue laxness of these structures permits subluxations which produce alterations in the intervertebral foramina, which in turn may give rise to cervical nerve root irritation.

Posterior subluxations may occur with hyperextension of the neck and result in an anteroposterior narrowing of the midportion of the intervertebral foramina in this manner the postero-inferior margin of the beveled lateral portion of the body of the proximal vertebra approaches the anteromedial portion of the superior facet of the adjacent distal vertebra. Compression of a nerve root occurs, therefore, anteriorly and posteriorly near its midportion as if it were being squeezed by a pincher. A definite decrease in the vertical diameter of the intervertebral foramina occurs, also with posterior subluxations (Figure 20(C))

A posterior subluxation may occur when the neck is

placed in hyperextension, if the spinous process of one vertebra overrides the adjacent distal spinous process. A lever like action occurs which forces the proximal vertebra posteriorly upon the distal vertebra

OBLIQUE VIEWS OF 4th & 5th CERVICAL VERTEBRAE (Diagrammatic)

Shaded Areas Indicate
Intervertebral
Foramina



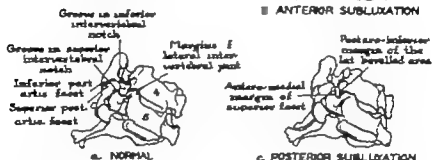

FIGURE 20 The effect of subluxations on the intervertebral foramina.

Anterior subluxations may occur when the neck is in flexion and cause anteroposterior narrowing of the foramina, also but to a much less extent. The anteromedial margin of the inferior facet of the proximal vertebra approaches the posterolateral edge of the lateral projection at the side of the body of the adjacent distal vertebra. However in this instance there is not the same pincher effect as in the posterior subluxations in as much as the compression forces do not approximate each other in the same plane or direction. There is an actual increase in the vertical diameter of the intervertebral foramina with the neck in flexion (Figure 20(B))⁹⁻¹²

Slight alteration in the intervertebral foramina occurs in rotation and lateral bending of the neck and these move

ments may aggravate the symptoms of cervical nerve root irritation

FORAMINAL SPURS

Degenerative changes about the posterior articular processes and the lateral intervertebral joints with the formation of hypertrophic spurs or osteophytes cause further compression of the nerve roots. This is more marked when subluxations occur or with extremes of hyperextension and flexion of the neck. However hypertrophic spurting about these joints does not in itself indicate irritation of the cervical nerve roots in as much as these changes take place over a long period of time and motion between these joints becomes limited gradually. The nerve roots, therefore, have an opportunity to adjust themselves somewhat to their narrowed foramina. In other words, the nerve roots are able to tolerate the narrowing of their

FIGURE 21 Lateral x-ray view (A) of a specimen which appears to have spur formations on the posterior margins of the vertebral bodies of C5 and 6. Oblique view (B) shows narrowing of the intervertebral foramen by the formation of spurs at the margins of the lateral interbody joint. Dissection of this specimen revealed no spur formations on the posterior margins of the vertebral bodies.

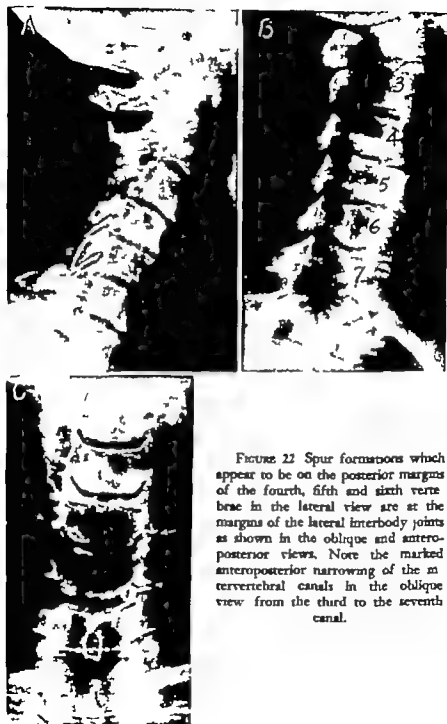

FIGURE 22 Spur formations which appear to be on the posterior margins of the fourth, fifth and sixth vertebrae in the lateral view are at the margins of the lateral interbody joints as shown in the oblique and anteroposterior views. Note the marked anteroposterior narrowing of the intervertebral canals in the oblique view from the third to the seventh canal.

canals which occurs slowly over a long period of time until some other insult occurs such as injury, ischemia, chemical or inflammatory changes.

The most marked hypertrophic changes occur about the margins of the lateral intervertebral joints and about the posterior joints. Hypertrophic changes and spur formations at the margins of the intervertebral disc joints posteriorly are not found usually, although the lateral x-ray films may give that impression (Figures 21 and 22)

These changes at the margins of the lateral intervertebral joints may occur on one or both sides and may involve joints at more than one level. They are found to occur most frequently between the fifth and sixth and the fourth and fifth vertebrae, which are the joints most vulnerable to stress and strain and to injury. However, they may occur at any level (Figure 23)

X-ray films, however do not reveal the true condition

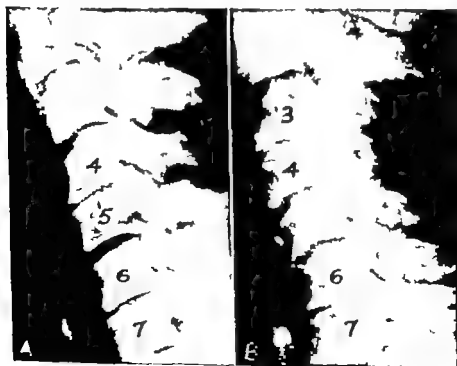

FIGURE 23 Hypertrophic changes and narrowed intervertebral discs at various levels.

nor the extent of the changes. Frequently radiographs are considered to be normal when there is definite pathology present. Figure 24A is a lateral view of a cervical spine which shows a pin placed in the lateral intervertebral joint posteriorly. Figure 24B is a semi-oblique view which shows the lateral intervertebral articulation and the position of the pin within the joint. Dissection of this specimen revealed that there was marked bulging posterolaterally of this joint. The articular surfaces showed marked chondromalacic changes, and there were marginal spurs present which accounted for the bulging of the joint. Similar changes were present between the fourth and fifth vertebrae in this specimen. Certainly the radiographs do not indicate the extent of the pathology which was present.

By the time foraminal spurs can be demonstrated radiographically the amount of foraminal narrowing is much greater than can be seen due to the marked hypertrophy or thickening of the capsular ligaments. The nerve roots in these narrowed canals may become flattened to conform to the anteroposterior narrowing of the foramina or they may be crowded into the distal part of the canals to avoid the foraminal encroachment. Adhesions form between the dural sleeves of the nerve roots and the adjacent structures so that extremes of neck motion produces a pull or tug upon the dural sleeves of the nerve roots to add further irritation of the nerve roots.¹⁸

FRACTURES

Compression or irritation of a nerve root may be caused by various types of fractures of the cervical vertebrae. Swelling and hemorrhage into the joints or displacement of a fragment of bone may be responsible for foraminal narrowing. A fracture of a posterior facet or of a vertebral arch causes a mechanical derangement of the intervertebral canals (Figure 25(A)&(B)). These fractures are often



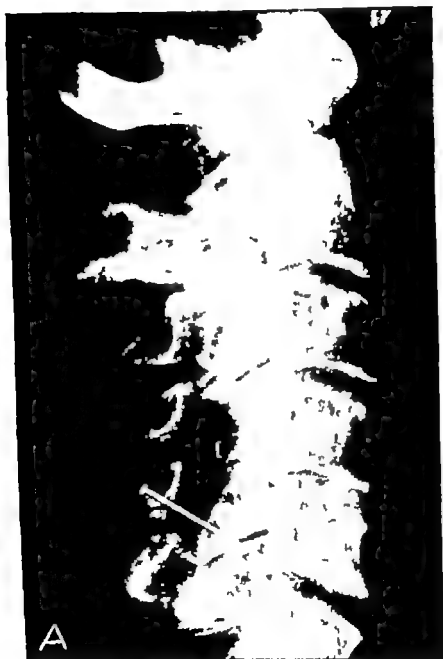

FIGURE 24A. Lateral x-ray of a specimen. A pin was placed in the posterior portion of the lateral intervertebral joint in (A). Position of pin can be seen within the joint in (B).



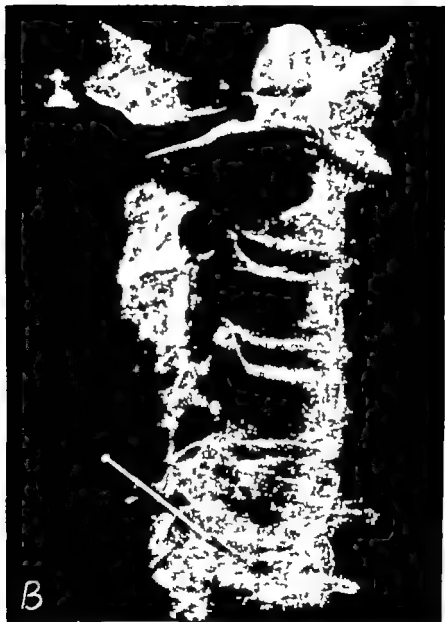

FIGURE 24B Semioblique x-ray of specimen. A pin was placed in the posterior portion of the lateral intervertebral joint in (A). Position of pin can be seen within the joint (B)

difficult to demonstrate in the usual radiographs, and frequently they cannot be seen in films made immediately following an injury. Flexion-oblique views and lateral-oblique views to show the posterior facets are necessary to demonstrate these fractures.

Crushing fractures of the vertebral bodies may cause backward displacement of the posterior fragment to alter the intervertebral foramina as well as the vertebral foramen. Such a displaced fragment may cause pressure upon the spinal cord and upon the origin of the nerve root fibers (Figure 25C).

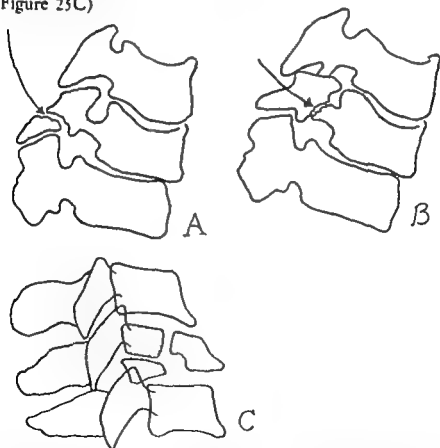

FIGURE 5 A fracture of a posterior facet (A) or of a vertebral arch (B) permits forward luxation of the involved vertebra and causes marked derangement of the intervertebral canals formed by that vertebra and the contiguous vertebrae. A posteriorly displaced fragment of a vertebral body causes narrowing of the intervertebral foramina and of the vertebral foramen (C).

Fractures of the lateral superior facets and of the posterior arch of the atlas may cause compression of the first nerve root and of the vertebral artery. Fracture of the facets of the atlanto-axial articulation and of the lamina of the axis may cause irritation of the second nerve root (Figure 26). The close proximity of the vertebral arteries to the lateral masses of the atlas and to the superior facets of the axis makes these arteries extremely vulnerable to injury when fractures occur at these areas.



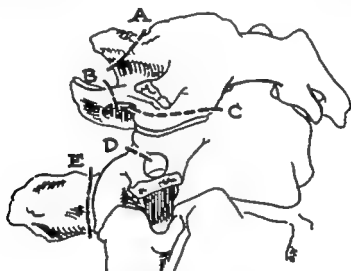

FIGURE 26. Fractures of the atlas and axis which may cause nerve root compression. (A) Fracture of superior facet of atlas may cause pressure on C1 nerve root. (B) Fracture of the posterior arch of the atlas may cause compression of either C1 or C2 nerve root. (C) Fracture of the inferior facet of the atlas may cause irritation of C2 nerve root. (D) Fracture of the superior facet of C2 may irritate C2 or 3 nerve root. Fractures of the lamina of the axis (E) may produce swelling and hemorrhage with irritation of C2 and 3 nerve roots.

DISLOCATIONS

Dislocation of one vertebra upon another without any fracture of the posterior structures occurs in rare instances. A certain amount of cord compression and of nerve root

compression is inevitable. As the inferior facets are displaced forward over the superior facets of the adjacent distal vertebra the nerve roots may be compressed into the bottom of the intervertebral canals by the tips of the inferior facets, or they may be compressed between the inferior facets and the upward lateral projections of the adjacent distal vertebra.

THE ROLE OF THE CERVICAL DISC

All too frequently we hear the term "cervical disc" used as a diagnostic term. Usually this term is meant to convey that a cervical disc has been ruptured and that the disc material protrudes posterolaterally as in the lumbar area, to cause compression of a cervical nerve. For the most part this is an erroneous impression which has developed because of the belief that the cervical nerve roots lie immediately posterior to the intervertebral discs. This relationship does not exist. Extrusion of disc material laterally or posterolaterally would have to occur through the lateral interbody articulation which is very unlikely.

As shown in Figure 27A, the fibers of the cervical nerve roots leave the cord at the level of the corresponding vertebral body. The most proximal fiber of each nerve root leaves the cord at the level of the inferior margin of the disc above it and the lower-most fiber of each nerve root leaves the cord well above the margin of the disc below it. In as much as the nerve root fibers converge with decreasing obliquity to leave the spinal dura and the vertebral canal at their lateral extremes, they are well protected from the intervertebral discs by a "safety zone" which is the posterior portion of the corresponding vertebral body. They leave the "safety zone" as they leave the spinal canal at right angles to pass immediately into the intervertebral canals. Here they are in intimate contact with the lateral interbody joints and the posterior joints, and by virtue of their position between a potential pincher they are extremely vul-

nerable to insult on even the slightest derangement of their bony canals.¹²

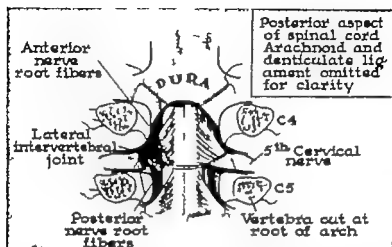

FIGURE 27A. The "safety" zone for the nerve roots. The nerve roots do not pass over the intervertebral discs. The ventral fibers rest upon the lateral interbody joints, as they make their exit from the spinal canal to enter the intervertebral canals. The body of the corresponding vertebra is their protection.

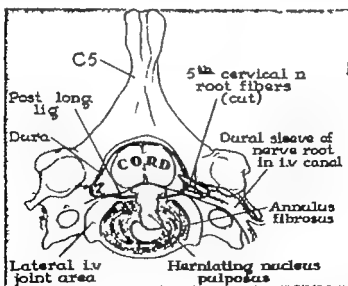

FIGURE 27B Posterior rupture of a cervical disc. The cervical nerve roots are protected by the bodies of the vertebrae, and a posterior herniation will result in cord compression rather than nerve root compression.

It is possible for disc material to be extruded posteriorly, but in this instance the material would cause compression of the spinal cord itself and would give rise to symptoms of cord compression (Figure 27B). A relatively large amount of disc material would have to be extruded posteriorly in order to cause compression of the nerve roots, and, as stated, this would cause compression of the cord as well. In this instance the symptoms could be greatly aggravated by flexion of the neck.

Extrusion of disc material is much less likely to occur posterolaterally or posteriorly in the cervical area than in the other areas of the spine. This is true for the following reasons:

First, the intervertebral discs do not extend to the posterolateral margins of the vertebral bodies because of the posterolateral articulations between the bodies of adjacent vertebrae. These joints are so placed that they take much of the strain off the intervertebral discs, and they are therefore, much more vulnerable to injury and to degenerative changes than are the cervical discs.

Second, the posterolateral projections at the superior surfaces of the vertebral bodies extend further posteriorly than they do anteriorly. They are definitely cupped posteriorly so that they serve as a barrier to posterolateral extrusion of disc material (Figure 13).

Third, the posterior longitudinal ligament in the cervical area is denser, stronger and wider than in the other areas of the spine. It is composed of two distinct layers, a deep layer and a superficial layer in contradistinction to its structure below the cervical area. The deep layer extends from the body of one vertebra across the annulus fibrosus to the body of the next vertebra. It is narrow at the center of the vertebra and somewhat wider as it crosses the annulus fibrosus. The posteromedial fibers of the capsular ligaments of the lateral intervertebral joints seem to take some origin from this deep layer. This gives this portion of the posterior

nerable to insult on even the slightest derangement of their bony canals.¹²

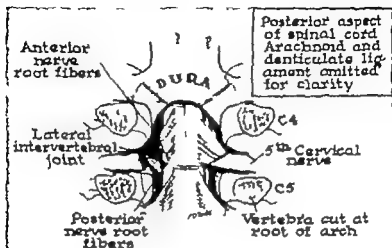

FIGURE 27A. The "safety" zone for the nerve roots. The nerve roots do not pass over the intervertebral discs. The ventral fibers rest upon the lateral interbody joints, as they make their exit from the spinal canal to enter the intervertebral canals. The body of the corresponding vertebra = their protection

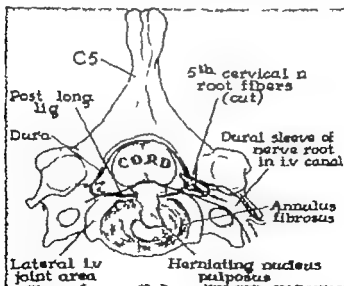

FIGURE 27B Posterior rupture of a cervical disc. The cervical nerve roots are protected by the bodies of the vertebrae, and a posterior herniation will result in cord compression rather than nerve root compression.

longitudinal ligament a somewhat denticulated appearance which resembles the entire ligament of the thoracic and lumbar areas. The superficial layer extends vertically from the skull downward across the vertebral bodies and intervening discs, and laterally to the intervertebral foramina or to the vertebral arches. It is tightly adherent to the structures which are anterior to it (Figure 28).

Fourth the nucleus pulposus in the cervical discs is placed nearer the anterior margin of the discs than the posterior so that the annulus is thicker posteriorly in its antero-posterior diameter than it is anteriorly (Figure 9).

Fifth the vertical diameter of the cervical discs is greater anteriorly than posteriorly and the discs have a much wider exposure anteriorly between the margins of the vertebral bodies than they have posteriorly.

The most likely exit for the nucleus pulposus of a cervical disc, or of disc material is at the point of least resistance which is anteriorly or anterolaterally but not posteriorly nor posterolaterally.

Disc material might be extruded posteriorly however if there were undue relaxation weakness or an actual tear in the posterior longitudinal ligament, and in the annulus fibrosus. This material might be forced upward or downward or even laterally so that some of the fibers of the ventral root might be compressed. In this event there should be compression of the cord, as already stated.

Thickening of the capsular ligaments of the lateral intervertebral joints and spur formation at the margins of these joints may give the appearance of extruded disc material beneath or anterior to the nerve root. It is the author's impression that the surgeon who sees and feels a bulging anterior to the nerve root may be misinterpreting this as a posterolateral disc extrusion in many instances. Even in the dissecting room one's first impression may be that these changes about the lateral intervertebral joints represent lateral disc extrusions until one cuts and retracts the nerve



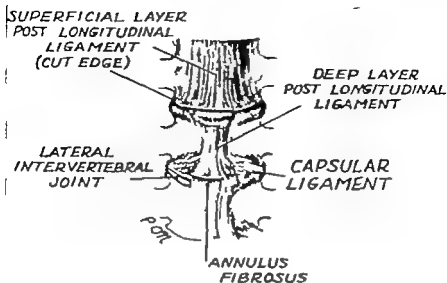

LUMBAR



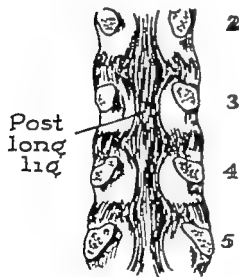

Ligament is
denticulated

FIGURE 28. The posterior longitudinal ligament. (A) Cervical portion composed of deep and superficial layers. (B) Lumbar portion composed of one layer which is denticulated.

narrowing of the disc space between the fifth and sixth vertebrae, but did not show the compression fracture

OTHER FACTORS

Other mechanical compressions of the nerve roots within the intervertebral foramina may occur from swelling of the capsular structures of the lateral intervertebral joints and of the posterior joints. Swelling of the dural sheath of the nerve roots and hemorrhage may cause compression. Swelling of the nerve roots themselves may occur as a result of sudden traumatic compression within the intervertebral canals. Adhesions occur as a result of trauma or inflammatory reactions and the dural sheaths of the nerve roots may become firmly adherent to the adjacent structures of the intervertebral canals.

Congenital anomalies may be responsible for nerve root irritation in some instances. Variations in the size and shape of the articular processes and in the angle of inclination of their articular surfaces may alter the anteroposterior diameters of the foramina. Overton called attention to the variations in the posterior articular processes of the second and third vertebrae as a causative factor in irritation of the third cervical nerves.²² Congenital fusion of two or more vertebrae occurs in a small per cent of cervical spines. Such fixation of vertebrae may be responsible for mechanical changes adjacent to the fused area due to the increased stress and strain placed upon the adjacent joints (Figure 29) as they attempt to take over the function of the fixed vertebrae.

The vertebral artery as it traverses the transverse foramina anterior to the nerves may be drawn backward when the neck is in hyperextension toward the superior margin of the articular process of the vertebra below and thus add further compression of the cervical nerves. This will be more marked if sclerosis of the artery is present. Compres-

roots. The true picture can then be seen. Further dissection of these joints may reveal that similar protrusions or bulgings occur at the anterior portion of the lateral intervertebral joints. When the joints are completely exposed they have the appearance of chondromalacia as seen in other synovial joints, with the typical moth-eaten areas in the contiguous articular surfaces. Still further dissection will reveal that the nucleus pulposus, in some instances, has remained within the confines of the annulus fibrosus in spite of the presence of degenerative changes in the disc and of narrowing of the intervertebral space.

It is the author's opinion that the so-called "hard discs," which were originally described by Stookey²² and which were thought to be chondromas, are in reality degenerative changes about the posterolateral interbody joints with spur formations at the margins of the joints which are covered by thickened or hypertrophied capsules.

The dissection of twenty cervical spines, the radiographs of which showed from one to three narrowed discs, has revealed no instance of extruded disc material posterolaterally or posteriorly. All specimens showed hypertrophic changes with spur formations at the margins of the lateral intervertebral joints at the level of the narrowed discs. In many instances the lateral joints immediately above or below the narrowed discs showed similar hypertrophic changes. Some specimens showed changes on one side only. In some instances hypertrophic changes were found at various levels. In one spine there was evidence of hemorrhage into the lateral interbody joint on one side which extended into the disc. A sagittal section showed marked irregular compression of the left superolateral portion of the sixth vertebral body. Microscopic examination revealed an area of fragmentation of osseous tissue with beginning degenerative changes, probably representing a compression fracture. The radiograph of this specimen showed slight

narrowing of the disc space between the fifth and sixth vertebrae, but did not show the compression fracture

OTHER FACTORS

Other mechanical compressions of the nerve roots within the intervertebral foramina may occur from swelling of the capsular structures of the lateral intervertebral joints and of the posterior joints. Swelling of the dural sheath of the nerve roots and hemorrhage may cause compression. Swelling of the nerve roots themselves may occur as a result of sudden traumatic compression within the intervertebral canals. Adhesions occur as a result of trauma or inflammatory reactions and the dural sheaths of the nerve roots may become firmly adherent to the adjacent structures of the intervertebral canals.

Congenital anomalies may be responsible for nerve root irritation in some instances. Variations in the size and shape of the articular processes and in the angle of inclination of their articular surfaces may alter the anteroposterior diameters of the foramina. Overton called attention to the variations in the posterior articular processes of the second and third vertebrae as a causative factor in irritation of the third cervical nerves.²² Congenital fusion of two or more vertebrae occurs in a small per cent of cervical spines. Such fixation of vertebrae may be responsible for mechanical changes adjacent to the fused area due to the increased stress and strain placed upon the adjacent joints (Figure 29) as they attempt to take over the function of the fixed vertebrae.

The vertebral artery as it traverses the transverse foramina anterior to the nerves may be drawn backward when the neck is in hyperextension toward the superior margin of the articular process of the vertebra below and thus add further compression of the cervical nerves. This will be more marked if sclerosis of the artery is present. Compres-

sion of the artery itself may occur in this position, especially if spur formation is present at the lateral most margins of the lateral intervertebral joints, or if there are adhesions about the artery (Figure 30). Actual constrictions of the vertebral arteries may occur at any level, but the most frequent sites are above the level of the third vertebra where the arteries are very vulnerable to trauma. Lewis and Coburn¹⁹ have shown obstructions in the vertebral arteries, by vertebral angiograms, with changes in the position of the head.

The mechanism of reflex stimulation of the cervical sympathetics must always be considered in nerve root irritation. In as much as irritation of the nerve roots may cause pain anywhere along the segmental distribution of the nerves, and in as much as such irritation causes muscle spasm and vasomotor ischemia the pain reflex may be aggravated. Injury or sprain of the ligamentous and capsular structures gives rise to pain and may give rise, also, to reflex stimulation of the postganglionic fibers of the cervical sympathetics. If the pain is not relieved it may become a self-perpetuating pain stimulus as occurs in Sudeck's atrophy.²⁰ Evans has called this phenomenon "reflex sympathetic dystrophy."²¹ Reflex stimulation of the sympathetics can therefore, give rise to many signs and symptoms which occur secondarily to irritation of the cervical nerve roots. Such symptoms include blurring of vision, dilatation of the pupil, loss of balance, headaches, swelling and stiffness of the fingers, tendinitis and capsulitis.²²

In as much as vasoconstriction may result from reflex stimulation of the cervical sympathetics and cause aggravation of pain, interruption or paralysis of the sympathetics may relieve pain by the relief of vasoconstriction or by paralyzing the afferent pain conducting spinal nerve fibers which traverse the sympathetic trunk.

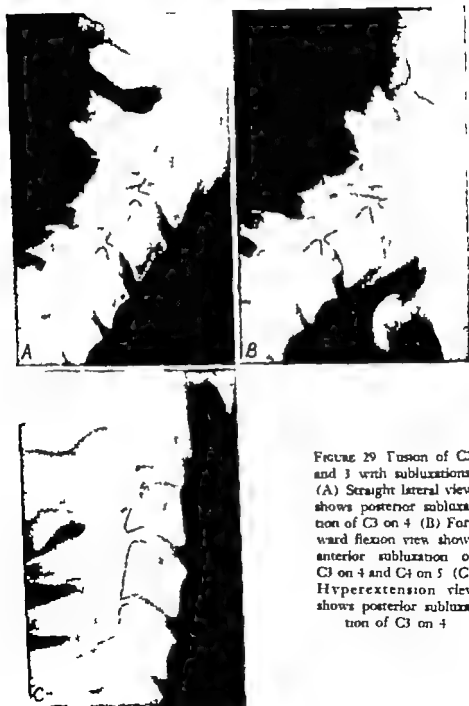

FIGURE 29 Fusion of C2 and 3 with subluxations. (A) Straight lateral view shows posterior subluxation of C3 on 4 (B) Forward flexion view shows anterior subluxation of C3 on 4 and C4 on 5 (C) Hyperextension view shows posterior subluxation of C3 on 4

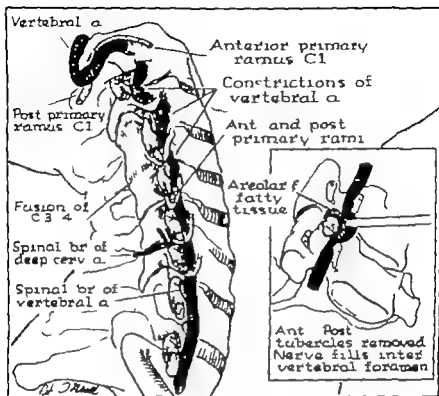

FIGURE 30 The vertebral artery—a sketch which shows the relationship of the adjacent structures, and actual constriction of the artery at three levels.

LOCATION AND DEGREE OF IRRITATION

The symptoms and clinical findings of nerve root irritation may vary somewhat due to the different sites of localized compression as well as the degree of compression of the nerve roots. Sunderland, of the University of Melbourne, has classified nerve injuries on the basis of the degree of changes induced in the normal structure of the nerve. He states that, some fibers in the nerves may escape involvement while others sustain a variable degree of damage. The nature of the peripheral defect, the course of recovery and the end result depend on the particular fibers involved and on the particular type or degree of injury sus-

tained by each Nerves may be injured by mechanical, thermal, and chemical means as well as by ischaemia " He believes that there are individual variations of susceptibility of nerve fibers to injury, and that some nerve fibers within a nerve are much better protected than others.

In considering the mechanics of nerve root irritation one must keep in mind that marked derangements may cause minimal symptoms whereas apparently insignificant derangements may cause severe nerve root irritation or compression This is illustrated in an x-ray film of a cervical dislocation which had been present for ten days before treatment was instituted (Figure 31A) Skull traction did not reduce the dislocation This man had only minimal symptoms. Figure 31B is an x-ray film of a cervical spine which shows only minimal derangement This man had severe pain in the shoulder, arm and chest with definite muscular weakness of the extensor muscles and definite sensory changes

In summary it can be said that it is within or about the intervertebral foramina that we must expect to find irritative or compressive factors which give symptoms and findings of nerve root involvement



FIGURE 31A. Extent of mechanical derangements is no indication of severity of symptoms. (A) Dislocation of C5 on 6 — marked derangement with minimum symptoms.



FIGURE 31B Narrowed disc between C5 and 6—minimum derangement with severe symptoms.

Chapter 4

ETIOLOGY

THE great mobility of the cervical spine and its vulnerable position between the relatively immobile thoracic spine and the head which must be balanced upon it and held in position by the supporting structures make it more susceptible to injury than any other part of the spine. It is the author's opinion based on the study of some twenty five hundred cases, that ninety per cent of patients who have evidence of cervical nerve root irritation have had one or more injuries to the cervical spine, either recent or remote or both. Ninety per cent of these patients have had a sprain type injury of the ligamentous and capsular structures, and the other ten per cent have had bony damage as well as sprain injuries.

Sprain of the cervical spine has been recognized and treated for some five thousand years as revealed by The Edwin Smith Surgical Papyrus.⁴ Sprain of a cervical vertebra was described as an injury which has produced a rending forcing or wrenching apart of an articulation without a dislocation or an actual break. Sprain injuries were treated by wrapping the neck with fresh meat for twenty four hours, and then honey was applied until a recovery was complete.

A sudden forceful movement of the head may cause a sprain injury. Blows on the head or face, a sudden forceful pull on the arms such as occurs when roping steers, a sudden thrusting force on the arms, a blow on the back of the neck and any fall which causes a sudden snapping of the neck may cause a sprain of the ligamentous and capsular

structures of the cervical spine, with immediate or delayed compression or irritation of the cervical nerve roots. The most frequent trauma to the neck is caused by the whip-lash injury.

THE WHIP LASH INJURY

Davis used the term whip-lash injury to designate a sprain of the ligamentous and capsular structures of the cervical spine*. He believed that such an injury occurred as a result of a head-on collision of automobiles. This causes a sudden hyperflexion of the neck followed by a spontaneous extensor recoil. However the author has found that the greatest number of whip-lash injuries occur to innocent and unsuspecting passengers in automobiles, usually stopped at traffic signals, which are rammed in the rear by other cars or trucks. In this instance a sudden hyperextension of the neck occurs followed by a spontaneous hyperflexion recoil (Figure 32). The lashing force may come from the side as well.

The sudden stopping of a moving vehicle may cause a whip-lash of the neck of the passenger who is unaware of the necessity for the sudden deceleration. Power brakes may be responsible for the avoidance of collisions, but they can be hazardous for the unprepared passengers.

High powered engines which enable a rapid acceleration of vehicles may be responsible for the lashing of the necks of the passengers.

The safety belt is of no value in preventing the lashing effect upon the neck. Headrests** may be of some value in preventing the hyperextension phase of the whip-lash but they have no protective value against the forward flexion and lateral phases. Such devices give false security for the cervical spine. Only careful and watchful driving and riding can assure the safety of people who drive and ride in moving vehicles of this era.

The weight of the head which is from six to eight

pounds on an average, increases the lashing effect, especially when the muscular control is caught off guard as usually happens in neck-lashing injuries. The patients describe the injury frequently as a popping or snapping of the neck.

The whip-lash injury causes a sprain of the ligamentous and capsular structures, or a wrenching apart of the joints by stretching, tearing or avulsion of the connecting structures. In some instances actual luxations, fractures and disruption of the confining structures of intervertebral discs may occur.

The hyperextension phase of the whip-lash may tear the anterior longitudinal ligament, and not infrequently a piece of bone may be avulsed from the margins of the vertebral bodies. Posterior subluxations of the vertebral bodies and of the posterior joints occur and the cervical nerve roots may be compressed or contused by the pincher-like mechanism which occurs in backward subluxations (Figure 20C).

In the hyperflexion phase of the whip-lash any or all of the posterior ligamentous and capsular structures may be sprained. Avulsion of the tip of a spinous process may occur when the interspinous ligament or the supraspinous ligament is sprained. In this phase especially the capsular ligaments of the posterolateral interbody joints are subject to sprain because of their relative shortness and lack of elasticity. Fractures of the body of a vertebra may occur when the posterior soft structures are torn or sprained (Figures 54 & 55).

A lateral whip-lash sprains the capsular ligaments, the lateral portion of the longitudinal and interlaminar ligaments and the small intertransverse muscles. Fractures of the posterior facets, of the vertebral arches and of the upward lateral projections of the vertebral bodies may occur on the opposite side as these bones are forced together in lateral bending and rotation (Figure 66).

In all instances the intervertebral disc or discs may be injured.

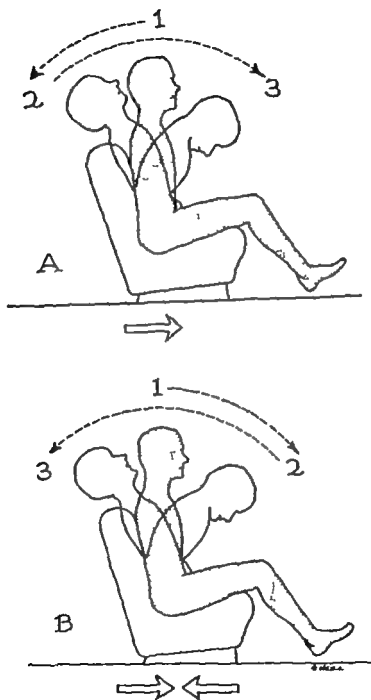

FIGURE 32 The whip-lash. (A) If car is hit in the rear the neck is thrown into hyperextension and then hyperflexion. (B) Head-on collisions cause sudden hyperflexion of the neck followed by a hyperextension recoil

pounds on an average increases the lashing effect, especially when the muscular control is caught off guard as usually happens in neck lashing injuries. The patients describe the injury frequently as a popping or snapping of the neck.

The whip-lash injury causes a sprain of the ligamentous and capsular structures or a wrenching apart of the joints by stretching tearing or avulsion of the connecting structures. In some instances actual luxations, fractures and disruption of the confining structures of intervertebral discs may occur.

The hyperextension phase of the whip-lash may tear the anterior longitudinal ligament and not infrequently a piece of bone may be avulsed from the margins of the vertebral bodies. Posterior subluxations of the vertebral bodies and of the posterior joints occur, and the cervical nerve roots may be compressed or contused by the puncher like mechanism which occurs in backward subluxations (Figure 20C).

In the hyperflexion phase of the whip-lash any or all of the posterior ligamentous and capsular structures may be sprained. Avulsion of the tip of a spinous process may occur when the interspinous ligament or the supraspinous ligament is sprained. In this phase especially the capsular ligaments of the posterolateral interbody joints are subject to sprain because of their relative shortness and lack of elasticity. Fractures of the body of a vertebra may occur when the posterior soft structures are torn or sprained (Figures 54 & 55).

A lateral whip-lash sprains the capsular ligaments, the lateral portion of the longitudinal and interlaminar ligaments and the small intertransverse muscles. Fractures of the posterior facets, of the vertebral arches and of the upward lateral projections of the vertebral bodies may occur on the opposite side as these bones are forced together in lateral bending and rotation (Figure 66).

In all instances the intervertebral disc or discs may be injured.

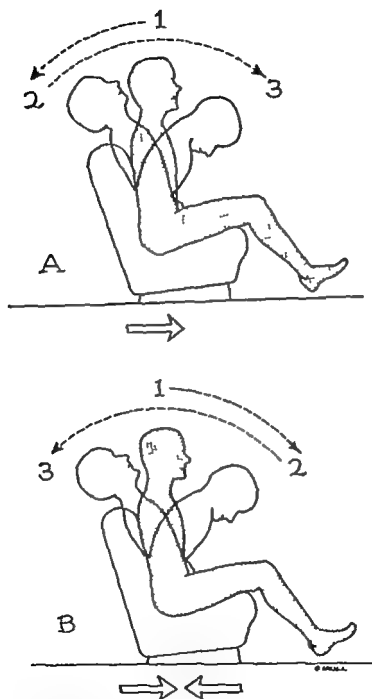

FIGURE 32. The whip-lash. (A) If car is hit in the rear the neck is thrown into hyperextension and then hyper flexion. (B) Head-on collisions cause sudden hyperflexion of the neck followed by a hyperextension recoil

Symptoms of nerve root compression may occur immediately or they may be delayed for hours, days or months. Often times the immediate symptoms may be so mild that they are ignored, but the following day the patient may have difficulty getting out of bed without assistance. Stiffness of the neck and radicular pain may occur due to hemorrhage and swelling of the sprained structures and to irritation of the nerve roots.

It has been suggested by Kaplan that the recurrent meningeal branch of the spinal nerve which has a connection with the postganglionic sympathetic fibers, may be compressed in the intervertebral foramen from sprain injury.¹⁴ This nerve supplies the posterior longitudinal ligament and the capsules of the lateral intervertebral joints. The pain which results from sprain of the ligamentous and capsular structures themselves may be reflexly referred along the segmental distribution of the cervical nerves via the spinal meningeal nerves (Figure 19).

Hemorrhage within the sprained capsular structures which line the posterior and anterior walls of the intervertebral canals may give rise to the formation of adhesions between them and the dural sleeves of the nerve roots. Such fixation of the nerve roots within the canals may be responsible for delayed symptoms of nerve root irritation, especially with extremes of motion or following some apparently trivial accident.

It is true that some sprains of the cervical spine give very few immediate symptoms. However these injuries initiate changes of a degenerative nature within the intervertebral discs, within and about the joints and within the ligamentous and capsular structures. The inevitable result is foraminal narrowing and eventual nerve root irritation. The nerve roots may be able to tolerate the gradual alteration of their canals for some time, and symptoms of nerve root irritation may be delayed until the nerve roots can no longer withstand further decrease in the size of their habitats. A

very mild injury or a sudden movement may be sufficient to set off an irritative response which will be manifested by pain and disability.

A sprain injury superimposed upon a cervical spine which shows radiographic evidence of previous injury as manifested by degenerative disc changes and joint changes will result in a greater disability than would occur to a normal spine. Luck in his book *Bone and Joint Diseases*, states 'Ligaments of an osteo-arthritic joint are more susceptible to a sprain than are ligaments of a normal joint. The arthritic must perform his work with a measure of deliberation. A quick movement may take a heavy toll.' He states that the osteoarthritic joint, or the joint with degenerative changes has diminished tolerance and endurance, which of course makes it more susceptible to injury even on slight provocation.

The presence of fixation of two or more vertebrae, either congenital or acquired may give no appreciable disability until some unusual forceful stress is placed upon it, such as a whip-lash injury.

All sprain injuries of the cervical spine result in some decrease in the functional capacity of this part of the spine. The younger the victim the greater his reparative possibilities but even the youngster's neck will develop a decrease in its tolerance for the functional demands made upon it.

In most instances the symptoms are unilateral which can be explained, in part at least by the fact that the head and neck are normally held slightly tilted or rotated to one side so that the opposite side may receive the greater amount of injury or sprain. However symptoms may be bilateral or they may occur first on one side then on the other.

UNILATERAL SUBLUXATIONS

Unilateral subluxations, which occur when the head is turned suddenly when a lashing of the neck occurs with the head turned to one side or when some unguarded sudden movement occurs, may give rise to cervical nerve root irritation. Many times such a subluxation occurs as a person who is asleep turns over in bed when the supporting structures are completely relaxed. Acrobatic and football injuries often cause subluxations on one side.

Some separation of the facets occurs which causes elevation of the vertebral body on that side and some forward displacement. This causes some narrowing of the intervertebral foramen on the opposite side. However, pain and cervical nerve root irritation may occur on the side of the subluxation.

By the same mechanism, impingement of the synovial membrane of a posterior joint may occur to give a similar clinical picture. The swelling which occurs in the capsular structures of the posterior joint and in the capsular structures of the lateral interbody joint causes foraminal narrowing and compression of the adjacent nerve root in each instance.

FRACTURES AND DISLOCATIONS

Fractures of the articular processes of the posterior or apophyseal joints and of the vertebral joints, with or without displacement, give rise to nerve root irritation. If there is no displacement of the fragments the adjacent nerve root will be subject to irritation from hemorrhage and swelling immediately and later from callus formation at the site of the fracture or fractures. A compression fracture of the upward posterolateral projection of a vertebral body will give rise to irritation of the nerve root which lies upon it for the same reasons.

If a fractured inferior facet or a fractured vertebral arch

is accompanied by displacement of its vertebral body, the nerve root adjacent to the fracture will be subject to irritation or compression due to the narrowing of its intervertebral canal (Figure 25 (A)&(B)) The nerve root immediately below the fracture will be subject to irritation, also, but to a lesser extent usually.

Fracture of a lamina or posterior arch may be responsible for irritation of the posterior fibers of the adjacent nerve root but in this instance compression of the spinal cord is likely.

Compression fractures of the vertebral bodies with splaving of the fragments cause anteroposterior narrowing of the vertebral canal and may cause compression or irritation of the ventral fibers of the nerve roots, as well as cord compression (Figure 25(C))

A fracture of the odontoid process may cause irritation of the ventral fibers of the second nerve roots and cord compression, which will be more marked if there is backward displacement of the atlas and the odontoid fragment.

Dislocations forward of inferior facets upon the adjacent superior facets occur at times without any fracture of the facets. A certain amount of cord damage is inevitable in this instance. However compression of the adjacent nerve roots is caused by the displaced inferior facets as they impinge upon the intervertebral canals.

ABNORMAL LAXNESS OF JOINT STRUCTURES

Undue laxness of the ligamentous and capsular structures which may be part of a general debility or a long illness may be responsible for nerve root irritation especially with extremes of motion of the neck. Certain somatic types who have a generalized laxness of all joint structures may be prone to nerve root irritation in some instances. Lateral radiographs of such cervical spines may show marked subluxations on extreme flexion and hyperextension.

POSTURAL AND OCCUPATIONAL ATTITUDES

Postural and occupational attitudes which cause sudden or prolonged hyperextension of the neck may give rise to nerve root irritation even in the absence of demonstrable subluxations. Drooping of the shoulders results in hyperextension of the neck (Figure 33(A)) If one looks or reaches upward the neck must be hyperextended (Figure 33(B)) Stooping makes the head go backward unless one tries conscientiously to hold the neck in a straight position (Figure 33(B)) Some of the other daily activities and occupational attitudes which cause hyperextension of the neck are sitting at a table with the elbows resting on the table and the chin resting on the hands (Figure 33 (C)) lying down backward from a sitting position or sitting up suddenly from a supine position, shaving driving a car, using bifocal spectacles, hanging up clothes, making beds, working under cars or machinery painting and paper hanging

Many people of short stature develop a habit of elevating their chins and thus hyperextending their necks because this gives them a feeling of increased height, just as many tall people slump to lessen their height A marked *dorsum rotundum* gives rise to a compensatory increase in the forward curve of the cervical spine with resulting foraminal narrowing

Certain other daily activities or postural situations cause prolonged flexion of the neck which may give rise to nerve root irritation Typing bookkeeping writing sewing ironing cooking and washing dishes, reading in bed or in low lounge chairs, sleeping on thick hard pillows, and watching television are some of these activities (Figure 34)

DEGENERATIVE CHANGES

Degenerative changes, which are the inevitable response to ligamentous and capsular injuries, with the formation of

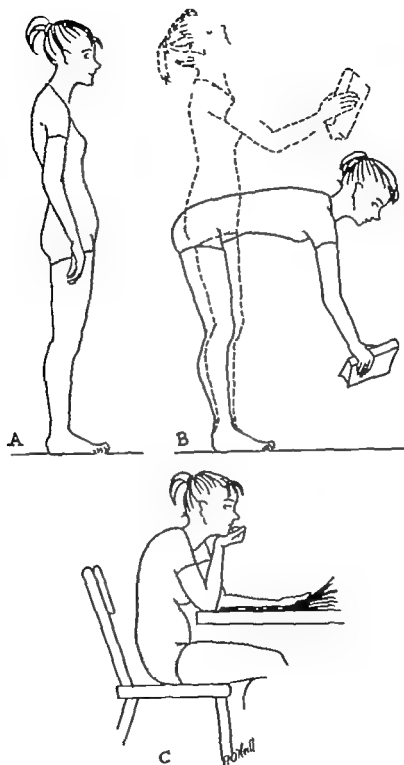

FIGURE 33 Postural attitudes causing hyperextension of the neck (A) Drooping shoulders. (B) Scooping (C) Usual "table posture" - chin on hand

marginal hypertrophic spurs or osteophytes about the lateral intervertebral joints and the posterior joints, cause foraminal narrowing, and are responsible for nerve root irritation of varying degrees



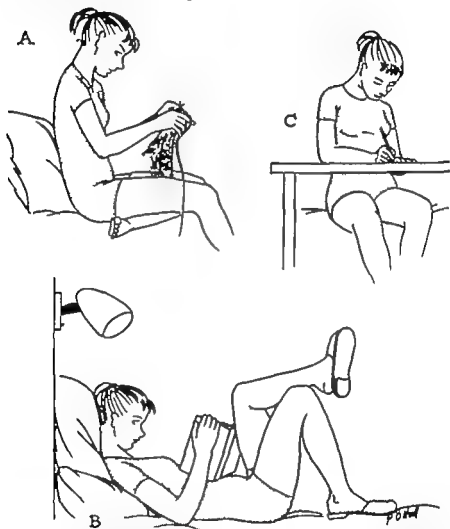

FIGURE 34 Postural attitudes causing flexion of the neck. (A) Knitting or sewing (B) Reading in bed (C) Writing

Degenerative changes within an intervertebral disc occur if any of the confining components of the nucleus pulposus is injured. Gradual narrowing of the disc takes place with a resulting decrease in the height and width of the adjacent

intervertebral canals. The changes which occur in and about the joints as a result of the altered dynamics and mechanics subject the nerve roots to irritation.

Hypertrophic spurring does not occur on the true posterior margins of the vertebral bodies as a rule, but they may occur there following severe injuries to the posterior longitudinal ligament. When present they may give rise to symptoms and clinical findings of cord compression but not of nerve root irritation usually.

The margins of the posterolateral interbody joints are the favored sites of hypertrophic spurs, and in some instances the spurs may be so extensive that they too give signs of cord compression as well as signs of nerve root compression.

Encroachment and narrowing of the intervertebral canals by hypertrophic spurs may force the adjacent nerve root into the bottom of the canal. Such a nerve root may show varying degrees of compression depending upon its ability to survive in its restricted canal, and depending upon the functional demands made upon the cervical spine. Perineural fibrosis is inevitable.

As these hypertrophic changes develop varying degrees of fixation of the contiguous vertebrae occur which places a greater functional demand upon the joints above and below resulting in eventual degenerative changes of these joints and the possibility of irritation of the adjacent nerve roots. An excellent example of progressive hypertrophic changes and foraminal encroachment can be seen in Figure 35.

INFLAMMATORY CONDITIONS

Inflammatory changes in or about the posterior joints and the lateral intervertebral joints may be responsible for irritation of the cervical nerve roots in approximately eight per cent of the cases.

The changes accompanying rheumatoid arthritis may

cause foraminal narrowing but usually there is little if any bony encroachment of the intervertebral canals (Figure 36)

Gouty arthritis may give rise to inflammatory reactions in or around the joints of the cervical spine to cause irritation or compression of the cervical nerve roots within their canals. In the chronic type, foraminal narrowing may be due to actual bony encroachment or to tophaceous formations (Figure 37)

Ankylosing spondylitis does not cause bony foraminal



FIGURE 35 Radiographs which illustrate progressive degenerative changes. This patient received a whip-lash injury in 1937 when a heavy truck hit the rear end of the car in which she was riding. X ray films made immediately following the injury (A) and (B) were thought to be negative



FIGURE 35C

FIGURE 35C. The lateral view was made in 1945 following a second injury. Note the narrowing of the disc at 6 and 7 and the degenerative changes at this level. There is some narrowing of the disc between 5 and 6, also.

FIGURE 35D and E. In 1956, nineteen years later this patient received another whiplash injury. Note the progressive degenerative changes which have occurred since the initial injury (D) and (E).

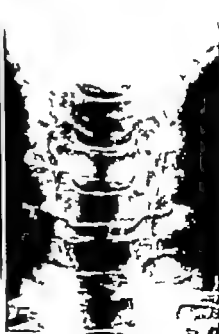

FIGURE 35D AND E.

FIGURE 36. Radiographs of the cervical spine of a patient who has rheumatoid arthritis. Note the absence of bony encroachment of the intervertebral canals.

narrowing. However the stress and strain placed upon the joints which escape ankylosis may cause changes which do give rise to nerve root irritation (Figure 38)

A certain type of ankylosing arthritis which involves fusion of the vertebral bodies anteriorly with marked proliferative changes may not cause bony encroachment of the intervertebral canals, but may give rise to nerve root irritation above or below the fused area (Figure 39)

Upper respiratory infections may give rise to actual inflammation of the cervical joints. Swelling of the joints may accompany allergic reactions and hormonal imbalances. Toxic capsulitis or synovitis of an inflammatory nature may occur as the result of infectious processes elsewhere in the body.

No doubt some of the joint changes of an inflammatory nature are due to actual biochemical alterations which may accompany osteoporosis. The actual irritative factor in some instances may be due to chemical changes or to some low grade infectious process within the nerve roots themselves.



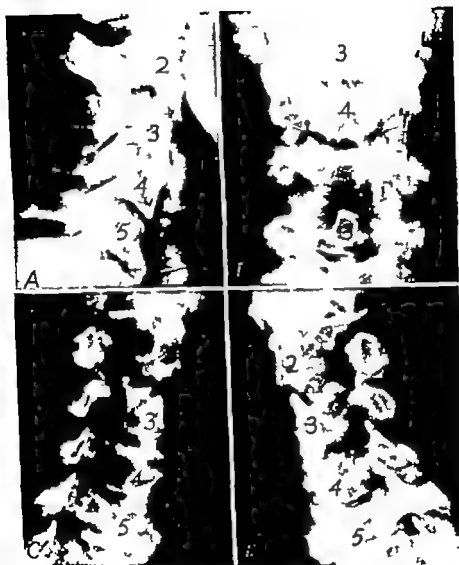

FIGURE 37 Radiographs of the cervical spine of a patient who has gouty arthritis. Arrows in (B) point to tophaceous deposits at the lateral interbody joints between 4 and 5. Note the anteroposterior narrowing of the intervertebral canals in (C) and (D).



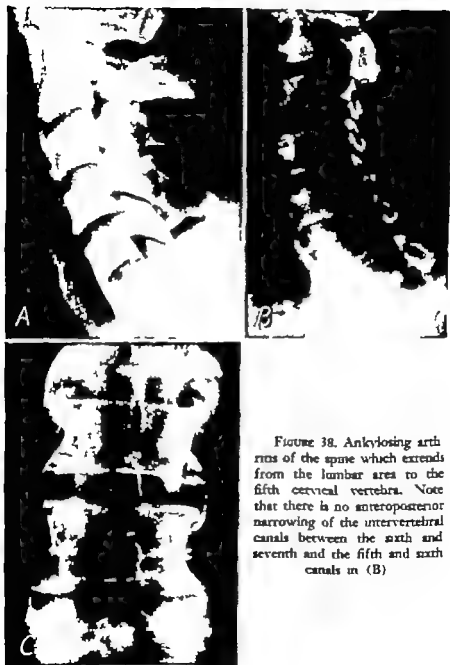

FIGURE 38. Ankylosing arthritis of the spine which extends from the lumbar area to the fifth cervical vertebra. Note that there is no anteroposterior narrowing of the intervertebral canals between the sixth and seventh and the fifth and sixth canals in (B)

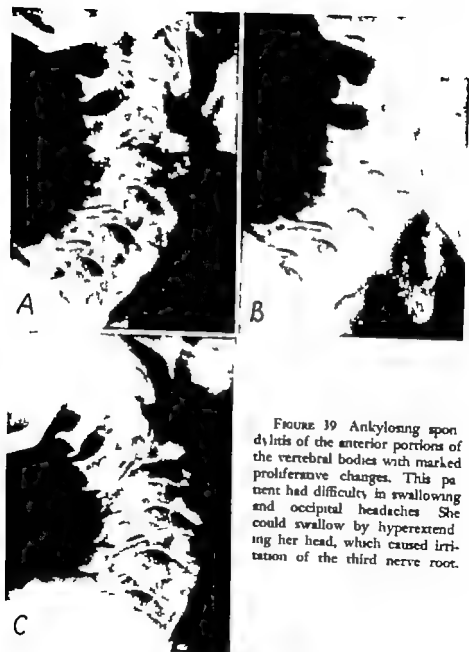

FIGURE 39 Ankylosing spondylitis of the anterior portions of the vertebral bodies with marked proliferative changes. This patient had difficulty in swallowing and occipital headaches. She could swallow by hyperextending her head, which caused irritation of the third nerve root.

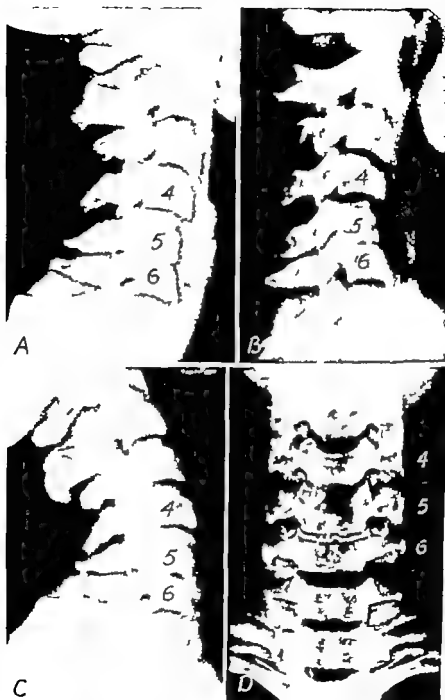

FIGURE 40 Radiographs of the cervical spine of a fourteen year old girl following a recent sprain injury of the neck. The bodies of the fifth and sixth vertebrae are fused posteriorly, probably a congenital fusion. Note the marked ligamentous instability between the fourth and fifth vertebrae

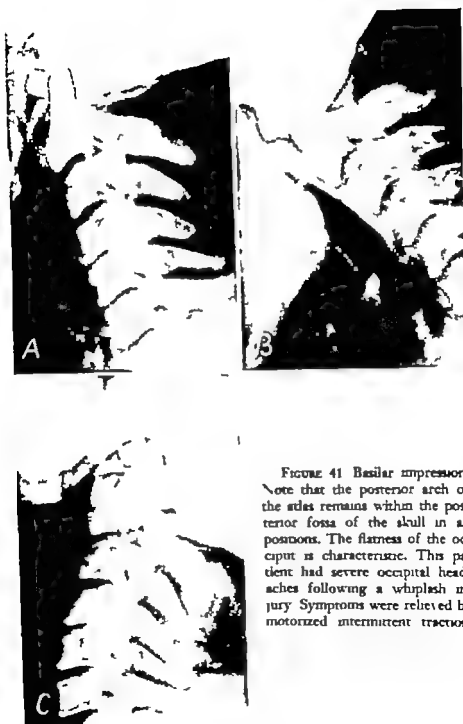

FIGURE 41 Basilar impression. Note that the posterior arch of the atlas remains within the posterior fossa of the skull in all positions. The flatness of the occiput is characteristic. This patient had severe occipital headaches following a whiplash injury. Symptoms were relieved by motorized intermittent traction.

ANOMALIES

Congenital fusion of two or more cervical vertebrae does not in itself cause nerve root irritation at the site of the fused area. The foramina may be smaller at this area, but they are round or oval in shape and their contour is smooth. However, the fixation of two or more vertebrae places an



FIGURE 47 Congenital anomalies of the atlas. Note the bony arches over the vertebral arteries and the first cervical nerve roots. This anomaly is due to calcification of the distal portion of the posterior atlanto-occipital ligament.

added strain upon the adjacent joints as they attempt to maintain the functional capacity of the neck, and the changes which occur in these joints may cause nerve root irritation or compression (Figures 29 and 40)

Basilar impression, which is an invagination of the upper cervical vertebra into the skull due to elevation of the floor of the posterior fossa of the cranium (Figure 41) may be responsible for nerve root irritation. However

symptoms may not appear until the third or fourth decade of life or until some apparently trivial injury to the neck occurs. This condition, according to Hadley¹⁰ may be an acquired one secondary to increased sclerosis of the base of the skull in Padgett's disease. In some instances the upward migration of the cervical spine into the skull places traction upon the cervical nerves to cause symptoms of irritation of the nerve roots.

A frequent anomaly of the atlas is the presence of a bony arch over the vertebral artery and the first cervical nerve root. This arch represents ossification of the inferolateral margin of the posterior atlanto-occipital membrane (Figure 42). Following injuries to the upper part of the cervical spine, adhesions may form between the artery, the first nerve root and the bony arch or canal through which they pass.

Cervical ribs do not, of course, cause nerve root irritation, although they have received credit frequently for symptoms of irritation of the nerve roots. They may in rare instances be responsible for compression of the adjacent peripheral nerves, however.

OTHER FACTORS

Many patients who have received whip-lash injuries have symptoms of a mild concussion of the brain, also.⁷ Without proper treatment psychogenic reactions may develop which aggravate the symptoms.

Emotional stress and strain, physical and mental fatigue cause nervous tension and anxiety. The changes may be chemical or ischemic in nature, but certainly they are responsible factors in some instance of cervical nerve root irritation.

Unnecessary or thoughtless roughness in handling a patient who is under a general anesthetic may result in injury of the ligamentous and capsular structures. The com-

plete relaxation of the supporting structures makes the joints vulnerable to sprain and the nerve roots to irritation.

In order to complete the etiological picture one must mention the word *idiopathic*, which is the term used by the defeatist to signify "I don't know the cause." In many instances there may be no immediate demonstrable etiology. However, if one searches diligently for the cause of any painful or abnormal condition the answer usually can be found.

Chapter 5

DIAGNOSIS

THE diagnosis of cervical nerve root irritation is based on the history and symptoms and the clinical and x ray findings.

HISTORY AND SYMPTOMS

The important points in the history can be ascertained by following the outline of the history sheet used by the author (Figure 43) It is important to know the patient's

OCCUPATION _____	AGE _____
DATE of INJURY _____	Type Auto _____ Fall _____ Other _____
SYMPTOMS Duration _____	Onset: Sudden _____ Gradual _____
PAIN Constant _____	Intermittent _____ Character _____
Head _____	Right _____ Left _____ Both S de _____
Neck _____	Sp Arm _____
Sh Joint _____	Hand _____
Arm _____	Che to _____
	Oth or _____
STIFFNESS _____	
Neck _____	Elbow _____
Sh Joint _____	W rest _____
	Fingers _____
BLURRING OF VISION _____	LOSS OF BALANCE _____
NUMBNESS & TINGLING _____	BLACK-OUTS _____
WEAKNESS OF ARM _____	Head _____
OTHER SYMPTOMS _____	
Shortness of Breath _____	Palpitations _____
Difficulty in Swallowing _____	Nausea _____
AGGRAVATION _____	
RELIEF _____	
PREVIOUS TREATMENT & DIAGNOSIS _____	

FIGURE 43 History form used by the author

occupation to determine whether or not his work requires long periods of hyperextension or flexion of the neck. The age of the patient is significant. Cervical nerve root irritation can occur at any age but the greatest percentage occurs in the third and fourth decades

The history of an injury may be difficult to obtain at first interrogation. Injuries to the neck do not always give immediate symptoms and the patient may not realize that the neck has been injured. How the injury occurred is important. If the patient was involved in an automobile accident — was the car hit from the rear, in the front, or at the side. The symptoms may have come on following a fall. Turning or jerking the head suddenly or turning over in bed may have been the immediate cause. The symptoms may have been present for a few minutes to several years. The onset of the symptoms may have been sudden or gradual.

Usually the presenting symptom is pain and it is important to know whether it is constant or intermittent. The pain may vary in character from a burning sensation to a sharp knife-like pain. It may be of a dull aching or boring character. It may be mild or an annoying type of pain, or it may be excruciating.

Approximately sixty-five per cent of all the cases complain of headache on one or both sides. Usually the pain in the head starts at the back of the neck and radiates to the ears or forward to the top of the head or to the eyes. Frequently the patient states that the eyeball feels as if it is being pulled backward into the head. This is due to reflex stimulation of the sympathetic nerve supply to the orbital muscle.

Pain in the neck on one or both sides is present in at least ninety per cent of all cases and pain on the right side occurs slightly more frequently than it does on the left side. The patient may have pain in or about the shoulder joint or between the shoulders. Pain in the arm occurs usually in the midportion near the insertion of the deltoid muscle. Pain in the forearm may be present in the extensor muscles or at their origin from the lateral epicondyle. Occasionally the flexor group may be painful. Pain in the hand or wrist occurs occasionally. Pain in the chest occurs

in approximately twenty-five per cent of the cases. Pains in other locations supplied by the cervical nerve roots may be present and should be determined in taking the history.

Stiffness of the neck occurs usually and the patient may complain of inability to turn the head to one side or he may complain of inability to flex or hyperextend the neck. Often he states he has a 'crick in the neck'. Stiffness in the shoulder joint is a frequent complaint and may be of recent origin or of several days, weeks or months duration. The patient may complain of inability to comb the hair, get the hand in the hip pocket or fasten a brassière. Limitation of elbow motion may occur. Occasionally the patient may complain of stiffness of the wrist and swelling of the fingers.

Blurring of vision is often noted by patients who have had recent injuries. The patient may have had his glasses changed without relief. Loss of balance occurs in about fifteen per cent of the cases. Usually the loss of balance is noticed when the patient first lies down or when he first gets up in the morning. It may be aggravated by stooping, getting up from a sitting position or by turning over in bed. The loss of equilibrium may be so severe that the patient cannot walk unassisted. There is a tendency to fall to the side of involvement. In this connection it has occurred to the author that Ménière's syndrome may be a part of the cervical syndrome in as much as the symptoms of equilibratory disturbances are very much the same and in both instances are due to reflex stimulation of the sympathetic nerve supply to the inner ear and to the eye.

Twitching of the upper eyelid and excessive lacrimation may occur. Recently a number of patients who have had whip-lash injuries have complained of transitory deafness.

Numbness and tingling of the fingers occurs frequently and is usually more pronounced at night so that the patient may awaken with one or all fingers of the hand tingling.

Numbness of one side of the tongue and of the face may occur

The patient may complain of a sensation of "blackening out". Usually this symptom accompanies recent injuries high in the neck, although some patients with marked hypertrophic changes of the cervical spine complain of this sensation when the neck is suddenly hyperextended. Weakness of the arm is a frequent complaint and the patient states that the arm feels like a dead weight or he may say that his arm is useless. Weakness of the grip is found in about fifteen per cent of the cases and often there is a tendency to drop things. Twitchings of the muscles of the shoulder girdle and arms are not unusual complaints.

Other symptoms that are encountered occasionally are shortness of breath, palpitations, difficulty in swallowing and nausea and vomiting. One or all of the above symptoms may be present.

It is important to know what aggravates the pain. The patient may have noticed that certain positions of the neck and head make the pain worse. Weather changes may aggravate the symptoms. The patient may or may not tell you that stooping, lifting, bending, reading, watching television, etc. make the pains worse. If stooping causes anterior chest pain one must think, also, of a diaphragmatic hernia. Often the pain is worse at night and the patient is unable to sleep. Fatigue and emotional upsets aggravate the symptoms usually.

It is important to know what gives relief. Not infrequently the patient will tell you that changing positions gives some relief. Sometimes the pain is relieved by the application of pressure to the painful area. Heat is beneficial usually. Many patients state that they "live on Bufferin and aspirin."

Previous treatment should be noted. A certain percentage of the patients will have had no treatment while others will have had many forms of therapy tried, and will have

been treated for many conditions other than irritation of the cervical nerve roots

Classification of Patients

Once the history has been taken it will be noted that the patients can be classified into one of five groups, depending upon the severity and duration of the symptoms

In the first group will fall those patients who have had a recent neck-lash injury with no history of any previous injury or symptoms

The second group of patients comprises those who have a so-called 'crick' in the neck. The pain is excruciating and is usually localized to one side of the neck. The patient holds the head tilted away from and the chin turned toward the painful side. The neck is usually in slight flexion. A diagnosis can be made as the patient walks into the office because of the characteristic position of the head. Apparently there is a unilateral subluxation, or possibly an impingement of the synovial membrane of the joint. The patient usually awakens with a 'crick'. He may have turned over in bed or turned his head suddenly.

The third group includes those patients who have had an injury several days, weeks or months previously. The symptoms were mild at first or were thought to be of little significance. However as motion of the neck is continued latent symptoms develop.

The fourth group consists of patients who give a history of intermittent pain and stiffness over a period of years. These patients usually have gone from one doctor to another and have been labeled 'neurotics'. They have been treated for arthritis, neuritis, fibrositis, fasciitis, bursitis, migraine or pseudo-angina. Treatment has been directed to some localized area when it should have been directed to the source of the trouble—the cervical spine.

The fifth group consists of those patients who have acute exacerbations of chronic symptoms. Usually the present symptoms appear following sudden hyperextension of the

neck, which may occur in the course of their usual activities, or from some unusual but apparently trivial movement of the neck. Stooping, lifting, holding the head in one position for long periods of time, reaching backward or above the head, throwing something, trying to prevent a fall or any unguarded movement of the neck may have caused the acute attack of pain and disability.

EXAMINATION

On examination it may be difficult to determine which nerve root or roots are actually irritated in as much as the segmental distribution of the cervical nerves is not confined strictly to the corresponding embryologic segment.

In many instances at least one fiber of a nerve root fails to continue in that particular nerve root but descends to join the adjacent distal nerve root. For instance, one of the fourth nerve root fibers which leaves the cord at that level may actually leave the spinal canal with the fibers of the fifth nerve root (Figure 17). If this fourth nerve root fiber is irritated within the foramen of the fifth nerve root, findings indicating involvement of the fourth nerve root may be present.

There is an overlap of the peripheral sensory distribution, also so that no one area of skin is supplied by any one nerve root. Reflex stimulation of the sympathetic supply adds further confusion in the exact location of the site of involvement.

Electromyographic studies may be of some value in localization of the site of irritation. However these studies are not diagnostic of the specific lesion which is responsible for the nerve root irritation.

In many instances more than one nerve root is irritated. If surgery is contemplated it is important to localize the site or sites of irritation but for conservative treatment the exact designation of a specifically irritated nerve root is not essential.

It is the author's belief that the fifth nerve root is irritated most frequently and that the sixth, fourth, third, second, and seventh roots are irritated in that order of frequency. Figure 44 illustrates the so-called segmental distribution

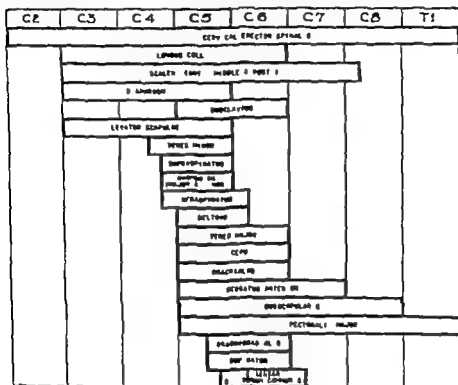

FIGURE 44 The segmental distribution of the fifth nerve root

of the fifth nerve root and shows that all the areas supplied by this nerve root receive innervation from at least one other nerve root.

It must be remembered that irritation or compression of a nerve root may cause pain and/or sensory changes anywhere along its distribution. Localized areas of tenderness and muscle spasm will be found at the site of the painful areas. Not infrequently some areas of segmental tenderness are found of which the patient may not be cognizant. These myalgic areas are found by deep palpation, in as much as hyperalgesia or superficial tenderness is not present.

The examination form used by the author affords a simple outline of the pertinent points in the examination (Figure 45). The patient's general posture is of importance and should be noted. The position in which the patient

EXAMINATION Posture _____			
LIMITATION OF MOTION _____			
NECK	Lat. Bend. _____	Flexion _____	
	Rotation _____	Extension _____	
SHOULDER JOINT _____			
	Abduction _____	Int. Rotation _____	Ext. Rotation _____
ELBOW _____			
WRIST _____			
OT. EARS _____			
PHYSICAL AREAS _____			
Head _____	Shoulder _____	L. Arm _____	Int. Delt _____
Neck _____	Scapula _____	Tail of Trap _____	Ext. Pectoral _____
Suprascapular _____	U. Arm _____	Trp. Skin _____	Chest _____
	Other _____		
COMPRESSION SIGN _____			
WEAKNESS OF MUSCLES _____			
REFLEXES _____			
	Biceps _____	T. traps _____	Br. Rad _____
SENSORY CHANGES _____			
	Ac. N. Nerve _____	Ext. S. & V. Arm _____	
	Lat. S. & V. Arm _____	Fingers _____	
	Other _____		
BLOOD PRESSURE _____			
PUPILS _____			
HEART _____			
OTHER _____			

FIGURE 45 Examination form used by the author

carries the head and neck is of great importance. In acute unilateral subluxations the position of the head and neck is characteristic and, as stated, usually a diagnosis can be made as the patient enters the office. The neck is usually held in slight flexion with the head tilted away from and the chin turned toward the side of involvement. Lateral bending to the involved side and rotation to the opposite side are impossible. Flexion and hyperextension may be limited.

Some cases may show only a minimum amount of limitation of motion of the neck whereas others may show marked limitation in any or all directions. Figure 46 illustrates the range of motion which occurs normally. Any limitation in this excursion of movement should be considered abnormal.

Motion in the shoulder joints should be tested. It may vary from normal to a completely frozen shoulder. Thirty-

five per cent will have some limitation of glenohumeral motion. This may be due to voluntary immobilization because of pain or to reflex sympathetic dystrophy which gives rise to inflammatory and degenerative changes and to

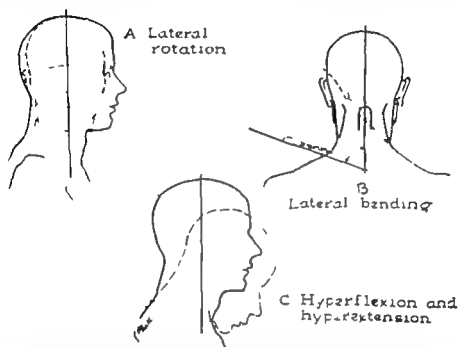

FIGURE 46 The normal range of neck motion. The head can be rotated laterally so that the chin is parallel with the shoulder (A). It can be bent laterally seventy to eighty degrees (B). It can be flexed forward so that the chin touches the sternal notch and it can be bent backward so that the base of the skull touches the spinous process of C7 or T1 (C).

adhesive capsulitis and tendinitis as stated above. Calcareous deposits in the cuff tendons occur in eight per cent of the cases, and give rise to varying degrees of limitation of shoulder motion.

Motion in the elbow is not usually limited unless there is an epicondylitis or pain at the insertion of the biceps. Occasionally there may be limitation of finger motion which is usually due to swelling resulting from reflex irritation of the cervical sympathetics, or to fibrotic changes

in the palmar fascia because of reflex dystrophy. Oppenheimer has described the "atrophic swollen hand" and believes these changes are due to irritation of the third or fourth nerve roots themselves and does not mention the possibility of sympathetic involvement.²²

Patients who complain of headache usually have painful areas at the base of the skull, over the mastoid area or over the temporal region. Most of the patients will have painful areas in the posterior muscles of the neck on one or both sides and deep palpation may reproduce the radicular pain. However in some instances there may be no actual tenderness of the neck muscles.

Tenderness may be found over any of the spinous processes, and over any of the posterior joints. These joints may seem to be swollen or enlarged to the palpating fingers of the examiner.

Almost all the patients have tenderness in the suprascapular muscles. These muscles include the trapezius, supraspinatus and levator scapulae.

Many of the patients who are seen immediately after a whip-lash injury have tenderness and muscle spasm of one or both sternomastoid muscles. Tenderness of the scalene muscles is usually present and can be found by the Judavich maneuver. Tenderness in the upper rhomboid area, especially at the superomedial angle of the scapula, is the most constant finding. Tenderness in the lower rhomboid area and at the tail of the trapezius muscle is found in some cases.

Tenderness at the tip of the shoulder is a frequent finding especially in patients who complain of limitation of motion of the shoulder joint. Patients who have calcareous deposits within a tendon of the shoulder cuff have exquisite tenderness at the site of the deposit.

If the patient complains of pain in the arm it is most frequently found at the insertion of the deltoid muscle. Tenderness in the extensor muscles of the forearm may be

found in about five per cent of the cases. If an epicondylitis is present tenderness is found over the lateral or medial epicondyle.

Tenderness to deep palpation may be found in the anterior or lateral areas of the chest. Usually this tenderness is unilateral. It is not unusual to find tenderness over the spinous process of C7 and/or D1. Other areas of tenderness may be present and should be noted. The usual sites of tenderness are shown in Figure 47.

Pressure applied to the top of the head when the head is tilted to the side of involvement may reproduce the radicular pain. However, this maneuver may cause pain on the opposite side. Pressure applied to the top of the head when the neck is in hyperextension almost always reproduces the

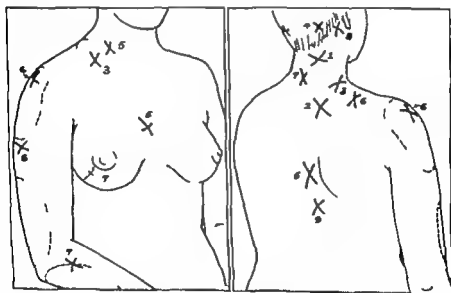

FIGURE 47 Sites of deep tenderness (X marks) and sensory changes (shaded areas). Numerals indicate order of frequency of myalgic areas.

pain. The author calls this a positive hyperextension compression test and believes its significance is of diagnostic importance. In some cases similar pressure applied with the neck in flexion reproduces or aggravates the pain.

The shoulder depression test, as devised by the author,

gives information concerning the presence or absence of adhesions between the nerve roots and the capsular structures within the intervertebral canals (Figure 48). Downward pressure upon the shoulder with the head tilted to the opposite side places a pull or tug upon the nerve roots. This aggravates the radicular pain if the nerve roots are adherent to the canals.



FIGURE 48. The shoulder depression test. If this maneuver causes a reproduction or aggravation of radicular pain, it indicates adhesions about the dural sleeves of the nerve roots and the adjacent capsular structures.

The muscles of the arms and hands should be tested for weakness. Usually if there is muscular weakness it occurs in the extensor muscles of the arm and forearm. Weakness of grip is due to weakness of or pain in, the extensor muscles of the forearm, or to a lateral epicondylitis. Some cases may show actual atrophy of the arm and forearm muscles.

The reflexes in the upper extremities may be normal. However the biceps reflex is frequently weak or entirely absent. Not infrequently the biceps reflex on the side opposite the involvement is absent. The triceps reflex may be absent in a very small percentage of cases. The brachioradialis reflex is altered occasionally.

Sensory changes may occur over the cutaneous distribution of the axillary nerve over the lateral surface of the arm, and over the extensor surface of the forearm (Figure 47). Occasionally there is definite hypesthesia of one or more fingers. The thumb, index and long fingers show sensory changes more frequently than do the ring and little fingers.

The blood pressure should be checked. It has been interesting to note that patients who complain of shoulder and arm pain show a definite difference in the blood pressure reading of each arm. Usually the blood pressure is from ten to twenty points higher on the side of involvement than in the other arm.

In about five per cent of the cases dilatation of the pupil occurs on the side of involvement. This is due to the reflex stimulation of the cervical sympathetics, and is the opposite of Horner's syndrome in which there is constriction of the pupil due to paralysis or interruption of the sympathetics.²¹ Dilatation of a pupil is found frequently immediately following a whiplash injury.

The heart and lungs, of course, should be checked unless the patient has had a very recent physical examination.

gives information concerning the presence or absence of adhesions between the nerve roots and the capsular structures within the intervertebral canals (Figure 48). Downward pressure upon the shoulder with the head tilted to the opposite side places a pull or tug upon the nerve roots. This aggravates the radicular pain if the nerve roots are adherent to the canals.



FIGURE 48. The shoulder depression test. If this maneuver causes a reproduction or aggravation of radicular pain, it indicates adhesions about the dural sleeves of the nerve roots and the adjacent capsular structures.

The muscles of the arms and hands should be tested for weakness. Usually if there is muscular weakness it occurs in the extensor muscles of the arm and forearm. Weakness of grip is due to weakness of, or pain in the extensor muscles of the forearm or to a lateral epicondylitis. Some cases may show actual atrophy of the arm and forearm muscles.

The reflexes in the upper extremities may be normal. However the biceps reflex is frequently weak or entirely absent. Not infrequently the biceps reflex on the side opposite the involvement is absent. The triceps reflex may be absent in a very small percentage of cases. The brachioradialis reflex is altered occasionally.

Sensory changes may occur over the cutaneous distribution of the axillary nerve, over the lateral surface of the arm, and over the extensor surface of the forearm (Figure 47). Occasionally there is definite hypesthesia of one or more fingers. The thumb, index and long fingers show sensory changes more frequently than do the ring and little fingers.

The blood pressure should be checked. It has been interesting to note that patients who complain of shoulder and arm pain show a definite difference in the blood pressure reading of each arm. Usually the blood pressure is from ten to twenty points higher on the side of involvement than in the other arm.

In about five per cent of the cases dilatation of the pupil occurs on the side of involvement. This is due to the reflex stimulation of the cervical sympathetics, and is the opposite of Horner's syndrome in which there is constriction of the pupil due to paralysis or interruption of the sympathetics." Dilatation of a pupil is found frequently immediately following a whiplash injury.

The heart and lungs, of course, should be checked unless the patient has had a very recent physical examination.

which showed no pathology in these organs. Any other findings which appear to be abnormal should be noted.

In summarizing the clinical findings one can say that they vary with the nerve root or roots involved, but that the radicular pain and tenderness and the sensory changes follow fairly definite patterns corresponding to the distribution of the nerve roots. Involvement of more than one nerve root is the rule rather than the exception.

X RAY FINDINGS

Adequate radiographic studies should be made in all cases of neck injuries, and in all cases in which there is a possibility of a mechanical derangement or other pathology causing irritation or compression of the cervical nerve roots. Correct interpretation of such studies is possible only when the interpreter has the opportunity to correlate the symptoms and the clinical finding with the x ray findings. Much too frequently the radiographs are read as being "essentially negative," or as having no significant changes. It should be stressed and restressed that minimal changes may give rise to severe symptoms, whereas marked changes may give rise to minimal symptoms and clinical findings. Multiple views may be necessary to show what may appear to be an insignificant finding. On the other hand one simple lateral view may demonstrate some gross pathological condition.

Lateral Views

The three upright lateral views as suggested by Davis should be made routinely (Figure 49)

The straight lateral view in seventy-eight per cent of all cases of cervical nerve root irritation will show a loss of the normal forward curve of the cervical spine. This is due to spasm or contraction of the prevertebral and lateral vertebral muscles—longus capitis and colli, recti and the scalene. A reversal of the curve, which is usually localized to three or four segments, will be found in approxi-



FIGURE 49A The Davis series of x-ray films. Straight lateral view. Note loss of forward curve and narrowing of disc between C5 and 6.



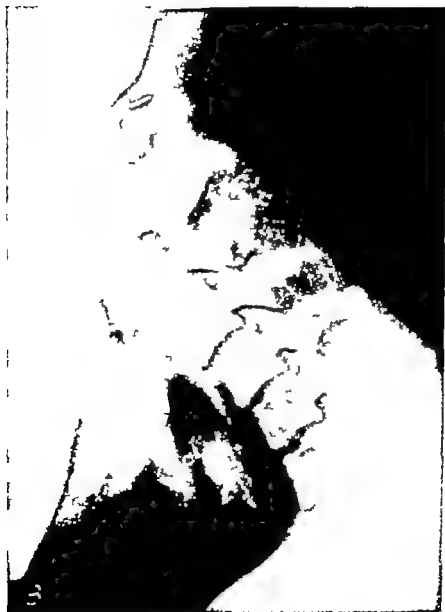

FIGURE 49B Flexion view



FIGURE 49C. Hyperextension view. Note posterior subluxation of C3 on C4 and C5 on C6.

mately twenty per cent of these cases. The apex of the reversed curve indicates the site of maximum irritation, usually. The reversed curve may be high in the cervical spine. This is true especially in children (Figure 50)



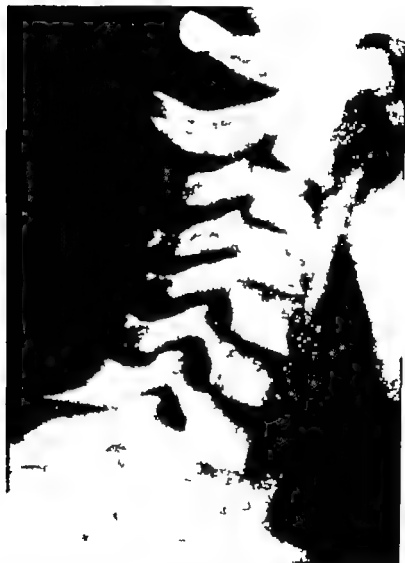

FIGURE 50 A lateral radiograph of the neck of a child, age three, who had had a sprain injury of the cervical spine. Note the reversal of the curve at level of the second and third vertebrae. This is a frequent finding in sprain injuries of the neck in children.

In some instances the reversed curve may present a sharp angulation at one specific level (Figure 51A and 51B). Such angulation may be caused by a tearing of the inter-spinous ligaments or by rupture and extrusion anteriorly of the intervertebral disc.¹⁰ Forward subluxation of the posterior articulations with widening of the joint spaces and separation of the contiguous spinous processes may be responsible for the sharp angulation posteriorly.

It has been stated that a loss of the normal lordotic curve, or a straightening of the cervical spine, may be the result of some emotional factor²⁴ and that therefore it has little significance from the standpoint of diagnosis. However, once the emotional disturbance has been corrected, the lateral radiograph should show a restoration of the normal forward curve of the cervical spine.

Steindler has referred to the loss of the normal lordotic curve as the 'analgic position'.²⁵ It is in this position that the patient experiences some relief of his pain. If this position persists, eventually hyperextension, which normally increases the lordotic curve, may be impossible.

The forward flexion view demonstrates the location and amount of forward flexion. Not infrequently the neck may appear on examination to have a normal range of motion, but the x-ray film may reveal that motion occurs between the atlanto-occipital and atlanto-axial articulations and between the cervicothoracic joints with little or no motion occurring in the other cervical joints. In other instances there may be no demonstrable motion between the first and second vertebrae or none between any two other vertebrae (Figure 52).

Anterior subluxation or actual forward slipping of one vertebra upon its adjacent distal vertebra may be seen in the forward flexion view. One or more forward subluxations may be present. The gliding motion which occurs between the vertebrae, which has been demonstrated by cineradiography²⁶ when flexion of the neck takes place in a

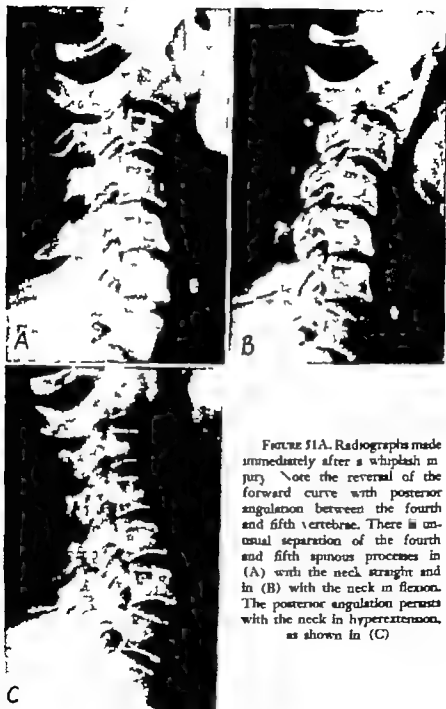

FIGURE 51A. Radiographs made immediately after a whiplash injury. Note the reversal of the forward curve with posterior angulation between the fourth and fifth vertebrae. There is unusual separation of the fourth and fifth spinous processes in (A) with the neck straight and in (B) with the neck in flexion. The posterior angulation persists with the neck in hyperextension, as shown in (C).

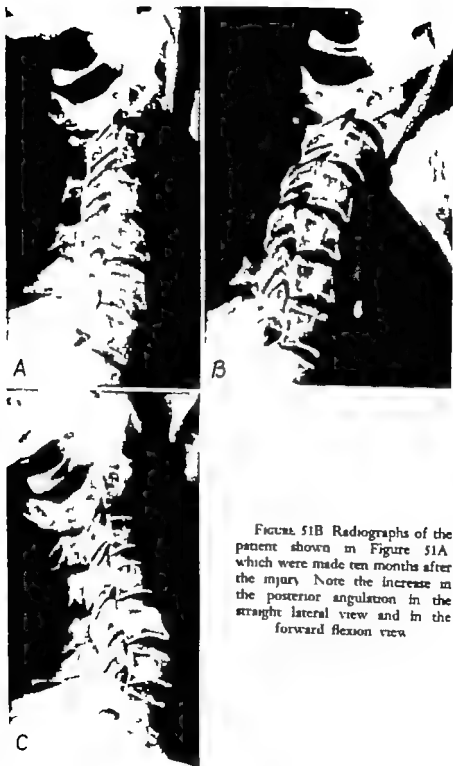

FIGURE 51B Radiographs of the patient shown in Figure 51A which were made ten months after the injury. Note the increase in the posterior angulation in the straight lateral view and in the forward flexion view.

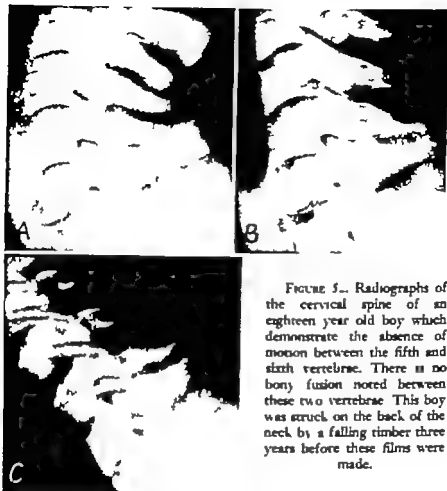

FIGURE 5.—Radiographs of the cervical spine of an eighteen year old boy which demonstrate the absence of motion between the fifth and sixth vertebrae. There is no bony fusion noted between these two vertebrae. This boy was struck on the back of the neck by a falling timber three years before these films were made.

subject which is considered to be normal does not represent a true subluxation due to ligamentous instability. A radiographically demonstrable forward subluxation of one vertebra upon another should be indicative of ligamentous or skeletal instability even in the absence of a known injury.

The hyperextension view demonstrates the range and location of backward motion and the presence or absence of posterior subluxations. Posterior subluxations do not occur in the absence of ligamentous instability (Figures 53A and 53B).

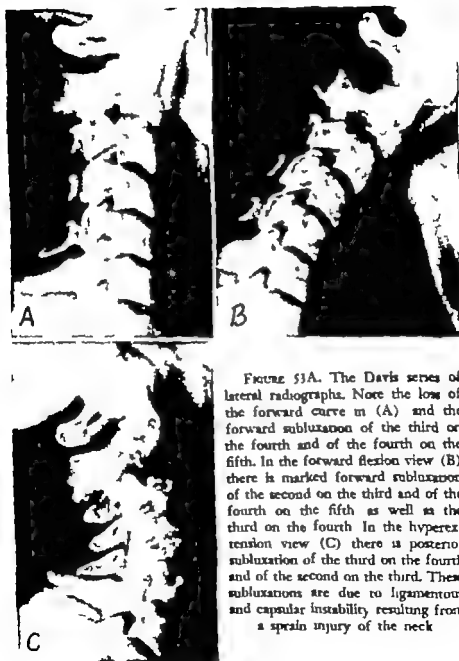

FIGURE 53A. The Davis series of lateral radiographs. Note the loss of the forward curve in (A) and the forward subluxation of the third on the fourth and of the fourth on the fifth. In the forward flexion view (B) there is marked forward subluxation of the second on the third and of the fourth on the fifth as well as the third on the fourth. In the hyperextension view (C) there is posterior subluxation of the third on the fourth and of the second on the third. These subluxations are due to ligamentous and capsular instability resulting from a sprain injury of the neck.



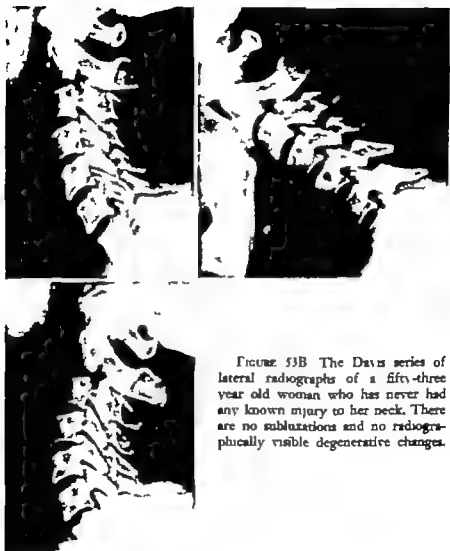

FIGURE 53B The Davis series of lateral radiographs of a fifty-three year old woman who has never had any known injury to her neck. There are no subluxations and no radiographically visible degenerative changes.



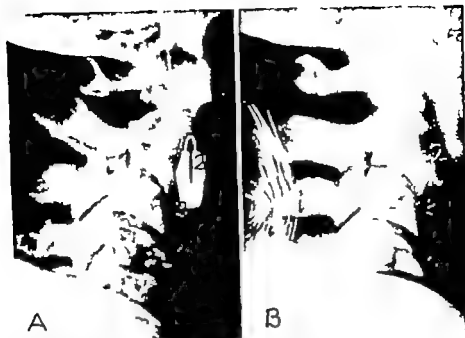

FIGURE 54 Fracture of the body of the fourth vertebra and forward luxation of the second on the third, caused by tearing of the posterior ligamentous and capsular structures at this level, can be seen in (A). Reduction accomplished by skeletal traction is shown in (B).



FIGURE 55 A compression fracture of the anterosuperior portion of the seventh cervical vertebra was not noted in the initial post-injury film (A) but it was definitely evident in the film made two months later as shown in (B).



FIGURE 55C. Compression fracture of the body of C7 which was not discovered until two months post injury. The shoulders prevented adequate visualization of the seventh vertebral body.



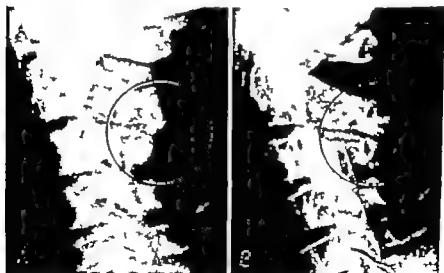

FIGURE 56. A fracture of the lamina of the second vertebra with forward luxation of this vertebra, and a fracture of the spinous process of the third vertebra can be seen in (A). There is an avulsion of the spinous process of the fourth vertebra, also. In (B) the fractures are healed.

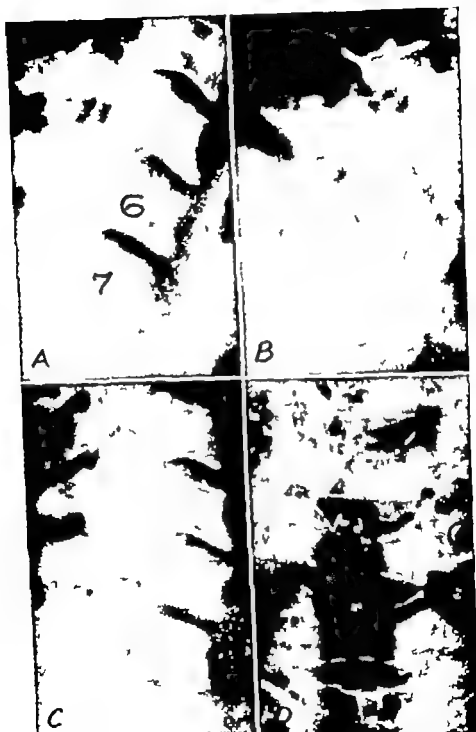

FIGURE 57 Persistent anterior subluxation in all lateral views, and widening of the lateral intervertebral joint space on the right side in the anteroposterior view

FIGURE 58 Left (A) and right (B) oblique flexion views in show cause for persistent subluxations of C6 on C7 in Figure 57
Note fracture of vertebral arch of C6 in (A)

All lateral views may show the presence of compression fractures of the vertebral bodies at any level (Figures 54) Compression fractures may not be evident on the initial radiograph, but may be definitely visible on subsequent films (Figure 55)

FIGURE 59 Fracture of the inferior facet of C6 on the left side. Note changes in intervertebral canals between C5 and 6 and between C6 and 7 and the forward subluxation of C6 and C7 on the left side only.

Fractures of the spinous processes and of the laminae can be noted on the lateral views (Figure 56)

All lateral views may show a persistent forward subluxation, in which event one should look for a fracture through the vertebral arch or through the inferior facet of the forwardly displaced vertebra (Figures 57, 58 & 59). These fractures are best demonstrated by flexion-oblique views and by lateral-oblique views which throw the articular facets into the correct position for proper visualization.

Approximately forty-six per cent of the cases examined will show narrowing of one or more intervertebral discs. Hypertrophic changes of varying degrees may be noted in the films which show narrowed discs. These changes of



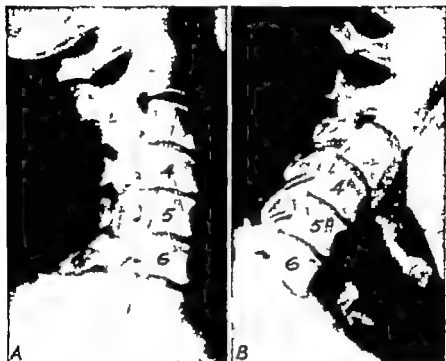

FIGURE 60 Fixation of vertebrae adjacent to narrowed discs. (A) Hyperextension view (B) Flexion view (Straight lateral view same as A.)

the vertebrae adjacent to the narrowed discs lead to fixation of these vertebrae and such fixation can be noted in the three lateral views (Figure 60). Hypertrophic conditions occur most frequently between the fifth and sixth and between the fourth and fifth vertebrae or in the areas which are most subject to stress and strain and to trauma. However they may occur at any level (Figure 23). Subluxations may occur above or below the fixed areas as a result of recent sprain or from undue relaxation of the ligamentous and capsular structures of the adjacent vertebrae. One or more subluxations will be present in ninety-five per

cent of all cases. It has been noted that the most frequent subluxation occurs between C4 and C5. Some radiologists consider this subluxation to be normal and do not report it in their findings. However, it is my belief that it should be considered abnormal in as much as the fifth nerve root is the one most frequently irritated or compressed. It must be remembered however, as stated above, that the extent of the mechanical derangement is no indication of the amount of irritation of the nerve root. In some cases there may be clinical evidence of severe nerve root compression without demonstrable mechanical alterations.

Oblique Views

Oblique views give information concerning the intervertebral foramina. Spur formations at the margins of the lateral intervertebral joints may be seen projecting into the intervertebral foramina causing anteroposterior narrowing (Figure 61). However it must be kept in mind that the

FIGURE 61 Oblique views which illustrate narrowed intervertebral canals due to spur formations at the margins of the lateral interbody joints. These changes occur over a period of years, but such joints and the adjacent nerve roots are much more susceptible to injury than are normal structures.

exact amount or extent of the spur formations cannot be determined in the x ray films. In anatomical specimens the author has found that the greatest amount of hypertrophic



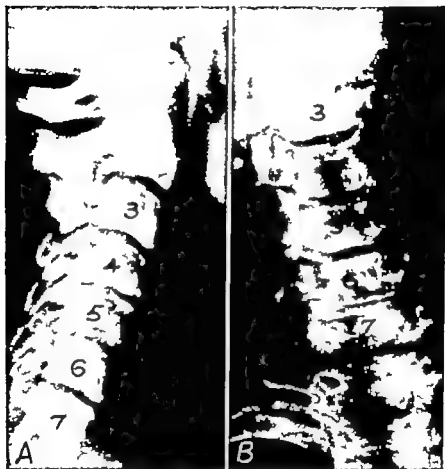

FIGURE 62 Hypertrophic changes — lateral and semi-oblique views. Note appearance of spur formation at posterior portion of C4 5 and 6 in (A) Note marked spur formation about the margins of the lateral intervertebral joints at C4 5 and 6 in (B) Spur formations do not occur at the posterior margins of the vertebral bodies, although the lateral film gives that appearance.

spur formation occurs at the margins of the lateral intervertebral joints. In the lateral x-ray films these may appear to be projections on the posterior surface of the margins of

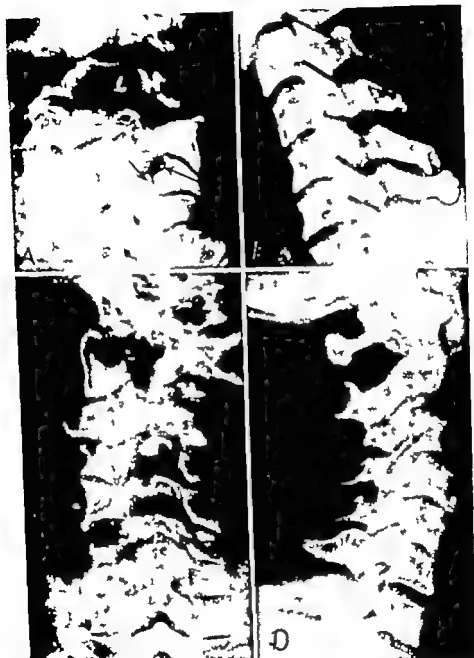

FIGURE 63 Lateral-oblique views, which show the posterior articulations. The patient shown in (A) has had a partial facetectomy at C5 and 6. The short arrow points to a fragment of bone which was not removed. This patient's symptoms were not relieved by the operation. The radiographs (C) and (D) are those of a patient who had received a neck injury in childhood. There is bony fusion between the posterior portions of the bodies of C5 and 6, and an avulsion of the spinous process of C5 as shown in (D). The lateral oblique (C) shows that there is no bony fusion of the facets.

the vertebral bodies. These changes may be demonstrated best in semi-oblique views as shown in Figure 62(B).

Oblique views made with the neck in flexion reveal fractures of the articular processes and of the vertebral arches. These views should be made in all cases which show persistent forward subluxations in the three lateral films. A unilateral fracture of a vertebral arch or of a posterior facet, permits forward subluxation of the vertebral body on that side and no subluxation can be seen on the other side (Figures 58 and 59).

Lateral oblique views show the posterior articulations from a different angle (Figure 63) and may be of diagnostic aid in injuries of the facets. Spur formations about the margins of the facets can be demonstrated in this projection.

Anteroposterior Views

Anteroposterior films made with the tube tilted upwards twenty-five to thirty-five degrees so that the central rays pass through the intervertebral spaces will demonstrate the upward projections at the sides of the superior surfaces of the bodies of the vertebrae. Narrowing or widening of the lateral intervertebral joint spaces as well as spur formations about the joints can be seen (Figure 64).

The anteroposterior view is of tremendous value as a diagnostic aid and it should be made routinely. This view when made correctly gives more information concerning the lateral interbody joints than any other view. The extent of hypertrophic changes about these joints and their encroachment upon the intervertebral canals can be seen (Figure 65).

A compression fracture of an upward lateral projection of a vertebral body may be found in this view (Figure 66). A side lashing neck injury can cause such a compression.

Widening of a lateral interbody joint space on one side may be caused by hemorrhage into the joint, it may indicate



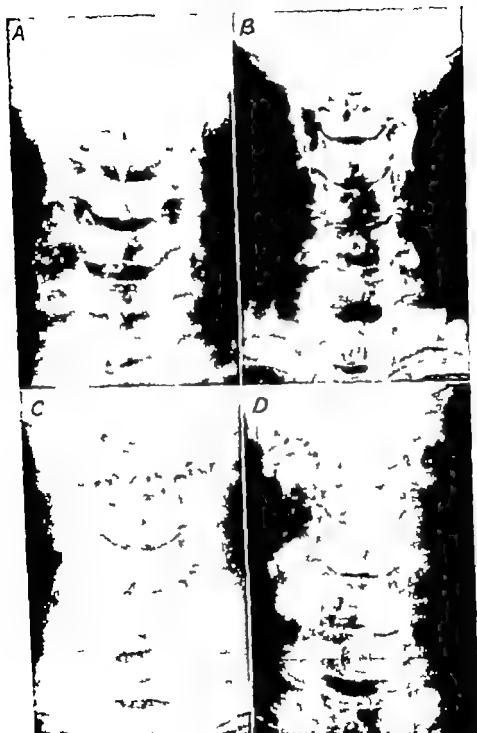

FIGURE 64 Anteroposterior views of cervical spines. Relatively normal appearing disc spaces and lateral intervertebral joints can be seen in (A). Note marked degenerative and hypertrophic changes in (B) (C) and (D).

a unilateral subluxation of the adjacent posterior joint or it may indicate a fracture of a vertebral arch or of a facet at that level (Figure 57(D)). When there is separation or



FIGURE 65 An anteroposterior view of a cervical spine which has been enlarged to show more distinctly the marked hypertrophic changes about the lateral interbody joints. Note that the joint between the sixth and seventh vertebrae on the left side has escaped these marked changes.

widening of an interbody joint space on one side there is a corresponding narrowing on the opposite side usually.

Narrowing of both lateral interbody joints is present



FIGURE 66. Compression fractures of the upward lateral projections of the body of the fourth vertebra, resulting from a side lashing injury

when there is degeneration and narrowing of the adjacent disc space

A decrease in the vertical diameter of a vertebral body which has suffered a compression fracture can often be demonstrated in the anteroposterior view



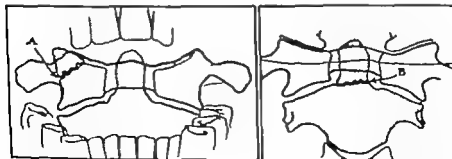

FIGURE 67 Sketch of x-ray films of C1 and 2 showing fracture of a superior articular facet of C1 in (A) and fracture of the odontoid process of C2 in (B)

Radiographs of the atlas and axis should be made of all patients who have had a recent neck injury and in all cases with symptoms of occipital headaches and of 'black outs'. Fractures of the odontoid process and of the lateral articular processes can be demonstrated in these films usually (Figure 67). Changes in the relationship of the lateral masses of the atlas and the odontoid process may be noted which in the absence of a congenital anomaly, is indicative of injury to the retaining ligaments of the atlas (Figure 68).



FIGURE 68 A radiograph of the first two cervical vertebrae which demonstrates a marked subluxation of the atlas on the axis to the right side.

Myelographs

Myelographic studies may be indicated if the clinical findings are suggestive of a space-occupying lesion or if conservative treatment gives no relief. Proper interpreta

tion of these studies is of the utmost importance in as much as a defect in the column of radio-opaque material does not signify a space-occupying lesion necessarily. Of interest in this connection is the work done by Kaplan and Kennedy on the effect of head posture on the manometries of the cerebral spinal fluid in cervical lesions. They found that flexion and hyperextension of the neck altered the manometric readings in twelve of thirty-one patients who had had a clinical diagnosis of cord compressing lesions.¹⁸ Exploratory laminectomy was done on eight cases. Seven of these had shown a complete block with the neck in hyperextension and one had shown a partial block. No tumors were found. Compressing exostoses were found in four at C5 and 6. Permeated discs were reported in two and adhesive arachnoiditis accounted for the changes in the other two cases. The spinal fluid protein levels varied from normal to slight elevation. Myelographs were done in four of the twelve cases, and each showed a complete stoppage of the pantopaque with the necks in hyperextension. As the necks were slowly flexed the pantopaque dribbled along the lateral sides of the defects. Myelography confirmed their findings on the effect of head posture on block age of the cervical sub-arachnoid space.

Figures 69 (A) and (B) show the myelographs of a patient which were reported as demonstrating a ruptured disc at the C5 and C6 level bilaterally. However the defects are directly over the lateral intervertebral joints, and may be caused by swelling capsular thickening or marginal hypertrophic spurs of the joints rather than by protruding disc material. The patient's chief symptoms were headache and pain in the neck. Conservative treatment consisting of intermittent traction collar immobilization and procaine injections gave adequate relief. Another patient who had similar myelographic films (Figures 69 (C) and (D)), was operated on for a ruptured disc. The symptoms were bilateral. The removal of disc material and pieces of bone

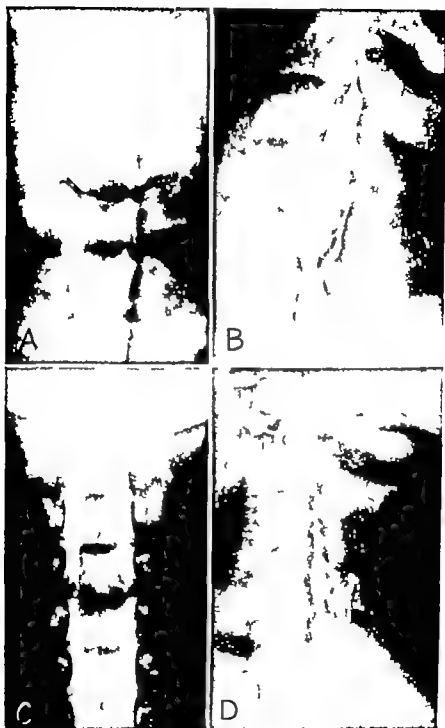

FIGURE 69 Myelographs of two patients reported as demonstrating a ruptured disc⁷ at C5 and 6 level bilaterally

from one side was reported. In all probability marginal spurs on the lateral intervertebral joint and thickened capsular material were removed.

Mylorgraphy is indicated only when adequate conservative treatment fails or if there is some indication of actual cord involvement or a space occupying lesion. One should hesitate to inject a radio-opaque material into the cervical spinal canal unless it is absolutely necessary. Too frequently we find that this material has been allowed to flow into the recesses of the brain where it has remained. Supposedly it causes no ill effects, but we cannot say positively that it does not.

Shoulder Films

If a patient complains of pain in the shoulder joint and limitation of glenohumeral motion, anteroposterior and lateral films of the upper end of the humerus should be made. As stated above, eight per cent of the patients who have mechanical derangements of the cervical spine with cervical nerve root irritation show calcareous deposits in the musculotendinous cuff (Figure 70 (A) and (B)). A single view may not demonstrate the calcareous deposit. Therefore, two views should be made routinely in all cases complaining of shoulder pain and limitation of glenohumeral motion whether of short or long duration.

A large deposit of calcareous material may be found in the musculotendinous cuff of a patient who has had pain and limitation of motion for only a few hours.

Films of a "frozen shoulder" that is one with advanced adhesive capsulitis or tendinitis, may show actual narrowing of the glenohumeral joint space. There may be x-ray evidence of degenerative changes within the head of the humerus.



FIGURE 70A Film of a shoulder showing a calcareous deposit.



FIGURE 70B Film of the cervical spine of patient in 70A, showing a narrowed disc at C5 and 6.

Chapter 6

DIFFERENTIAL DIAGNOSIS

PAIN caused by irritation of cervical nerve roots or trunks must be differentiated from the following conditions: 1 Pain reflexly referred from somatic and visceral structures. 2 Pain resulting from irritation of a nerve or branch of a nerve. 3 Pain caused by some lesion within or about the spinal cord. 4 Pain resulting from lesions of the brain. 5 Pain of psychogenic or psychosomatic origin.

Such differentiation is not too difficult if one keeps in mind certain neurological considerations: 1 Pain from irritation of a nerve root or a nerve trunk is referred to points along the segmental distribution of that nerve root or trunk distal to the source of the irritation. Such areas of referred pain are accompanied by deep tenderness and muscle spasm.^{14, 15} 2 If a nerve itself or a branch of a nerve is irritated pain may be referred to the periphery either proximal or distal to the site at which it occurs but the painful areas are not tender to deep palpation.¹ 3 Pain which originates in a somatic or visceral structure may be reflexly referred along the segmental distribution of the nerve or contiguous nerves which supply that structure, but these areas of referred pain are not tender on deep palpation. There may be superficial tenderness or hyperalgesia which may represent reflex sympathetic irritation with a resulting peripheral expression due to vasomotor changes. It may be due to irritation of the afferent pain conducting fibers which accompany the sympathetic fibers. 4 Sensory, motor and trophic changes do not involve the region of reflexly referred pain. The reflexes should be

normal. However, reflexly referred pain and cervical nerve root irritation may occur at the same time, in which instance differentiation is often difficult. 5 Pain which results from lesions of the cervical spinal cord and of the brain follows no definite nerve root pattern and is ill-defined and indistinctly demarcated. The lower extremities may be involved as well as the upper extremities. Coughing, sneezing and straining increase or aggravate the pain, usually. Spasticity or hypertonia and hyperactive reflexes are the rule, whereas lesions effecting the nerve roots cause hypotonia and decreased reflexes.

If there is doubt in the differential diagnosis the simple procaine injection test will, if done properly, dispel that doubt usually. Injection of a local anesthetic into a myalgic area resulting from cervical nerve root irritation will reproduce momentarily the radicular pain and then give dramatic relief of pain for days, weeks or months. A local anesthetic injected into a painful area where there is no associated deep tenderness will give fleeting relief of pain in that area and there will be no reproduction of radicular pain at the time of the injection. Behan called attention to this fact forty years ago.¹

The following conditions which may give rise to symptoms that might be confused with cervical nerve root irritation must be considered: 1 Malignancies, tumors, infections, inflammation and trauma involving somatic or visceral structures which have the same segmental innervation. 2 Tumors, diseases and injuries of the cervical vertebrae which may produce space-occupying lesions within the spinal canal. 3 Tumors, diseases and trauma of the spinal cord itself. 4 Tumors and diseases of the brain. 5 Basilar impression, which is a congenital malformation of the craniovertebral boundary with encroachment of bone on the adjacent neural structures. 6 Lesions of specific nerves or their branches.

A few case histories may help to clarify some of the differential diagnostic points

Case Number One White male, age 67 had had excruciating pain in the right shoulder and arm of several months duration. He had a marked kyphosis and scoliosis of the upper dorsal vertebrae with marked compensatory hyperextension of the neck and narrowing of the right intervertebral foramen between C4 and 5—an excellent candidate for cervical nerve root irritation. Treatment was directed toward the cervical spine without proper differential diagnosis. Procaine injections gave only temporary relief. Traction gave no appreciable relief. It was then necessary to look for a lesion of a viscera with the same segmental nerve supply. X ray films of the chest revealed a bronchogenic carcinoma.

Case Number Two White male, age 65 complained of pain in the left arm which had been present since a fall on the elbow three months previously. He consulted his family physician who made a diagnosis of "muscular soreness." The pain became worse and he consulted a surgeon who sent him to the author.

His presenting symptoms were Pain in the left elbow and shoulder. Pain behind the shoulder and in the left chest anteriorly. Examination revealed evidence of an old abrasion over the tip of the elbow. There was a full range of elbow and shoulder motion. All neck motion was markedly limited. There was marked deep tenderness in the posterior neck muscles on the left side and in the upper rhomboid area. Tenderness over the left sixth rib anteriorly was present. The compression sign was positive on the left side. The reflexes were normal and there were no sensory changes.

X ray films of the shoulder and elbow were negative. A single lateral view of the cervical spine revealed narrowing of the intervertebral disc between C6 and 7 and calcification of the anterior longitudinal ligament at this level.

There was some irregularity of the posterior articulations of C6 and 7. An anteroposterior view showed definite

spur formation at the margins of the lateral intervertebral joints between C5 and 6 and C6 and 7

A diagnosis of cervical nerve root irritation, resulting from the thrusting force of the body weight on the elbow at the time of the fall, was made.

Monocaine was injected into the tender rhomboid area. This gave him complete relief of pain in his shoulder and arm. However the pain in his chest persisted and was always aggravated by hyperextension of the neck.

Two weeks later it was noted that this patient had some difficulty in breathing. An x ray film of his chest revealed an inoperable bronchogenic carcinoma of the left lung with pleural effusion and pathologic fractures of the fifth and sixth ribs in the anterior axillary line.

This man had pain due to cervical nerve root irritation as well as localized pain at the site of the pathologic fractures.

Case Number Three White male, age 31 had had pain in his neck, shoulders, arms and hands with numbness and tingling of the third and fourth fingers of both hands for four weeks. He had had two injuries to his neck ten and fifteen years previously. He had had one attack of neck, shoulder and arm pain several months previously which had responded to bed rest and traction. His present ing symptoms had come on suddenly as he was going down some steps. They had grown increasingly more severe and were worse at night so that three or four hypos were necessary for him to get any rest. Coughing, sneezing and straining at stool caused aggravation of his pain. He had been hospitalized for cervical traction and had then been fitted with a cervical brace without relief.

Examination revealed that there was marked limitation of all neck motion and that any attempt to move the neck caused severe pain. The posterior neck muscles were somewhat spastic but there were no localized areas of muscle spasm. The biceps reflexes were slightly hyperactive. All other reflexes were normal and there were no definite sensory changes. There was no muscular weakness or atrophy.

X ray films revealed that there was very little motion in his cervical spine. There was an anterior subluxation of C3 on C4 and a posterior subluxation of C4 on C5.

The severe symptoms and the minimal clinical findings were not indicative of cervical nerve root irritation per se. Procaine injections gave temporary relief.

Mylolographic studies revealed an almost complete block at the C4 and 5 level. The spinal fluid examination revealed a protein content of one hundred twenty-eight milligrams.

Neurological consultation was obtained but due to the absence of positive clinical findings surgery was not recommended at that time.

With further bed rest and traction he improved a great deal and was allowed to return to his home. Two weeks later his pain became so severe that he was hospitalized in his home town and further neurological consultation was obtained there. A laminectomy of C3 to C6 was done and it was found that there was a fusiform enlargement of the cervical cord at C4 and 5. The neurosurgeon stated that he believed this enlargement represented an intra medullary neoplasm but in as much as there were so few neurological findings he did not believe he was justified in opening the dura.

X radiation therapy was given following the decompression operation and he was allowed to return to work after about two months. He was unable to continue his work, however and he was then given another series of x radiation therapy. This man continued to have pain and numbness in his arms and hands. He developed some muscular weakness which was worse following his second series of x ray treatments. However within eight months he was able to return to work and presently five years later is having very little difficulty.

Case Number Four A white male, age 65 complained of pain in his neck and pain in the mid-dorsal area which radiated around his chest wall and abdomen. Complete chest, liver gall bladder heart and spine studies had been

done six months previously. Apparently nothing abnormal was found, and no treatment was given.

Examination revealed limitation of neck motion in flexion and in lateral bending and rotation. The patient's general posture was poor at that time in as much as he was beginning to slump with resulting marked hyperextension of his neck. There was pain and superficial and ill defined tenderness over the spinous processes of the seventh, eighth, and ninth dorsal vertebrae. This finding is significant in as much as it is characteristic of duodenal ulcer pain. Sir William Bennet made this observation in 1904.² There was no definite evidence of cervical nerve root irritation at that time.

The straight lateral x-ray film revealed a marked increase in the forward curve of the cervical spine with some posterior subluxation of C4 on C5. The forward flexion view revealed definite anterior subluxation of C4 on C5, C5 on C6 and C6 on C7. The hyperextension view revealed posterior subluxation of C3 on C4 and of C4 on C5.

This patient's pain was not localized but was diffuse over the mid-dorsal area, posterior chest wall and upper abdomen.

A monocaïne injection at the level of the seventh, eighth and ninth dorsal vertebrae gave him temporary relief only as was anticipated. In as much as this patient had had a previous duodenal ulcer had been on a strict diet and had taken Banthine he was advised to return to his diet and to the Banthine. At the end of two weeks the pain in his mid-dorsal area, chest and abdomen had disappeared but he was still complaining of some pain in his neck. He was fitted with a shoulder brace to improve his posture. Wearing the brace gave him some relief of his pain. He was advised to get away from the pressure of his business for a vacation. He returned six weeks later at which time he was completely free of pain.

He was not seen again for another six weeks. At that time he returned complaining of pain in his left arm at the insertion of the deltoid and of pain in both wrists. The

pain was always worse at night. He was given intermittent cervical traction. He continued to improve over a period of three weeks. He then had severe neck, shoulder and arm pain on the left side which required a narcotic for relief.

On examination it was noted that pressure on the left side of the neck at C5 and 6 caused a reproduction of his pain in his shoulder, arm and hand. A monocaine injection into the posterior muscles of the neck on the left side gave complete relief of pain. However there was something about the clinical picture which was suggestive of other pathology. He was sent to a cardiologist who found that this man had had a mild cardiac infarction which was believed to have occurred six or eight months previously. Mild congestive heart failure was present and the patient was hospitalized for three weeks. Two weeks later he was rehospitalized and operated on for a perforated duodenal ulcer. Five days later he died, apparently of cardiac failure.

This case well illustrates the importance of differential diagnosis. The patient did have evidence of irritation of the fifth and sixth cervical nerve roots but this condition was much less significant than his other lesions.

Case Number Five White male, age 34 was referred by an internist because of persistent and uncontrolled headaches of three years duration. His headache came on very suddenly as he stooped over to pick up something. Several weeks after the onset he consulted his family physician who gave him some medication for the pain. The pain was always aggravated by certain positions or movements of the head and could be relieved by tilting his head forward. The pain was located in the back of his neck and at the base of his skull with radiation behind his ears. Over a period of three years he saw an ophthalmologist, otolaryngologist, an orthopaedist and a neurosurgeon. None of these found any cause for his headaches and he was sent then to a psychiatrist who sent him to a state institution for electro-shock therapy. He received seven shock treatments and was then sent home with his headache and with new symptoms of "black-outs" and loss of balance. Later

his family doctor sent him to another neurologist with the suggestion that the patient might have a brain tumor. The neurologist told him that "he was crazy" and that he should be sent to an institution. He returned to the hospital for further shock treatment which gave him no relief. Later he consulted an internist who gave him histamine injections. These gave him some relief of his headaches. The internist referred him to the author because he thought there might be something wrong with his spine.

The presenting complaints were: 1 Headaches at the back of head and neck which were worse whenever he attempted to lie down. It was necessary for him to sleep propped up with two or three pillows. 2 Loss of balance and inability to walk without assistance. 3 Difficulty in swallowing which was more pronounced in the late afternoon. 4 Stiffness of his neck. 5 Numbness and tingling of the fingers of the right hand especially the little and ring fingers.

This young man was a most pathetic individual. As he sat in the examining room it was noted that his posture was very poor. He sat in a markedly "slumped" position with his neck in marked hyperextension. His face was almost expressionless. He seemed afraid to move.

Examination revealed marked limitation of all neck motion except in hyperextension. However hyperextension caused pain in his neck and at the back of his head. There was definite tenderness on both sides of the neck posteriorly. All his reflexes were hyperactive except the abdominals which were absent. There was definite hypesthesia along the cutaneous distribution of both axillary nerves and of the fourth and fifth fingers on the right hand. When he stood up he could not walk for a few seconds because he had a sensation of "blacking out" and of loss of balance. As he walked with assistance it was noted that he walked with a wide base or with his feet some distance apart and with each step it looked as if he might fall.

X-ray films of his cervical spine revealed changes which might account for some of his symptoms. It was obvious

that this patient needed treatment and encouragement. He was fitted with a shoulder brace in an effort to correct his poor posture. He was given intermittent traction and a felt collar was applied. After the sixth treatment he was greatly improved and his poor posture was corrected. Two weeks after his treatment was started he was able to go to his place of business for two hours each day. He then came in at weekly intervals for intermittent traction and for observation. He and his whole family were greatly encouraged.

At times he continued to complain of difficulty in swallowing and of occasional dizziness when he got up suddenly from a sitting position. Sneezing and coughing seemed to aggravate his pain at all times. His walking improved somewhat. However in as much as his symptoms and clinical findings were suggestive of some other lesion he was hospitalized for myelographic studies, the only clinical test that had not been done. He had been told that he had two compression fractures in his lower back following the shock treatments. However the x ray films of his lower back and the myelographic studies were entirely negative for fracture and for any space-occupying lesion in the cervical spine.

He had a stormy time following the myelographic studies with more difficulty in swallowing and more dizziness. After a few days his symptoms subsided somewhat and he was able to return to his place of business for a few hours each day and was able to drive his car for short distances. He was last seen on December 10 1953 at which time he was feeling much better and was in very good spirits. Three days later his wife called to report that he had a cold and that he was having some difficulty in swallowing. That night he slept very little and was unable to swallow or to take any fluids by mouth. Early the next morning he sneezed, became cyanotic and expired before medical aid could be obtained.

An autopsy was done which revealed the following conditions: 1. Acute suppurative bronchiolitis, bilateral, with spreading and rapidly developing bronchopneumonia and

with resulting generalized acute toxemia and acute myocardial degeneration. 2 Persistent lymphoid tissue state, possibly being responsible for generalized lowered resistance. The persistence of lymphoid tissue in an abnormal amount was found in the thymus, the thyroid the spleen and all lymph nodes. 3 Cyst of the cerebellar vermis extending into the sub-arachnoid space and separating the cerebellar hemispheres. The cyst was not recognizable as a specific histologic lesion. There was no evidence of inflammation or of neoplastic disease. 4 Constriction of the esophagus immediately below the larynx. This constriction was apparently of congenital origin.

The following symptoms which this patient had could have been explained on the basis of cervical nerve root irritation: headaches, difficulty in swallowing, loss of balance, pain in the neck, numbness and tingling of the fingers, and aggravation of symptoms by hyperextension of the neck. The persistent hyperactive reflexes and staggering gait could not be explained on the basis of irritation of the cervical nerve roots. The encouragement which this patient received rather than the treatment may have been responsible for his improvement until he developed a severe and overwhelming bronchopneumonia against which he lacked the usual resistive forces.

A differential diagnosis can be made usually if one remembers that irritation or compression of the cervical nerve roots with radiation of pain is accompanied by deep tenderness at the site of the painful areas. There may be segmental areas of deep tenderness that are not painful until palpated, which is further evidence of nerve root involvement. If there is doubt concerning the differential diagnosis the simple procaine or local anesthetic injection test will dispel that doubt in most instances. Injection of a local anesthetic into myalgic areas which result from cervical nerve root irritation will reproduce momentarily the radicular pattern of pain and then give dramatic relief for days, weeks or months. Injection of a local anesthetic into a painful area where there is no associated tenderness will

give fleeting relief of pain in that area and there will be no reproduction of the radicular pain at the time of injection. One should then look elsewhere for the lesion or lesions responsible for the pain. Visceral or somatic structures which have the same segmental nerve supply will be the offenders in all probability.

Chapter 7

TREATMENT

IN as much as pain is the symptom which brings the patient to the doctor's office treatment must be designed for its relief, as well as for the restoration of function. Of necessity such treatment must be individualized because of the differences in pain tolerance and in the emotional and constitutional variations of each individual. The patient must be studied with consideration of these factors and not as just another patient with a pain in his neck. Patience, tolerance and understanding are necessary on the part of the physician. An attempt should be made to explain the situation to the patient in simple language and on the basis of a mechanical derangement. It should be explained that relief can be given but that remissions will occur from time to time. An effort should be made to teach the patient how to live with his neck and how to adjust his every day activities to the altered mechanics of his cervical spine.

The author cannot stress too frequently nor too loudly the importance of teaching each patient how he can protect his neck to avoid exacerbations of his symptoms. The physician, one skilled in the art of healing must be a teacher also and that in spite of the extra time factor involved. It is true that some patients resist teaching and some cannot learn, but at least the attempt should be made.

Attention should be given to the patient's general health and habits. Infections should be eliminated. Poor dietary habits should be corrected. Allergies and hormonal imbalances should be treated.

The prevention of injuries will of course eliminate the

necessity for treatment in a very large percentage of cases. Many colleagues, as well as patients, have inquired concerning the use of seat belts, or safety belts. The advantages and disadvantages of such appliances in motor vehicles in the prevention and/or causation of musculoskeletal and ligamentous injuries have inspired investigative and experimental work in this field much of which is well documented in Volume 9 of *Clinical Orthopaedics*.¹¹ The author's own opinion is "seat belts can only increase and intensify injuries of the neck." The weight of the average skull, which is six to seven pounds, balanced upon the slender and very flexible cervical spine makes it extremely vulnerable to injury on sudden forceful deceleration or acceleration of the body. If the body is restrained, the lashing effect upon the neck is greatly increased.

The importance of a knowledge of the injuries which occur to the spine, and more especially to the cervical portion of the spine must be stressed and restressed. There is a too great tendency particularly in the emergency rooms of most hospitals, toward inadequate examination and disposition of motor vehicle accident victims. If the victim can walk, or if he has no grossly obvious injuries he is often sent on his way with a bit of advice to take some aspirin or use some heat. What shades of ignorance or stupidity—or perhaps it is simple lethargy!

Any accident victim should have the benefit of a thorough examination including adequate radiographic studies, and he should be kept under observation for twenty four to forty-eight hours. No physician, be he intern or sage, should disregard this fact nor should he minimize any complaint of the patient for fear he might be involved in a liability claim.

MEASURES USED IN TREATMENT

Many treatment measures are at our employ. The following should be considered and used when indicated

- 1 Heat
- 2 Massage.
- 3 Injection of a local anesthetic
- 4 Traction
 - a. Motorized intermittent traction
 - b. Hand controlled intermittent traction
 - c. Continuous traction
- 5 Correction of poor posture
- 6 Immobilization
- 7 The cervical contour pillow
- 8 Drugs.
- 9 Psychotherapy

Heat

Heat is the most frequently used treatment for the relief of pain. It increases the blood supply and relieves some of the ischemia, pain and muscle spasm where applied. However its prolonged use may aggravate rather than relieve the symptoms. It should be applied at the source of the irritation and is usually more efficacious when applied to the posterior area of the neck. It may be beneficial, however if applied at the site of maximum pain and tenderness.

Diathermy, either microtherm or inductotherm is the type of heat which is used most universally in office practice. However hot moist packs are very gratifying to the patient. The Hydrocollator affords a convenient method for the use of hot moist packs in office and hospital practices. Many patients prefer this type of heat. Between office treatments the patient should be instructed to use hot packs at home. A large bath towel placed over the neck and shoulders and hot water from a shower allowed to run on the towel for five or ten minutes will often give

relief of pain and stiffness. This is a convenient and simple method of application of moist heat which is available to most patients.

Ultrasonic heat has been effective in the treatment of painful conditions, but it should be used with great care and by one who is fully trained in its use. It can do more damage than good.

Massage

Massage following the application of heat may be beneficial. Some of the very mild cases may need no other treatment. Even deep pressure over a painful area may relieve localized pain in some instances.

The Injection of a Local Anesthetic

The most dramatic relief of pain caused by irritation of the nerve roots is obtained by the injection of a local anesthetic into the painful tender areas. This is true particularly if localized areas of pain have been present for twenty-four hours or longer. The local anesthetic breaks the pain reflex by paralyzing the pain receptors and conductors. It relieves muscle spasm and ischemia. Its effect may last for days, weeks or months.

The injection should be given at the site or sites of maximum deep tenderness. If the area of maximum tenderness is over the posterior articulations the injection should be given there. One should be sure that the anesthetic material is placed about the posterior joints as well as in the posterior neck muscles. Frequently such an injection will relieve all the radicular pain. It is not necessary, nor is it possible except by the anterior route to inject the nerve roots themselves.

However if the point of maximum tenderness is in the suprascapular muscles or at the superomedial angle of the scapula the injection may be given in these areas, or in any other myalgic area. The most important part of the procedure is the momentary reproduction of the radicular pain

as the needle and local anesthetic enter the painful area. If the pain is not momentarily aggravated or reproduced the injection will be of little benefit.

The anesthetic should be injected in a stellate manner from the site of maximum tenderness until all pain is relieved (Figure 71). More than one injection may be necessary.

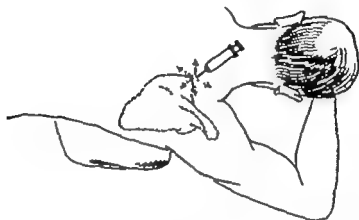

FIGURE 71 Injection of a local anesthetic in a stellate manner. The patient should be in a prone position with the head resting on the hands and with a folded pillow beneath the chest.

It must be remembered, as already stated, that a local anesthetic injected into areas of pain which are reflexly referred from somatic or visceral structures or pain from cord and brain lesions will not reproduce or aggravate the pain and will be of little or no value in relieving such pain.

In some instances it may be necessary or advisable to do a stellate ganglion block. Usually this procedure is not necessary unless paralysis of the sympathetic control seems essential.

The choice of the type of local anesthetic to be used should be considered. Procaine has been used more universally than any other local anesthetic. However many patients have severe reactions following injections of this solution. During the past five years the author has used only monocaine solutions and has had no undesirable reac-

nons. The so-called long lasting anesthetic agents and those with an oil base should not be used

Certain precautions should be used to prevent the possibility of an undesirable reaction. The patient should be given a barbiturate fifteen or twenty minutes prior to the use of a local anesthetic. A one-half per cent solution should be used rather than the usual one one and a half or two per cent solutions. Greater quantities of a one half per cent solution can be used without fear or trepidation. The inadvertent injection of a one-half per cent solution into the blood stream or the spinal canal will not be disastrous, whereas a stronger solution might prove fatal. The injection should be done with the patient lying down rather than in the upright position. An injectable barbiturate should be available in the event a severe reaction does occur. If however the reaction should be of the depressant type, a stimulant drug should be available. If there is any history of a previous sensitivity to a local anesthetic a skin test should be made.

Traction

Traction has been used in the treatment of neck injuries for many decades. It may be employed as continuous traction or as intermittent traction.

Continuous traction assures a certain amount of immobilization of the cervical spine and relieves muscle spasm. If correctly applied, it straightens the cervical spine and enlarges the intervertebral foramina to relieve compressive or irritative forces upon the nerve roots. However the conventional method of application by a head halter is not well tolerated because of the discomfort to the chin and lower jaw. The conventional amount of weight of five to ten pounds does nothing more than lift the weight of the head from the neck, and keep the patient still to some extent.

Skull traction, by some type of tong is the most effective means of obtaining and maintaining constant traction and

any amount of weight up to forty or fifty pounds is well tolerated by the patient. However this type traction is reserved for certain fracture dislocation cases usually.

The use of motorized intermittent traction is supplanting all other methods of traction application except of course, skeletal or skull traction. Intermittent traction relieves muscle spasm. It has a massage like effect upon the muscles and the ligamentous and capsular structures. It reduces swelling and promotes better circulation in the tissues. It prevents the formation of adhesions between the dural sleeves of the nerve roots and the adjacent capsular structures. In some instances it may free the adhesions. In some chronic cases where adhesions have been present for some time it may aggravate the symptoms of nerve root irritation because of the tug it places upon the adherent nerve roots.

Motorized Intermittent Traction

The most advantageous intermittent traction is that which can be controlled in the amount and in the duration and that which gives the maximum amount of traction with the minimum amount of discomfort to the patient's chin and jaw. This can be accomplished with the Tractolator machine which is the original intermittent traction machine designed by Griffith and perfected by Judovich and Yellin (Other types of traction machines are now available). Two Tractolator units (Figures 72(A)&(B)&73(A)) are available—the chair and bed units. The chair unit is recommended for office practice and the bed unit for hospital use. However the author uses both units in the office and prefers the bed unit because it allows the application of intermittent traction with the patient completely relaxed in a semi jackknife position (Figure 72(B)). Invariably the patients fall asleep during their treatments, especially if hot packs are applied to the neck during the treatment.

J. L. Miller M.D., Chief of the Department of Radiolo-



FIGURE 72A. Motorized intermittent traction (Tractor) (A) Chair unit.

Available through Louis Yellin, Incorporated, Philadelphia, Pennsylvania.

gy at Baylor Hospital, Mr. Joseph Perrizzolo, Chief Technician and the author have done cineradiographic studies of the cervical spines of several patients during treatment with the Tractolator. Ten pounds of traction as indicated on the scale of the machine, lifts the weight of the head from the neck but produces no visible distraction of the vertebrae. Twenty to twenty-five pounds of pull does produce visible distraction of the vertebrae and increases the size of the intervertebral foramina as demonstrated in the oblique position. With thirty-five pounds of pull separation is still more marked, and the normal forward curve is completely straightened (Figure 74).

Patients with post-injury and degenerative changes in the cervical spine, show little or no actual distraction of the involved vertebrae. This is due to the thickening and fibrosis of ligamentous and capsular structures (Figure 75).

Treatments should begin with fifteen to twenty pounds of traction and the pull gradually increased to thirty-five or forty pounds over a period of several treatments. Some heavy muscled patients may require as much as fifty pounds of traction.

Judovich recommended injection of the anterior scalenus muscle with procaine immediately prior to the application of cervical intermittent traction.¹² The author has not followed this procedure as a routine measure. It may be necessary in selected cases where there is marked spasm of the scalene muscles, or in patients whose straight lateral films show marked reversal of the normal forward curve of the cervical spine.

Injection of other myalgic areas may be necessary prior to the administration of motorized intermittent traction. This should be determined by the severity and duration of the symptoms.

The author recommends daily thirty minute intermittent traction treatments for three to six days, followed by treat-

FIGURE 72B Motorized intermittent traction. (Tractor) Bed unit set-up for office use

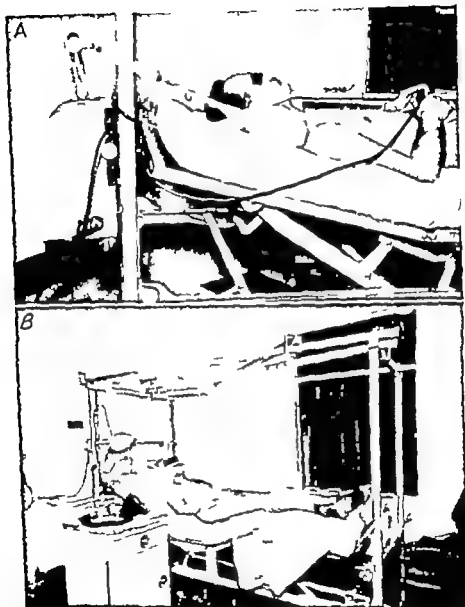

FIGURE 3(A)&(B) Bed traction. (A) Motorized intermittent traction—bed model. (B) Continuous traction



FIGURE 7 B Motorized intermittent traction. (Tractor) Bed unit set-up for office use.

twelve to twenty-four inches away. Weights may then be attached to the end of the rope for traction (Figure 76). An assistant can lift or raise the weights at desired intervals. This is a rather crude method of traction application, but it can be used if no other method is available.

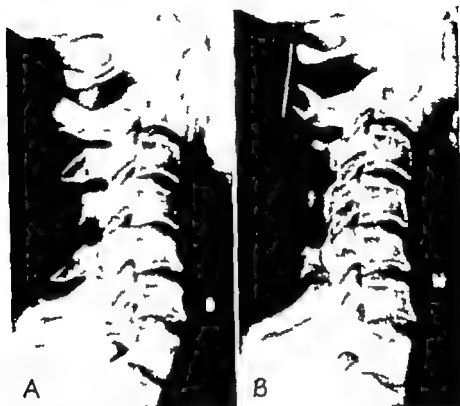

FIGURE 75 A straight lateral view of a cervical spine which had been injured ten months previously is shown in (A). Note the reversal of the forward curve. Thirty five pounds of traction produces very little distraction of the vertebrae and the reversed curve is slightly increased as shown in (B). This is due to the thickening of the ligamentous and capsular structures and to their decreased elasticity which follow sprain injuries.

A few words of caution in the use of this apparatus is indicated. In as much as the amount of pull varies with the friction of the ropes on the pulleys and the position of the patient, a scale to measure the amount of pull should be placed between the patient and first pulley (Figure 76).

ment three times a week for one or two weeks. Following this, one or two treatments each week may be necessary for a period of two or three weeks. However, some cases may require no more than five or six treatments. Others may be kept comfortable with one treatment each week for an indefinite period of time.

Hand Controlled Intermittent Traction

Another type of intermittent traction which is hand controlled has been used in office practice. The patient is placed

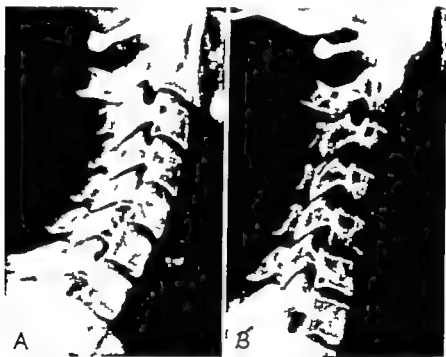

FIGURE 74 Radiographs of a cervical spine without traction is shown in (A) and with thirty five pounds of traction in (B). With thirty-five pounds of pull the cervical spine is straightened and there is visible distraction of the vertebrae. The size of the intervertebral canals is definitely increased.

in a chair beneath a pulley on a hook in the ceiling. A head halter is applied to the patient, a rope is attached to the spreader of the halter and placed through the pulley then through a second pulley which is placed in the ceiling

traction should be used with the weights placed in front of the patient to assure a slightly forward direction of the pull

Continuous Traction

If motorized intermittent traction is not available or if



FIGURE 77 On-the-door traction, which the patients can use at home

continuous traction is indicated the patient should be hospitalized. This type traction requires constant supervision and its correct application is important. The direction of the pull should be in a straight line with the neck or

The friction of the rope on the pulleys will alter the amount of actual traction so that twenty pounds of weight at the end of the rope will produce approximately fifteen pounds of traction. However, if the patient slumps or slides down in the chair the actual pull may be increased to

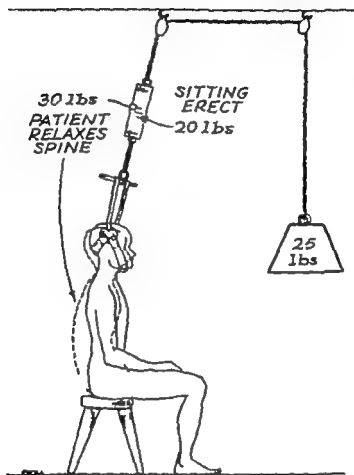

FIGURE 16 Hand controlled traction.

twenty five or thirty pounds without altering the position of the weights.

It is not advisable to use more than twenty pounds of weight with this type traction. Fifty pounds of weight has caused severe ligamentous and cord damage. It is unnecessary and dangerous to use that amount of traction. This

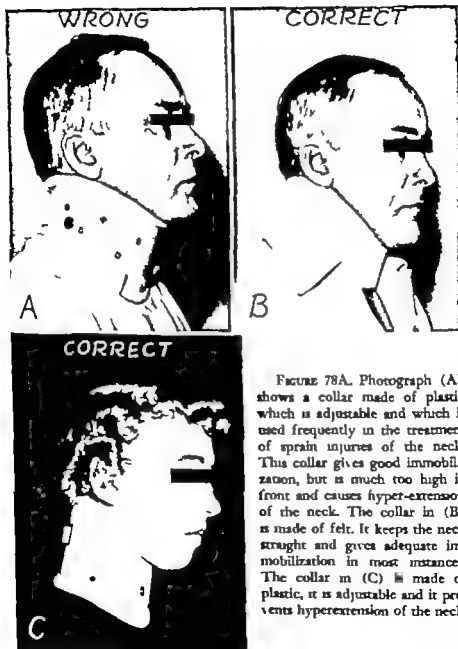

FIGURE 78A. Photograph (A) shows a collar made of plastic which is adjustable and which is used frequently in the treatment of sprain injuries of the neck. This collar gives good immobilization, but is much too high in front and causes hyper-extension of the neck. The collar in (B) is made of felt. It keeps the neck straight and gives adequate immobilization in most instances. The collar in (C) is made of plastic, it is adjustable and it prevents hyperextension of the neck.

above the neck so that the cervical spine is straightened or placed in slight flexion. The patient should be in a jackknife position for complete relaxation, and a small soft roll or pillow should be placed beneath the neck (Figure 73B). A patient placed flat on a bed with traction applied to the neck suffers a great deal of abdominal distress but in the jackknife position this does not occur. If the traction is applied with the neck in hyperextension the pain will usually be aggravated.

The amount of weight should vary with the individual's tolerance. Most patients can tolerate four to ten pounds of constant traction without too much discomfort from the head halter. If halter traction causes too much discomfort it may be necessary to use head tongs for skeletal traction.

It is important that the patient be sedated for twenty-four to forty-eight hours so that the maximum effects of the traction will be realized. As the symptoms subside the amount of weight can be reduced and then removed for short periods. Some type of collar immobilization should be used when the patient is allowed to be ambulatory.

In some instances it may be necessary to permit the patient to use traction in the home, but in no event should this be allowed without proper instruction in its correct usage (Figure 77). Woe unto the doctor who hands the patient the traction apparatus and tells him to go home and get in it for he will have an unhappy patient whose pain will not be relieved and who will look for another doctor.

There are no contraindications to cervical traction if it is properly used. In rare instances it may aggravate the symptoms at first. Patients who have had previous injuries to the lower back may experience pain in that area when receiving cervical traction. This is due to an adherent dura or to an adherent dural sleeve of a nerve root at that level.¹⁴

Correctly controlled motorized intermittent traction in the author's experience has given the best results and has greatly reduced the need for hospitalization.

have healed. Chronic cases may need only immobilization for short intervals.

If it is necessary to apply a collar or brace for immobilization its use should be continued until all symptoms have subsided and then it should be gradually discontinued at short intervals until the patient learns to adjust his activities to his neck or his neck to his activities.

Some of the collars used by the author are shown in Figures 78, 79 & 80. The degree of immobilization needed will determine the type of collar to be used.

Posture Correction

Correction of poor posture and of poor postural habits is of utmost importance in the treatment program, and all corrective measures should be directed toward straightening the cervical spine. Drooping of the shoulders, which causes a compensatory hyperextension of the neck, can usually be corrected by the use of some type shoulder brace (Figure 81). The brace should be worn until the patient becomes posture conscious and is able to hold the shoulders up and back without the assistance or reminder of any restrictive brace. When the correct position of the shoulders is maintained the cervical spine is held in a more normal relationship and hyperextension of the neck is obliterated. This position does not obstruct the so-called cervicothoracic outlet.

In some instances shoulder braces will relieve the pain associated with cervical nerve root irritation and no other treatment may be needed.

To avoid hyperextension of the neck the following in-

Immobilization

Immobilization of the cervical spine with some type of brace or collar is essential in the treatment of acute injuries. Collars or braces should be designed to hold the neck in the optimum position for healing of the sprained or injured ligamentous and capsular structures. This position must be with the neck straight and the chin "tucked in." Braces

FIGURE 78B How to make a felt collar. Cut two pieces of felt as illustrated, and one piece of four inch Stockinet. Place the smaller piece on the larger piece and pull both pieces through the stockinet. The ends of the stockinet can be secured by safety pins when the collar is applied, as shown in Figure 78A(B). This collar is adequate and gives sufficient immobilization for most sprain injuries of the neck.

which hold the neck in hyperextension are completely wrong in principle and should never be used for the treatment of sprain injuries (Figure 78(A)). Immobilization in hyperextension causes further stretching of the anterior longitudinal ligament and allows the posterior ligamentous structures to heal in a shortened position.

In acute injuries immobilization should be continued for three weeks, or until the sprained or fractured structures



FIGURE 80A The Miller neck brace which is an excellent support when rigid immobilization is indicated

FIGURE 80B Front and side views. The Yellin neck brace. This brace is made in two pieces and is adjustable. It is of minimum weight and affords adequate immobilization for treatment of cervical sprains.



FIGURE 79A Collars for immobilization of the cervical spine. The felt collar covered with stockinet is shown in (A). Collar made of sponge rubber and covered with soft white leather which is reinforced with a piece of stiff leather is shown in (B). The collar in (C) is a molded leather collar which is made in two parts, and the collar in (D) is made of elastic.



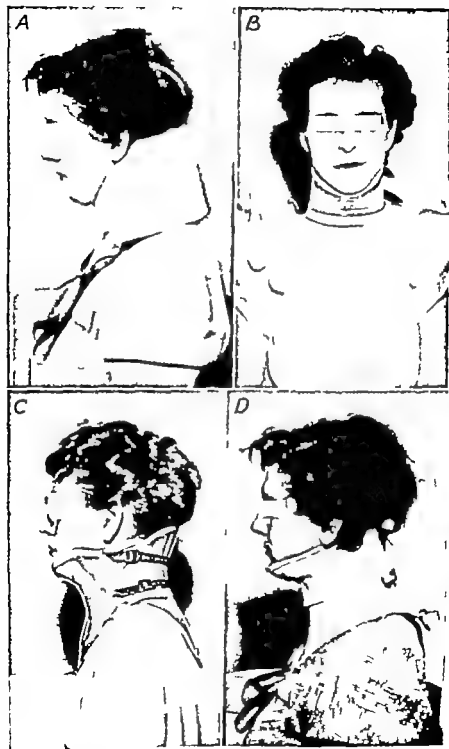

be necessary but the most essential corrective measure is the determination of the patient to help himself. Braces and supports for posture improvement are only crutches. They should be used intelligently and discontinued as soon as possible.

The Cervical Contour Pillow

In as much as many patients complain of increased pain and discomfort at night the correction of poor sleeping posture should be considered in all instances. Many people sleep on one or more pillows which causes prolonged flexion of the neck and aggravation of pain. Sleeping without any pillow aggravates the symptoms. Some patients think they cannot sleep unless they are in the prone position. This keeps the neck rotated and laterally bent for long periods.

The author by a process of trial and error, developed the Cervical Contour Pillow (Figure 82). This pillow is eighteen inches long and eight inches in diameter. It should be stuffed with feathers and down, or with dacron. When in use it should be flattened in the center so that the neck rests on the proper amount of support for comfort. This leaves a bulge on either side which prevents too much rotation and lateral bending. If the patient sleeps on his side the bulge at either end gives adequate support to assure comfort and to keep the neck straight.

Lateral radiographs of the cervical spine made without any pillow under the neck with a regular pillow beneath the head and with the neck upon a Cervical Contour Pillow illustrate well the advantage of this pillow (Figure 83A, 83B & 83C).

The Cervical Contour Pillow has been one of the greatest adjuncts in the treatment of cervical nerve root irritation, and in many cases no other treatment is needed.

Drugs

Drug therapy has its place, too, in the treatment of these

structions are essential 1 Squat, don't stoop 2 Use a step ladder for doing work above eye level 3 Put a cushion in the car seat or raise the car seat for direct vision above the level of the steering wheel 4 Use reading glasses rather than bifocal glasses 5 Sit straight and hold the neck straight 6 Don't prop the chin on the hands 7 Don't slump 8 Lie down sideways and get up sideways.

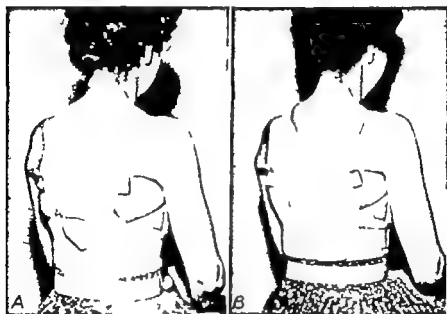

FIGURE 81 Shoulder braces to correct round shoulders and, hence, to straighten the cervical spine

To avoid prolonged flexion of the neck the following instruction should be given 1 Don't read in bed 2 Sit in straight back chairs with arm rests 3 Use a reading stand for prolonged reading 4 Lower desk chairs or raise desks 5 Try to keep all work at or near eye level.

Many individuals sit, stand and walk as if they were falling apart, or as if they were too tired or too lazy to maintain any semblance of correct postural attitudes. However with persistence on the part of the doctor these poor postural habits can be corrected. Corrective exercises may



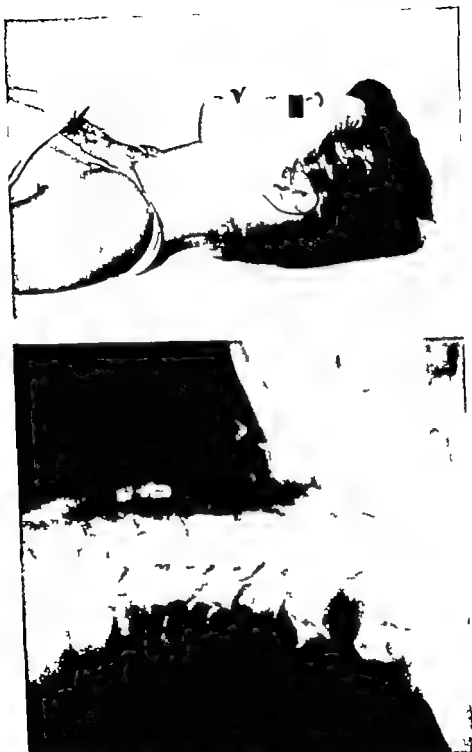

FIGURE 83A Photograph and radiograph of a neck with no pillow beneath it. Rotate the book ninety degrees to see the position of the cervical vertebrae

painful conditions. Any of the Mephenesin preparations, and other muscle relaxant drugs, are beneficial in many cases. Phvatromine-H, which consists of Physostigmine Salicylate and 1-Hyoscyamine Hydrobromide is of great benefit in treating those patients who have marked muscle spasm. Injection of one cc may be given before the patient

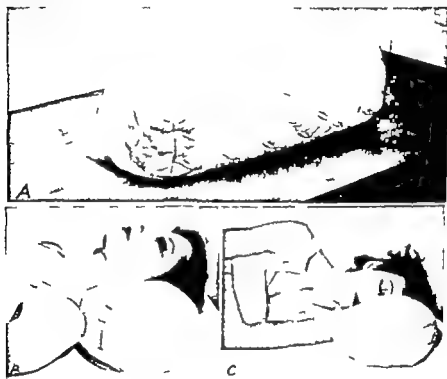

FIGURE 87 The Cervical Contour Pillow (Designed by the author for correct sleeping posture.)

starts his heat and intermittent traction treatment. This has eliminated the necessity for monocaine or procaine injections in many instances. A tranquilizing drug may be of value to relieve muscle spasm and tension in many cases. The usual analgesics and sedatives may be indicated in some cases for temporary relief of pain.

The patient's general condition can be improved in some instances by the intelligent use of vitamins. Large doses of vitamin B₁₂ may be of some value in those patients who



FIGURE 81C. The same neck with a Cervical Contour Pillow beneath it. In the horizontal position the neck appears to be in hyperextension. Rotate the book ninety degrees to see that there is only a normal forward curve of the neck and no hyperextension. This is the most comfortable sleeping or supine position.



FIGURE 83B The same neck with an ordinary pillow beneath it. Rotate the book again to see the position of the vertebrae.

intermittent traction should be given daily. The collar can be discontinued gradually. By the end of three or four weeks no further treatment should be necessary.

Patients with acute symptoms who are seen immediately after a neck-lash injury should receive daily intermittent traction treatments preceded by some type of heat. A collar should be applied for immobilization and worn constantly for a period of two to four weeks.

The patients with sub-acute and chronic symptoms may be treated with monocaine or procaine injections, depending on the severity of the symptoms, followed by daily intermittent traction treatments for one week or until all the symptoms have subsided completely. Many of these cases benefit from some type of immobilization.

Patients who have severe shoulder pain with limitation of glenohumeral motion of only a few days or weeks duration should have a local anesthetic injected into the suprascapular muscles, followed by heat and intermittent traction. Not infrequently a complete range of shoulder motion can be restored following one injection. Other cases require repeated injections and supervised active exercises before motion can be restored.

The frozen shoulder may require manipulation under a general anesthetic. However conservative measures should be tried first because the post manipulation convalescence requires a long period of active treatment and because dislocation of the shoulder sometimes occurs during or after manipulations. If manipulation is necessary immobilization of the shoulder with the arm in ninety degrees or more of abduction should be maintained for ten days. During this time the brace may be removed daily for pendulum exercises of the shoulder. At the end of ten days, active exercises should be started and continued until full mobilization is restored.

If a calcium deposit is present in one of the tendons of the shoulder cuff it should be removed by aspiration under

have marked hypertrophic changes. In some instances hydrocortone or Butazolidin may be indicated. If osteoporotic changes are present androgen and/or estrogen therapy may be necessary. If the symptoms in women are aggravated during the premenstrual period due to hormonal imbalance, treatment should be directed toward the correction of premenstrual tension and edema.

Hydrochloric acid and calcium therapy by mouth may be necessary especially in patients past fifty years of age.

Psychotherapy

In as much as mild concussions occur with neck lash injuries some of these patients develop psychoneurotic changes. Many patients seeking relief have visited so many doctors that they have been labeled neurotics. Psychotherapy may be needed before satisfactory results are obtained.

Emotional stress and strain aggravate the symptoms. In many instances a simple explanation of this fact will give the patient a better understanding of his symptoms and may help to relieve the tension associated with emotional upsets.

TREATMENT OF SPECIFIC CONDITIONS

Those patients who have severely acute symptoms with apparent locking of the facets are best treated by the injection of a local anesthetic at the site of maximum tenderness over the posterior articulation. Within a few seconds the pain will subside. Gentle traction with the hands should be applied then and the head passively turned in all directions. The relief of pain and the restoration of motion are thus accomplished within a few moments. Diathermy should be given for twenty or thirty minutes to permit further relaxation. Some type of immobilization should then be applied and worn for at least ten to twenty days. During this interval fifteen to twenty pounds of motorized

intermittent traction should be given daily. The collar can be discontinued gradually. By the end of three or four weeks no further treatment should be necessary.

Patients with acute symptoms who are seen immediately after a neck-lash injury should receive daily intermittent traction treatments preceded by some type of heat. A collar should be applied for immobilization and worn constantly for a period of two to four weeks.

The patients with sub-acute and chronic symptoms may be treated with monocaine or procaine injections, depending on the severity of the symptoms, followed by daily intermittent traction treatments for one week or until all the symptoms have subsided completely. Many of these cases benefit from some type of immobilization.

Patients who have severe shoulder pain with limitation of glenohumeral motion of only a few days or weeks duration should have a local anesthetic injected into the suprascapular muscles, followed by heat and intermittent traction. Not infrequently a complete range of shoulder motion can be restored following one injection. Other cases require repeated injections and supervised active exercises before motion can be restored.

The frozen shoulder may require manipulation under a general anesthetic. However conservative measures should be tried first because the post manipulation convalescence requires a long period of active treatment and because dislocation of the shoulder sometimes occurs during or after manipulations. If manipulation is necessary immobilization of the shoulder with the arm in ninety degrees or more of abduction should be maintained for ten days. During this time the brace may be removed daily for pendulum exercises of the shoulder. At the end of ten days, active exercises should be started and continued until full mobilization is restored.

If a calcium deposit is present in one of the tendons of the shoulder cuff it should be removed by aspiration under

a local anesthetic and the area irrigated with saline solution until all the deposit has been removed. Then twenty five milligrams of hydrocortone acetate should be injected through the same needle. This gives dramatic relief of pain and the patient usually has full painless motion within two or three days, whereas two or three weeks were required for mobilization of the shoulder prior to the use of hydrocortone. Further treatment should then be directed toward the cervical spine.

Epicondylitis at the elbow associated with cervical nerve root irritation is best treated by injection of five cc of local anesthetic at the site of maximum tenderness. Through the same needle one half cc of hydrocortone acetate should then be injected. The pain will be relieved immediately following this treatment. However a few hours later the discomfort at the epicondyle may be severe for twelve to twenty four hours. Usually by the second morning after the injection the patient awakens completely free of pain and with full restoration of function.

Fibrotic changes in the palmar fascia, resembling Dupuytren's contractures, can be relieved, if irreversable changes have not occurred by blocking the stellate ganglion to paralyze the vasoconstrictors and improve the blood supply.

Those patients who have headaches which are of cervical nerve root origin will in many instances, obtain complete relief of head pain following one or two intermittent traction treatments. Others may require the injection of a local anesthetic at the level of C2, C3 and C4 or at the point of maximum tenderness over the occiput, which is the point where the main trunk of the posterior ramus of the second cervical nerve pierces the semispinalis capitis and the trapezius muscles to supply the scalp as the greater occipital nerve.

In rare instances it may be necessary to resect a small

portion of this nerve to relieve persistent headaches. This should be done in those very few cases which obtain relief from their headaches for only a few hours after the injection of the nerve with a local anesthetic. The operation should be done under a local anesthesia to facilitate the exact localization of the nerve. The patient can tell the operator the exact instant the needle pierces the nerve. The syringe should be removed from the needle then, leaving the needle in place. With another needle and syringe the surrounding tissues should be infiltrated and the incision made at the site of the previously placed needle to expose the nerve. The nerve can be resected easily after it has been freed from the accompanying occipital artery.

Blurring of vision and loss of balance can be relieved with intermittent traction usually. Several patients who have had uncontrolled Ménière's disease have been completely relieved by the use of intermittent traction. Some cases may require injections of a local anesthetic and immobilization of the neck before relief of symptoms is obtained.

Fractures of the odontoid process of an articular process and of the lamina should be treated by adequate immobilization until the fractures have healed. Usually a brace which is adjustable for some traction effect is most comfortable. After six to eight weeks the brace may be removed for short intervals and intermittent traction started. No more than ten pounds should be used during the first two or three treatments. The amount of pull can then be increased very gradually over a period of two or three weeks. If at any time traction causes pain it should be reduced in amount or discontinued entirely for a few days.

Overriding spinous processes which are responsible for limitation of motion, pain in the neck and irritation of nerve roots in some instances may require removal for relief of symptoms. O'Donoghue reports good results following this procedure.²² Two of his cases are shown in

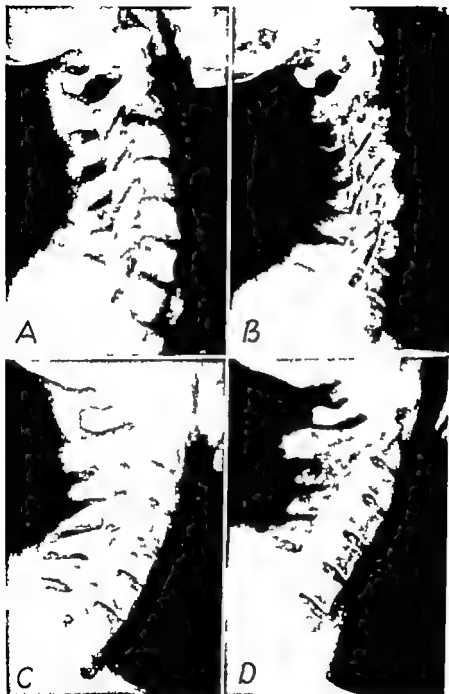

FIGURE 84 Radiographs of two cervical spines, (A) and (C) which were made with the necks in hyperextension and which show overriding of the spinous processes of the fourth, fifth and sixth vertebrae. Films (B) and (D) were made with the necks in hyperextension a few weeks following removal of the spinous processes. (O'Donoghue's cases.)

Figure 84 One of the author's cases of overriding spinous processes which was completely relieved by removal of the fifth and sixth spinous processes is shown in Figure 85. This patient had had an operation for a ruptured disc" two years previously. No "disc" was found, and the patient had continued to have the same pain in the upper rhomboid

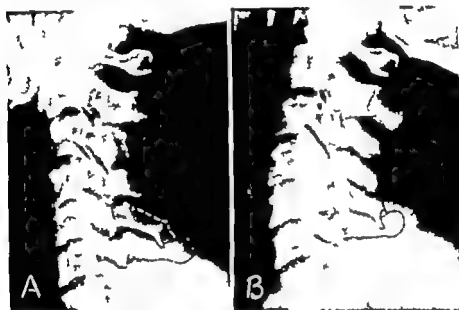

FIGURE 85 Overriding spinous processes of the fifth and sixth vertebrae. A partial facetectomy was done in 1955 to relieve nerve root compression of the sixth nerve root on the right side. The patient was not relieved of the pain in the posterior muscles of the right shoulder. He was treated by the author in 1957 with motorized intermittent traction, injections of a local anesthetic and with a collar to hold his neck in a straight or slightly flexed position, with good results. However when treatment was stopped his symptoms returned. Removal of the overriding spinous processes gave him complete relief.

area which he had had before the disc operation. The relief which he received from removal of the overriding spinous processes was most gratifying.

In rare instances one may be tempted to recommend surgical explorations for some of the recalcitrant cases. It is the author's opinion that cervical laminectomies should be reserved for those cases which show positive evidence



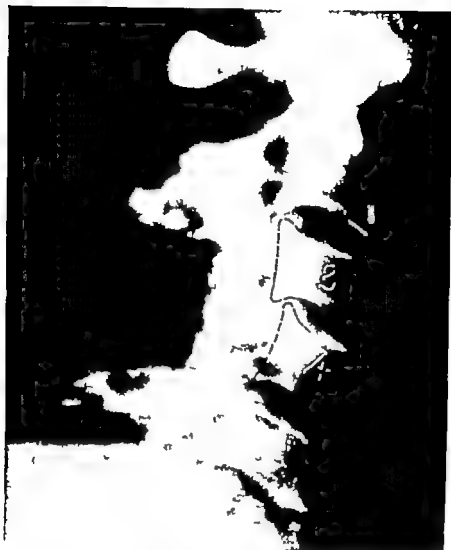

FIGURE 86 A lateral radiograph of a patient who had an exploratory operation at the third and fourth vertebrae, in 1950. This man had had diving injuries and falls on several occasions during the previous twenty years. Prior to the surgery he had noticed some numbness of his hands which occurred while he was mowing a lawn. He had some difficulty with fine movements of his hands. Following surgery he had a very stormy convalescence for some four or five months. In 1957 he could not use his hands as well as he did prior to the operation, and at this time he has developed signs of cord compression due to the posterior subluxation of C 3 on C-4 and the inevitable increasing hypertrophic changes.

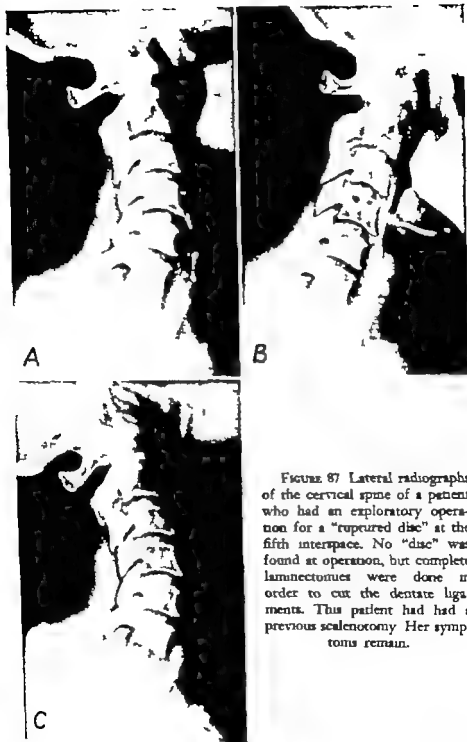

FIGURE 87 Lateral radiographs of the cervical spine of a patient who had an exploratory operation for a "ruptured disc" at the fifth interspace. No "disc" was found at operation, but complete laminectomies were done in order to cut the dentate ligaments. This patient had had a previous scalenotomy. Her symptoms remain.

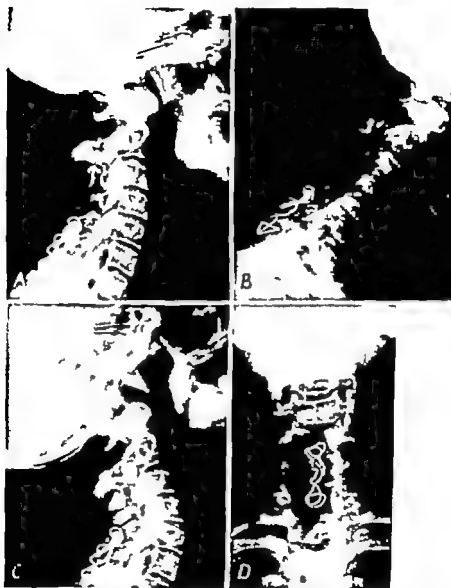

FIGURE 88. Radiographs of the cervical spine of a patient who first had symptoms of cervical nerve root irritation in 1950. After a short six days of traction failed to relieve the pain in her right shoulder and arm, the fifth, sixth and seventh vertebrae were fused. Several months later following myelographic studies, a "ruptured disc" was removed between the sixth and seventh vertebrae on the right side. Several months later the upper portion of the cervical spine was explored and screws were used across the joints for fixation. Eight months later the screws were removed and a cordotomy was done. In 1957 the patient still had irritation of the cervical nerve roots, plus a stiff neck and complete loss of sensation on the right side!



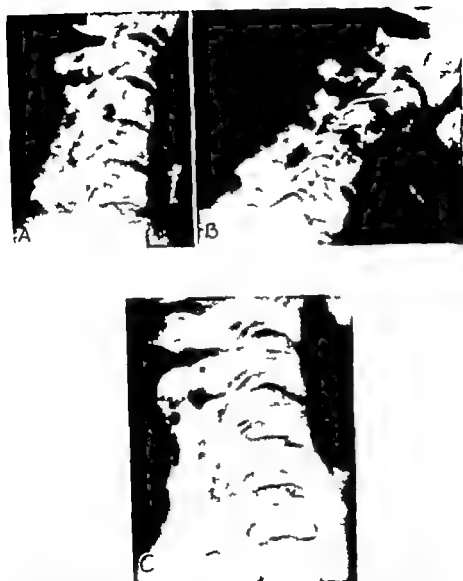

FIGURE 89 Lateral radiographs of a patient who had an exploratory operation of the fourth left nerve root and a spinal fusion of the third, fourth, fifth and sixth vertebrae, three years previously. She had been in an automobile accident seven years prior to surgery and had had symptoms of nerve root irritation for six months. In 1957 her symptoms of nerve root irritation are still present and she has the added burden of a stiff neck.

of cord compression from subarachnoid space occupying lesions

Surgical procedures on the cervical spine are not too difficult, but the aftermath may be devastating to the patient. Figures 86, 87, 88 and 89 are interesting examples to contemplate. Conservative treatment may be discouraging in some cases, and it is time consuming in many cases. However, if one can learn the art of conservatism, the results will be gratifying.

If one must operate on a patient for persistent and resistant nerve root irritation, a simple facetectomy is the procedure of choice (Figure 90). It is in the intervertebral canals that irritation of the cervical nerve roots occurs. Removal of the posterior wall of the canal will enable exploration of the nerve root and will relieve the compressive forces upon the nerve root by elimination of the posterior confining wall. Adhesions about the nerve root can be freed, and even the spur formation at the margins of the lateral interbody joint can be removed if necessary.

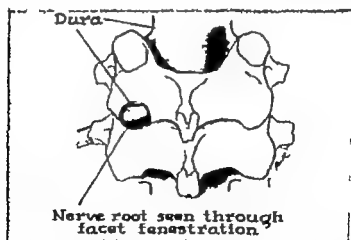

FIGURE 90 Facet fenestration to relieve nerve root compression. This is the simplest operation for decompression of a cervical nerve root. A laminectomy is not necessary unless there are indications of cord compression.

CONCLUSIONS

In conclusion it must be stressed again that treatment should be definitive and individualized. Good results can be obtained by conservative measures but the problem of permanent damage to the ligamentous and capsular structures of the joints, as well as to the intervertebral discs, remains.

It is impossible to estimate the exact amount of residual disability but it can be stated with certainty that these joints will be intolerant of unusual stress or strain. They will be subject to further damage on even slight provocation. Patients should be taught the importance of proper usage and protection of their necks to prevent recurrent attacks of pain and disability. The resulting disability will be dependent upon the functional demands made upon the cervical spine and upon the ability of the patient to adjust to and to tolerate the limitations imposed upon his activities. Even with guarded usage degenerative changes are inevitable. However, early recognition and treatment of sprain injuries of the neck may minimize or delay the late degenerative changes.

Surgery should be avoided unless there are absolute and definite indications for it otherwise the results from operative procedures will be disappointing and the symptoms may be worse than they were before surgery was done. These cases are treatment cases which require time, patience and understanding but the results will be gratifying.

The surgeon who believes that his scalpel can cure the ills of the cervical spine should take time to live with his patients before and after surgery. If he does this, he would be more cautious in the selection of patients for cervical spine surgery. The most beautiful surgical technique may fail if there is not the proper indications for its execution. The patient's future must be of prime concern.

The importance of cervical investigation in any patient with head, neck, chest, shoulder and arm pain cannot be

over-emphasized. The usual diagnosis of arthritis, bursitis, neuritis, muscular rheumatism, fibrositis, fascitis, tendinitis, pseudo-angina, migraine, etc. should not be made until cervical nerve root irritation has been ruled out entirely, if that is possible.

REFERENCES

- 1 BEHAN, RICHARD J *Pain* New York Appleton, 1914
- 2 BENNETT, SIR WM Some clinical aspects of pain *Br M J.*, 2 1-4 1904
- 3 BOYILL AND DRAZEK An anatomic study of the cervical spine. *University of Mich Med Bul.*, 16 387-398 1950
- 4 BREASTED JAMES HENRY *The Edwin Smith Surgical Papyrus* Univ Chicago Press, 1 319-323 1930
- 5 *Cunningham's Text Book of Anatomy* London, Oxford.
- 6 DAVIS, A G Injuries of the cervical spine. *J.A.M.A.*, 127 149 156 1944
- 7 GAY AND ABBOTT Common whip lash injuries of the neck. *J.A.M.A.*, 52 1698 1704 Aug 1953
- 8 EVANS J A. Reflex sympathetic dystrophy *Ann Int. Med.*, 26 417-426 Mar 1947
- 9 FIELDING, W F *Cineradiography of the Normal Cervical Spine* Audio-visual Program, American Academy of Ortho Surg., 1957
- 10 HADLEY, LEE *The Spine* Springfield, Thomas, 1956
- 11 JACKSON, RUTH The cervical syndrome. *Clinical Orthopaedics* 5 138 148 Philadelphia Lippincott, 1955
- 12 JACKSON RUTH The mechanism of cervical nerve root irritation. *Dallas M J.*, 38 71 72 June 1952
- 13 JUDOVICH & BATES *Pain Syndromes* Philadelphia, Davis, 1953
- 14 KAPLAN E. B Anatomy of recurrent meningeal branch of spinal nerves. *Bul Hosp Joint Dis* 8 108 Apr 1947
- 15 KAPLAN L., AND KENNEDY F Effect of head posture on the manometrics of cerebrospinal fluid in cervical lesions. *Brain* 73 337 345 Sept 1950
- 16 KEYES D C. Personal communication.
- 17 KULOWSKI JACOB Motorist injuries and motorist safety *Clinical Orthopaedics* 9 351 344 Philadelphia, Lippincott 1957

- 18 KUNTZ, ALBERT. Afferent innervation of peripheral blood vessels through the sympathetic trunks. *South. M. J.*, 44:673-778 1951
- 19 LEWIS AND COBURN. The vertebral artery. *Mo. Med.*, Dec. 1956
- 20 MUSSER, J. H. Pain of obscure origin simulating neuritis, neuralgia, or organic lesions. *Pennsylvania M. J.*, 1905
- 21 O'DONOGHUE, ARCH. F. Personal communication.
- 22 OPPENHEIMER, A. The swollen atrophic hand. *Surg. Gynec. & Obst.*, 67:446-450 Oct 1938
- 23 OVERTON AND GROSSMAN. Anatomic variations in the axo-cervical articulations. *West. Ortho. Assn.*, 1950
- 24 PETERSON AND GRAHAM. Stiff Neck. *West. Ortho. Assn.*, 1956
- 25 RUFDMANN, ALBERT D. Automobile safety device head rest to prevent whip-lash injury. *J.A.M.A.*, 164:1889 Aug 24 1957
- 26 STEINDLER, A. *The Cervical Pain Syndrome* Instructional Course Lectures, Ann Arbor: Edwards, 1957
- 27 STOOKEY, B. Compression of the spinal cord due to ventral extradural cervical chondromas. *Arch. Neuro. and Psych.* 20:275-290 1928
- 28 SUNDERLAND, SYDNEY. A classification of peripheral nerve injuries producing loss of function. *Brain*, 74:491-516, 1953
- 29 TROLARD, A. Quelques articulations de la colonne vertébrale. *Int. Monat. Anat. u. Phys.* 10 1893
- 30 VON LUSCHKA, H. *Die Halbergelenke des Menschenlebens Körpers* G. Reimer 1858
- 31 WEBB AND WOODHALL. *Peripheral Injuries* Philadelphia, Saunders, 1945

INDEX

A

- Abbott, 146
- Abdominal distress in jackknife position, 151
- Abnormal laxness of joint structures, 66
- Absence of posterior articulations, 26
- Acetate, hydrocortone, 165
- Acrobatic football injuries, 65
- Acute
 - exacerbations of chronic symptoms, 86
 - myocardial degeneration, 134
 - suppurative bronchiolitis, 133
 - toxemia, 133
 - unilateral subluxations, 89
- Adhesions, 53 63 93 142, 173
 - about the nerve roots, 93 173
 - formation of 63
 - of artery 53
- Adhesive
 - arachnoiditis, 120
 - capsulitis, 90, 123
- Age of patient as significant, 82
- Alar ligament, 12
- Allergies, 73 116
 - reactions of 73
- Alterations in the intervertebral foramina, 26-28, 36-37 40 44 52 112
- Analgesics, 159
- Anatomy 4-34
 - of disc and ligaments in cervical spine, illustration of 15
 - of vertebral artery 32 33
- Androgen and estrogen therapy 163
- Anesthetics, 134 139-141
 - local, 134 139-141
 - long lasting 141
- Angle of inclination of posterior or apophyseal joints, illustration of 13
- Angulation, posterior 101
- Ankylosis, 71 73 75 76
 - arthritis, 73 75
 - of the spine, radiographs of 75
 - spondylitis, 71 76
 - with marked proliferative changes, radiographs of 76
- Annulus fibrosus of cervical disc, 14-15 49
 - illustrations of 15 49
- Analgic position, 100
- Anterior
 - dislocation of the atlas on the axis, 12
 - median fissure, illustration of IV
 - or lateral areas of the chest, tenderness to deep palpation in, 85 92
 - stooping as causing III
 - primary rami, 30
 - scalenus muscle, 145
 - subluxation, 36, 108-112 129
 - persistent, illustrations of 108 110
- Anteroposterior
 - axis, 5
 - narrowing of the foramina, 36-37 40
 - narrowing of the vertebral canal, 66
 - views, 115 119
 - of tremendous value as a diagnostic aid, 115
 - x-ray films of cervical spine with neck in rotation, 9 10
- Anxiety 80
- Apical ligament, 12

- Apophyseal joints, 13 18
 angle of inclination of illustrations of 13
- Arachnoid, 29 33 120
 illustration of 29
- Arachnoiditis, adhesive 120
- Areas of greatest stress and strain, 20-26
 altered by fixation of vertebrae, illustrations of 23 25
- Arm
 and forearm muscles, atrophy of 94
 pain in, 83
 weakness of 85
- Artery
 adhesions of 53
 basilar 33
 internal carotid, 37
 sclerosis of 57
 vertebral, 32 33 55
 illustration of 55
- Arthograph of cervical spine using radio-opaque material, 19
- Arthritis, 71 73 86, 175
 ankylosing 73
 gouty 71
- Articulations, 4-5 15 26-27
 atlanto-axial, 27 45
 atlanto-occipital, 4-5
 cartilage, 15
 posterior absence of 26
- Atlanto-axial
 articulation, 11 27 45
 fracture of facets of 45
 illustrations of 11
 joints, 5-6, 11 12, 16, 6-27
 excessive movement in, 12
 lateral, 11
 motion between, 5
 relationship of 6
 ligaments, illustration of 1
- Atlanto-occipital
 articulations, 4-5
 joints, 15 16
- Atlas, 33 45 66, 79
 and axis, illustration of fractures of which may cause nerve root compression, 45
 backward displacement of 66
 congenital anomalies radiographs of 79
 illustration of superior facet of fracture of 45
 posterior arch of 33 45
 illustration of fracture of 45
 "Atrophic swollen hand," 91
- Atrophy of the arm and forearm muscles, 94
- Autopsy 133
- Avulsion of spinous process, 61 107
 illustration of 107
- Axes of motion, illustrations of 5
- Auditory nerve, sensory changes over the cutaneous distribution of 94
- Axis
 anterior dislocation of the atlas, 17
 fracture of lamina of 45
 odontoid process of 12 13
 superior facets of 11
- B
- Backward
 displacement of the atlas, 66
 movement range of as greater than that forward, 5
 subluxations, 61
- Balance, loss of 55 84 131 134 166
 as relieved by intermittent traction, 166
- Banthine, 130
- Barbiturate, injectable, 141
- Basilar
 artery 33
 impression, 78-79 126
 radiographs of 78
- Bates, 176
- Behan, Richard J., 126, 176
- Bennet, Sir William, 130, 176
- Biceps reflexes, 94 128
 hyperactive, 128

Biochemical alterations accompanying osteoporosis, 73
 "Blackouts," 85 119 131 137
 Blockage of the sub archnoid space, effect of head posture on, 120
 Blood pressure tests, 94
 Blurring of vision 55 84 166
 as relieved with intermittent traction, 166
 Bodies of the cervical vertebrae, 18-20
 Bone fragment, displacement of 40
 Bony
 arch over the vertebral artery 80
 encroachment of the intervertebral canals, 73
 Bovill, 166, 176
 Braces, 130, 133 153 157
 Villar neck, illustration of 156
 shoulder 130, 133 155
 in correct round shoulders, illustration of 157
 Vellan neck, illustration of 156
 Brachioradialis reflex, 94
 Braun, 80, 125 156, 140
 concussion of 80
 lesions of 125 126, 140
 pain resulting from, 125
 Breasted, James Henry 126
 Breath, shortness of 85
 Bronchiolitis, acute suppurative, 133
 Bronchogenic carcinoma, case histories of 127 129
 Bronchopneumonia, 133 134
 Bulging anterior to the nerve root misinterpreted as a posterolateral disc extrusion, 50
 Burns, 86, 175
 Butazolidin, 163

C

Calcereous deposits, 90-91 122, 164 165
 in the cuff tendons, 90-91 122, 164-165

in the musculotendinous cuff 172 174
 illustrations of 173 174
 in tendons of the shoulders, 91 164-165
 Calcification of
 anterior longitudinal ligament, case history of 127
 distal portion of the posterior atlanto-occipital ligament, radiographs of 79
 Calcium therapy, 163
 Callus formation, 65
 Canals, intervertebral, 173
 Capsular and ligamentous structures of intervertebral joints, 16-17 26, 40 50, 57 53 61 63 170
 illustration of 17
 sprains of 53 61 63
 lateral whip-lash, 61
 swelling of 52
 thickening of 40 50, 170
 Capsules
 hypertrophied, 51
 of posterior joints, 17
 Capsulitis, 55 90, 123
 adhesive, 90, 123
 Carcinoma, bronchogenic, case history of 127
 Cardiac failure, 131
 Cardiomotor nerves, 31
 Carotid artery interval 31 32
 Cartilaginous joints, 13
 Case histories of
 bronchogenic carcinoma, 177 129
 cervical nerve root irritation, 127 131
 kyphosis and scoliosis of the upper dorsal vertebrae 127
 neck hyperextension, 129-131
 persistent headaches, 131 134
 spur formation, 127 128
 stressing importance of differential diagnosis, 131 134
 Cavum epidurale, 33

Cerebellar vermis, cyst of 134

Cervical

area posterolateral longitudinal

ligament as denser m, 48

contour pillow 138, 158-163

illustration of 159 162

cord, fusiform enlargement of 129

discs, 14 46-57

annulus fibrosus of 14

illustration of posterior rupture of 47

nucleus, pulposus of 14 50

role of 46-52

vertical diameter of 50

ganglia, 30

laminectomies, 168-169

nerve roots, III 27 30, 32, 35 58, 82 95 125 131 134 165

as extremely vulnerable to compression, 30

compression of 30, 95 134

headaches caused by 165

irritation, 18, 27 30, 176

case history of 127 131

consideration of 32

diagnosis of 82

location and degree of 56-57

mechanism of 35 118

pain caused by 125

ribs as not causing nerve root irritation, 80

spinal canal, injection of radio-opaque material into danger of 122

cord, lesions of 126

fluid in cervical lesions, effect of head posture on the manometries of 120

spine

anteroposterior views of 116-118

arthograph of using radio-opaque material, 19

cineradiographic studies of during treatment with tractorator 145

collars for immobilization of 120, 151 155 164

lateral x ray of 41

limitation of motion from muscle spasm, 22

of patient who had an exploratory operation for a ruptured disc, lateral

radiographs of 170

of patient with gouty arthritis, radiographs of 74

of patient with rheumatoid arthritis, radiographs of 73

radiographs of with and without traction, 147

range of normal motion of 4-11

selection of patients for surgery on, 174

semioaque x-ray of 42

sprain of

miscellaneous causes of 59-60

radiographs of 77

surgical procedures on as not too difficult, 173

with hyperextension, radiographs of 167

sympathetics, 31, 53 55 90

illustration of 31

mechanism of reflex stimulation of 31 53-55

reflex irritation of 90

traction, 56, 78, 120, 127 129 131 133 138, 141 164 166

vertebrae

bodies of 18-20

congenital fusion of 79

illustration of median section of 14

illustration of surfaces of 20

Cervicothoracic outlet, 155

Changes, osteoporotic and psychoneurotic, 163

Chart on segmental distribution of the fifth nerve root, 88

Checking of heart and lungs, 93-95

- Check ligaments, 17
 Chest, pain in, 81
 Children, epiphyseal separations of the odontoid process, in, 13
 Chondromalacia, 18, 40, 51
 Chondromalacic changes, 40
 Chondromas, 51
 Chronic symptoms, acute exacerbations of, 86
 Cineradiographic studies of cervical spines during treatment with tractolator, 145
 Classification of patients, 86-87
 Coburn, 53, 177
 Coccyx, 33
 Collars for immobilization of cervical spine, 120, 151, 155, 164
 Illustration of, 152, 155
 felt, instructions on how to make, 153
 plastic, 152
 Compression
 with fractures, 106, 110, 115, 118, 133
 Illustrations of, 108, 118
 nerve root, 30, 34, 37, 52, 95, 134
 within foramina, 52
 of spinal cord, 48
 Conclusions, 174, 175
 Concussion of the brain, 80
 Congenital
 anomalies of the atlas, radiographs of, 79
 fusion of vertebrae, 52, 77, 79
 radiographs of, 77
 Consideration of cervical nerve root irritation, 32
 Constriction of the
 esophagus, 134
 pupil, 94
 Continuous traction, 138, 150-163
 Contour pillow cervical, 138, 158-161
 Illustration of, 159, 162
 Contraction of prevertebral and lateral vertebral muscles, 95
 Contractures, Dupuytren's, 165
 Cord
 compression of, 45, 66, 70
 lesions, 170, 140
 Cordotomy, 171
 Correction of poor posture, 138, 155, 158
 Coughing, 126, 128, 133
 Cranial cavity, 33
 "Crick" in the neck, 86
 Crushing fractures of vertebral bodies, 43
 Cuff tendons, calcareous deposits in, 90-91, 122, 164-165
 Cunningham, 15
 Cutaneous distribution of the axillary nerve, sensory changes over, 94
 Cymotic, 133
 Cyst of the cerebellar vermis, 134
- ## D
- Daily activities causing prolonged neck flexion, 67, 70
 Danger of injecting radio-opaque material into cervical spinal canal, 122
 Davis, A. G., 60, 95-96, 104-105, 176
 Davis series of lateral radiographs, 96, 104-105
 Deafness, transitory, 84
 Degenerative changes, 18, 22, 26, 37, 51, 67, 70, 122, 144
 about the posterolateral interbody points, 51
 illustration of, 23-25
 as inevitable, 174
 in head of humerus, 127
 of intervertebral discs, 18, 22, 69-70
 of posterior articular processes, 37
 Denticulated ligament, illustration of, 49
 Depression test shoulder, 92

Cerebellar vermis, cyst of 134

Cervical

area posterolateral longitudinal

ligament as denser in, 48

contour pillow 138, 158-163

Illustration of 159 162

cord, fusiform enlargement of 129

discs, 14 46-52

annulus fibrosus of 14

Illustration of posterior rupture of 47

nucleus, pulposus of 14 50

role of 46-52

vertical diameter of 50

ganglia, 30

laminectomies, 168-169

nerve roots, 18 27 30, 32, 35 58

82, 95 125 131 134 165

as extremely vulnerable to compression, 30

compression of 30, 95 134

headaches caused by 165

Irritation, 18, 27 30, 126

case history of 127 131

consideration of 32

diagnosis of 82

location and degree of 56-57

mechanism of 35 58

pain caused by 125

ribs as not causing nerve root irritation, 80

spinal canal, injection of radio-opaque material into danger of 122

cord, lesions of 126

fluid in cervical lesions, effect of head posture on the manometries of 120

spine

anteroposterior views of 116-118

arthograph of using radio-opaque material, 19

cineradiographic studies of during treatment with tractorator 145

collars for immobilization of 120, 151 155 164

lateral x-ray of 41

limitation of motion from muscle spasm, 22

of patient who had an exploratory operation for a ruptured disc, lateral

radiographs of 170

of patient with gouty arthritis, radiographs of, 74

of patient with rheumatoid arthritis, radiographs of 73

radiographs of with and without traction, 147

range of normal motion of 4-11

selection of patients for surgery on, 174

semiblique x ray of 42

sprain of

miscellaneous causes of 59-60

radiographs of 77

surgical procedures on as not too difficult, 173

with hyperextension, radiographs of 167

sympathetics, 31 53-55 90

Illustration of 31

mechanism of reflex stimulation of 31 53 55

reflex irritation of 90

traction, 56, 78, 120, 127 129 131 133 138, 141 164 166

vertebrae

bodies of 18-20

congenital fusion of 79

illustration of median section of 14

illustration of surfaces of 20

Cervicothoracic outlet, 155

Changes, osteoporotic and psychoneurotic, 163

Chart on segmental distribution of the fifth nerve root, 88

Checking of heart and lungs, 93-95

- of the cerebral spine fluid in cervical lesions, 170
- subluxations on the intervertebral foramina, illustration of 36
- Elasticity of the nucleus pulposus of the intervertebral disc, 9
- Elbow
 - epicondylitis at, 165
 - motion, limitation of 84
- Electromyographic studies as of some value in localization of the site of irritation, 87
- Electro-shock therapy 131
- Elevation of the floor of the posterior fossa of the cranium, 79
- Emotional stress, 80
- Epicondylitis, 90, 92, 94 165
 - at the elbow 165
 - lateral, 94
- Epiphyseal separations of odontoid process in children, 13
- Equilibrium, loss of 55 84 131 134 166
- Esophagus, constriction of 134
- Estrogen and androgen therapy 163
- Etymology 59-81
- Evans, J. A., 55 176
- Evelad, upper 31 3., 84
 - muscle of 31 3
 - twitching of 84
- Examination, 87 89 117
 - form used by the author illustration of 89
 - of motor vehicle accident victims inadequacy of 137
- Excessive lubrication, 84
- Exploratory operation, lateral radiographs of 169 17
- Extensor muscles
 - of the forearm, tenderness in, 91
 - weakness of 56
- Extent of mechanical derangements as not indicating severity of symptoms, illustration of 57 58
- Extrusion
 - lateral disc 50
 - of disc material as much less likely to occur posterolaterally or posteriorly in the cervical area, 49-50
 - of disc material through the lateral interbody articulation 46
 - of the intervertebral disc anteriorly 100
- F
- Facet fenestration to relieve nerve root compression, illustration of 1 3
- Facetotomy 173
- Facets, spur formations about the margins of 115
- Fasciitis, 86, 1 5
- Felt collar illustration of how to make, 151
- Fibers
 - dorsal, 78
 - postganglionic, 30-1
 - illustration of 31
 - ventral, 78
- Fibrosis, perineural, 70
- Fibrostenosis, 86, 175
- Fibrotic changes, 90-91 165
 - in the palmar fascia, 165
- Fielding A. F., 9 1 6
- Filum terminale externum, 33
- Fingers, 55 84 94 11 134
 - hyperesthesia of 94
 - numbness and tingling of 84 132, 134
 - swelling and stiffness of 55 84
- Fixation of vertebrae adjacent to narrowed discs, illustration of 111
- Foremen magnum, 33
- Foramina,
 - anteroposterior narrowing of 36-3 40, 44
 - illustration of 44

Diagnosis, *See* 1-4

anteroposterior view of tremen-
dous value as aid in, 115

differential, 125 135

case histories stressing import-
ance of 131 134

of cervical nerve root irritation,
87

Diaphragmatic hernia, 85

Darthermy 138, 163

inductotherm, 138

microtherm, 138

Dietary habits, poor 136

Differences in pain tolerance, 136

Differential diagnosis, 125 135

case histories stressing import-
ance of 131 134

Difficulty in swallowing 85 132
134

Dilation of the pupil, 55

Dilator muscle of pupil, 31 32

Discs

cervical

annulus fibrosus of 14

nucleus pulposus of 14

degenerative changes of, 18

extrusion, bulging anterior of
nerve root misinterpreted as,
50

hard, 51

intervertebral, 13 16, 22, 39 46,
61

degeneration of 22

fracture of, 61

spur formations at the margins
of 39

material, 46, 48 50, 120, 122

as much less likely to occur pos-
terolaterally or posteriorly
in the cervical area, 48-50

extrusion of through the lateral
interbody articulation, 46

removal of 120, 122

narrowed, 39 111 124

intervertebral, at various levels,
illustrations of 39 124

permeated, 120

ruptured, 120-121 168, 170-171

illustration of 171

myelograph of 121

Disease, Ménière's, 166

Dislocations, 12 45-46, 66

forward of inferior facets, 66

posterior 12

Displacement of bone fragment, 40

Distal portion of the posterior at-
lanto-occipital ligament, calcifi-
cation of radiographs, 70

Dizziness, 133

Dorsal

and ventral nerve roots, illustra-
tion of 29

area, 20

fibers, 28

Dratzek, 176

Drooping of shoulders, 67 155

Drugs, 138, 158-159 163

muscle relaxant, 159

therapy with, 158-159 163

tranquilizing 159

use of 138

Dural

covering of the spinal cord, 33-
34

sheath, 29-30 52

or nerve, 29-30

swelling of 52

sleeves of the nerve roots, adhe-
sions of 93

Dura mater spinalis, 29 33-34

illustration of 29

Duodenal ulcer 130-131

Dupuytren's contractures, 165

Dystrophy reflex sympathetic, 90-
91

E

Ear vestibular portion of 32

Edema, 163

Effect of

head posture on the manometrics

- of the cerebral spine fluid in cervical lesions, 170
 - subluxations on the intervertebral foramina, illustration of 36
 - Elasticity of the nucleus pulposus of the intervertebral disc, 9
 - Elbow
 - epicondylitis at 165
 - motion, limitation of 84
 - Electromyographic studies as of some value in localization of the site of irritation, 87
 - Electro-shock therapy 131
 - Elevation of the floor of the posterior fossa of the cranium, 79
 - Emotional stress, 80
 - Epicondylitis, 90, 92, 94 165
 - at the elbow 165
 - lateral, 94
 - Epiphyseal separations of odontoid process in children, 13
 - Equilibrium, loss of 55 84 131 134 166
 - Esophagus, constriction of 134
 - Estrogen and androgen therapy 163
 - Etiology 59-81
 - Evans, J. A., 55 176
 - Eyelid, upper 31 32, 84
 - muscle of 31 32
 - twitching of 84
 - Examination, 87 89 137
 - form used by the author illustration of 89
 - of motor vehicle accident victims inadequacy of 137
 - Excessive lacrimation, 84
 - Exploratory operation, lateral radiographs of 169 172
 - Extensor muscles
 - of the forearm, tenderness in, 91
 - weakness of 56
 - Extent of mechanical derangements as not indicating severity of symptoms, illustration of 57 58
 - Extrusion
 - lateral disc 50
 - of disc material as much less likely to occur posterolaterally or posteriorly in the cervical area, 48-50
 - of disc material through the lateral interbody articulation 46
 - of the intervertebral disc anteriorly 100
- F
- Facet fenestration to relieve nerve root compression illustration of 173
 - Facetotomy 173
 - Facets, spur formations about the margins of 115
 - Fasciitis, 86, 175
 - Felt collar illustration of how to make, 153
 - Fibers
 - dorsal, 28
 - postganglionic, 30-32
 - illustration of 31
 - ventral, 28
 - Fibrosis, perineural 70
 - Fibrositis, 86, 175
 - Fibrotic changes, 90-91 165
 - in the palmar fascia, 165
 - Fielding A. F., 9 176
 - Filum terminale externum, 33
 - Fingers, 55 84 94 132 134
 - hyperesthesia of 94
 - numbness and tingling of 84 132 134
 - swelling and stiffness of 55 84
 - Fixation of vertebrae adjacent to narrowed discs, illustration of 111
 - Foremen magnum, 33
 - Foramina,
 - anteroposterior narrowing of 36-37 40, 44
 - illustration of 44

Diagnosis, 82 124

anteroposterior view of tremen-
dous value as aid in, 115

differential, 125 135

case histories stressing import-
ance of 131 134

of cervical nerve root irritation,
82

Diaphragmatic hernia, 85

Diathermy, 138 163

inductotherm, 138

microtherm, 138

Dietary habits, poor 136

Differences in pain tolerance, 136

Differential diagnosis, 125 135

case histories stressing import-
ance of 131 134

Difficulty in swallowing 85 132
134

Dilation of the pupil, 55

Dilator muscle of pupil, 31 32

Disks

cervical

annulus fibrosus of 14

nucleus pulposus of 14

degenerative changes of 18

extrusion, bulging anterior of
nerve root misinterpreted as,
50

hard, 51

intervertebral, 13 16, 22, 39 46,
61

degeneration of 22

fracture of 61

spur formations at the margins
of, 39

material, 46, 48-50, 120, 122

as much less likely to occur pos-
terolaterally or posteriorly
in the cervical area, 48-50

extrusion of through the lateral
interbody articulation, 46

removal of 120, 122

narrowed, 39 111, 124

intervertebral, at various levels,
illustrations of 39 124

permeated 120

ruptured 120-121 168, 170-171
illustration of 171

myelograph of 121

Disease, Ménière's, 166

Dislocations, 12, 45-46, 66

forward of inferior facets, 66

posterior 12

Displacement of bone fragment, 40

Distal portion of the posterior at-
lanto-occipital ligament, calci-
fication of radiographs, 70

Dizziness, 133

Dorsal

and ventral nerve roots, illustra-
tion of 29

area, 20

fibers, 28

Drasek, 176

Drooping of shoulders, 67 155

Drugs, 138, 158-159, 163

muscle relaxant, 159

therapy with, 158-159 163

tranquilizing 159

use of 138

Dural

covering of the spinal cord, 33-
34

sheath, 29-30, 52

of nerve, 29-30

swelling of 52

sleeves of the nerve roots, adhe-
sions of 93

Dura mater spinalis, 29 33-34

illustration of 29

Duodenal ulcer 130-131

Dupuytren's contractures, 165

Dystrophy reflex sympathetic, 90-
91

E

Ear vestibular portion of 32

Edema, 163

Effect of

head posture on the manometrics

- occipital, 119
 of cervical nerve root, 165
 persistent, 131 134 166
 case history of 131 134
- Head-on collision, injuries occur
 red in, 60, 62
 illustration of whip-lash action
 in, 62
- Heart, 31 94-95
 and lungs, checking of 94-95
- Heat, 85 138-139 159 164
 as most frequently used treat
 ment, 138
 ultrasonic, 139
 use of 138-139
- Hemiarthroses intervertebrales
 laterales," 15
- Hemorrhage, 40, 63 65 115
 and swelling irritation from, 65
 into the joints, 40, 115
 within the sprained capsular
 structures, 63
- Hernia, diaphragmatic, 85
- Herniation, posterolateral, illustra
 tion of 47
- History, form used by the author
 82
- Hormonal imbalances, 73 136, 173
- Horner's syndrome, 94
- Hot moist packs, 138
- Humerus, degenerative changes
 within head of 122
- Hydrochloric acid therapy 163
- Hydrocollator 138
- Hydrocortone, 163 165
 acetate, 165
- Hyocyanine hydrobromide, 159
- Hyperactive reflex, 176, 128
 of biceps, 128
- Hyperalgesia, 88, 125
- Hyperextension, 8-9 20-22 35 37
 52, 60-64 66-69 90, 92 97-98,
 170 129-132, 134 151 157 167
 and hyperflexion, illustration of
 90
 case history of 129 131
- compression test positive, 92
 illustration of 67 68-69
- immobilization in, 153 154
- instructions essential to avoid,
 155 157
- of neck, 70-72, 35 37 52 60-64
 67 120, 132, 134
- phase of whip-lash, 60-61
- point of greatest stress and strain
 in, illustration of 21 22
- postural attitudes causing illus
 tration of 68-69
- radiographs of cervical spines
 with, 167
- view radiograph of 97 98
- Hypertonia, 126
- Hypertrophic
 and degenerative changes, illus
 trations of 23 25 39 113
 changes, use of x ray films to de
 termine, 39-40
 spurs, 37-40, 69-70, 112 113 120
 formation of 112 113
 marginal 69 120
 narrowing of the intervertebral
 canals by 70
 posterolateral interbody joints
 as favored sites of 70
- Hypertrophied capsules, 51
- Hypoesthesia, 94 132
- of fingers, 94
- I
- Imbalance, hormonal, 163
- Immobilization, 90 138, 153 155
 164
 in hyperextension, 153 154
 of cervical spine, illustration of
 collars for 155
 voluntary 90
- Impingement of the synovial mem
 brane of the joint, 65 86
- Inability to flex or hyperextend the
 neck, 84
- Inadequacy of examination of mo
 tor vehicle accident victims,
 137

compressing of nerve roots with-
in, 52
intervertebral, 26-28 112
Foraminal spurs, 37-40
Forearm, pain in, III
Formation of adhesions, 63
Fractures, 7 12 13 40-45 61 65
66, 106-107 110, 115 118-119
128, 133 66
and dislocations 65-66
of the posterior or apophyseal
joints, 65
compression, 43 106, 110, 115
118, 133
Illustration of, 106, 118
of the
axis
and axis which may cause
nerve root compression
Illustration of 45
inferior facet of Illustration
of 45
posterior arch of 45
superior facet of illustration
of 45
body of 4th vertebrae illus-
tration of 106
facets of the atlanto-axial ar-
ticulation, 45
Inferior facet, 45 65 110
Illustration of 110
intervertebral discs, 61
lamina or posterior arch, 66, 107
166
of 2nd vertebrae Illustration
of 102
lateral articular processes, 119
lateral superior facets, 45
odontoid process, 7 12 13 66,
119 166
radiographs of 7
posterior facet, 44 115
Illustration of 44
unilateral, 115
rib, 128
spinous processes, 108, 110

superior articular facet, illustra-
tion of 118
vertebral arch, 44 65 110-115
Illustration of 44 110
unilateral, 115
Fragmentation of osseous tissue, 51
Frozen shoulder 122, 164
Funiform enlargement of cervical
cord, 129

G

Gait, staggering 134
Ganglia, cervical, 30
Ganglion block, stellate, 140
Gay 176
Gentle traction, 163
Glenohumeral motion, limitation
of 90, 122, 164
Gouty arthritis, 71
Graham, 177
Gray rami communicantes, 30
Griffith, 142
Grossman, 177

H

Hadley Lee, 13 80, 176
Halter traction, 151
Hand controlled intermittent trac-
tion, 135 147 150
Illustration of 149
Hard discs, 51
Head
posture
effect of on blockage of the
cervical sub-arachnoid
space, 120
effect on the manometries of
the cerebral spinal fluid in
cervical lesions, 120
tongs in skeletal traction, use of
151
weight of as factor in whip-lash
injuries, 60-61
Headaches, 55 83 119-1209 131
134 165 166

- Joints, 11 18, 26-27 3, 40, 64 66,
70, 115
abnormal laxness of 66
apophyseal, 13 18
angle of inclination of illus-
tration of 13
atlanto-axial, 5-6, 11 12, 16, 26-27
45
excessive movement in 12
lateral, 11
motion between, 5
relationship of 6
atlanto-occipital, 4-5 15 16
cartilaginous, 13
hemorrhage into, 40, 115
lateral intervertebral, 15 18, 37
and intervertebral disc, illus-
tration of 15
osteoarthritic, 64
posterior capsules of 17
posterolateral interbody 70
spur formations about, 115
of vertebral bodies, illustra-
tion of 37 38
synovial, 16
Judovich, 91 142 145 170

K

- Kaplan, L. F., 63 176
Kaplan, L., 120 176
Kennedy F., 120 176
Keyes, D. C., 176
Kulowski, Jacob 176
Kuntz, Albert, 177
Kyphosis and scoliosis of the upper
dorsal vertebrae, case history
of 127

L

- Lacrimation, excessive, 84
Lamina
fractures of 45 66, 166
Laminectomies, 120, 129 168-169
Lateral
articular processes, fractures of
119

- atlanto-axial joints, 11
bending movements, 4 90
illustration of 90
disc extrusions, 50
epicondylitis, 94
interbody articulation extrusion
of disc material, 46
interbody joint 115 173
widening of 115
spur formation at margins of
173
Intervertebral joints, 17 18 37
50, 69 113
capsular ligaments of illustra-
tion of 17
osteophytes of 69
spur formations about illus-
tration of 113
thickening of capsular liga-
ments of 50
radiographs, 99 104-105 169-170
172
Davis series of 104-105
of child's neck with sprain in-
jury of cervical spine, 99
of patients who had exploratory
operations, 169-170, 172
rotation, illustration of 90
superior facets fracture of 45
vertebral muscles, contraction
of 95
views, 95 112
whip-lash sprains of capsular lig-
aments, 61
x-ray of cervical spine, 41
Lesions, 119 120, 122 125 126, 140
cervical, effect of head posture
on the manometrics of the
cerebral spine fluid in, 120
cord, 120, 140
compressing 120
of nerves, 126
of the brain, 125 176, 140
pain resulting from, 125
of the cervical spinal cord 125
126
pain caused by 125

- Inductotherm diathermy 138
- Inferior facet,
 dislocations forward of 66
 fractures of 65
 of atlas, illustration of fracture of 45
 groove of the proximal root, 27
 root, superior groove of 77
- Infections, 126
- Inflammation, 34 70-78, 126
- Inflammatory conditions in posterior joints, 70-78
 reactions of nerve roots, 34
- Injections, 120, 122, 126-127 129-131 134 139-141 163 164 166
 barbiturate, 141
 local anesthetic, 126, 139-141 163 166
 in stellate manner illustration of 140
 into myalgic area, 126
 into nerve, 166
 monocaine, 130-131
 procaine, 120, 126-127 129 134 164
 test with, 126
 radio-opaque material into cervical spinal canal, danger of 122
- Injuries
 acrobatic football, 65
 occurred in head-on collision, 60
 of the intervertebral disc, 61
 to the neck, 83 163
 neck-lash, 163
- Intermittent traction, 78, 120 133 138 147 150, 159 164 166
 blurring of vision as relieved by 166
 hand controlled, 138, 147 150
 illustration of 149
 loss of balance as relieved by 166
 motorized, 78, 138 142 147
 illustration of 143 144 146
- Internal carotid artery 31 37
- Interspinous ligaments, tearing of 100
- Intervertebral
 canals, 40-45 70, 73 112, 173
 bony encroachment of 73
 mechanical derangement of 40-45
 narrowing of by hypertrophic spurs, 70, 112
 disc, 9 13 15 16, 22 39 46, 61 69 70, 100
 and lateral intervertebral joints, illustration of 15
 anterior extrusion of 100
 degeneration of 22, 69-70
 elasticity of the nucleus pulposus of 9
 fractures of 61
 joints, spur formations at the margins of 39
 narrowed, illustrations of at various levels, 39
 foramina, 16, 26-28, 35 36, 65 112
 alterations in, 35
 effect of subluxations on, illustration of 36
 illustration of 16
 narrowing of 65
- Intramedullary neoplasm, 129
- Irritation
 from hemorrhage and swelling 65
 of cervical nerve roots, 66, 125 139 142
 pain caused by 125
 ventral fibers of 66
 reflex sympathetic, 125
- Ischemia, 39 53 96, 138-139
 vasomotor 53
- J
- Jackknife position abdominal distress in, 151
- Jackson, Ruth 82, 89 92 136, 176
 examination form used by 89
 illustration of history used by 82

- Joints, 11 18, 26-27 37 40, 64 66,
70, 115
abnormal laxness of 66
apophyseal, 13 18
angle of inclination of illus-
tration of 13
atlanto-axial, 5-6, 11 12 16, 76-77
45
excessive movement in, 12
lateral, 11
motion between, 5
relationship of 6
atlanto-occipital, 4-5 15 16
cartilaginous, 13
hemorrhage into 40 115
lateral intervertebral, 15 18, 37
and intervertebral disc, illus-
tration of 15
osteoarthritic, 64
posterior capsules of 17
posterolateral interbody 70
spur formations about, 115
of vertebral bodies, illustra-
tion of 37 38
synovial, 16
Judovich, 91 142 145 170

K

- Kaplan, E. F., 63 176
Kaplan, L., 120, 176
Kennedy F 120, 176
Keyes, D. C., 176
Kulowski, Jacob 176
Kuntz, Albert, 177
Kyphosis and scoliosis of the upper
dorsal vertebrae, case history
of 127

L

- Lacrimation, excessive, 84
Lamina
fractures of 45 66, 166
Laminectomies, 120, 129 168-169
Lateral
articular processes, fractures of
119

- atlanto-axial joints, 11
bending movements, 4 90
illustration of 90
disc extrusions, 50
epicondylitis, 94
interbody articulation extrusion
of disc material, 46
interbody joint 115 173
widening of 115
spur formation at margins of
173
Intervertebral joints, 17 18 37
50 69 113
capsular ligaments of illustra-
tion of 17
osteophytes of 69
spur formations about, illus-
tration of 113
thickening of capsular liga-
ments of 50
radiographs, 99 104-105 169 170,
172
Davis series of 104-105
of child's neck with sprain in
jury of cervical spine, 99
of patients who had exploratory
operations, 169 170 172
rotation, illustration of 90
superior facets fracture of 45
vertebral muscles, contraction
of 95
views, 95 112
whip-lash sprains of capsular lig-
aments, 61
x ray of cervical spine, 41
Lesions, 119-120, 122 125 176, 140
cervical effect of head posture
on the manometrics of the
cerebral spine fluid in, 120
cord, 120, 140
compressing 120
of nerves, 126
of the brain, 125 126, 140
pain resulting from, 125
of the cervical spinal cord, 125
126
pain caused by 125

- space occupying 119-120, 122
126
within the spinal canal, 126
- Levator scapulae muscles, tenderness in, 91
- Lewis, 53 177
- Liability claim, 137
- Ligamenta flava, 35
- Ligamentous
and capsular structures, 26, 40,
53 63 145
sprain of 53 63
thickening of 40, 145
- instability 77 103 104
posterior subluxations as oc-
curring in the absence of
103
radiographs of, 77 104
resulting from a sprain of the
neck, subluxations due to,
radiographs of 104
- Ligaments
alar 12
anterior longitudinal, 127 153
classification of 127
stretching of 153
spinal, 12
atlanto-axial, illustration of 17
capsular 16-17
denticulated, illustration of 49
osseo-articular joint as more
susceptible to sprain, 64
posterior longitudinal, 17 35 49
illustration of 17 49
supraspinous, 35
- Limitation
of elbow motion, 84
of glenohumeral motion, 90, 124,
164
of motion of cervical spine from
muscle spasm, 22
- Local anesthetics, 126, 134 138-141
163 164 166
illustration of injection of in
stellate manner 140
injected into myalgic area, in-
jection of 126
injected into the suprascapular
muscles, 164
- Localization, of the site of irrita-
tion, electromyographic studies
as of some value in, 87
- Location and degree of irritation
of cervical nerve root, 56-57
- Long lasting anesthetic agents, 141
- Longus capitis muscles, 94
- Longus colli muscle, 33
- Lordotic curve loss of normal, 100
- Loss of
balance, 45 84 131 132, 134 166
as relieved by intermittent
traction, 166
normal lordotic curve, 100
- Lower rhomboid, area tenderness
in, 91
- Lock, 64
- Lumbar and cervical vertebrae, il-
lustration of median section of
14
- Lungs and heart, checking of 94-
95
- Lymphoid tissue in abnormal
amount in the thymus, persist-
ence of, 134
- M
- Myelography, 119-122, 179
of ruptured disc, 121
- Myocardial degeneration, acute,
134
- Myalgic areas, 88, 126
injection of local anesthetic into,
126
- Muscles,
anterior scalenus, 145
longus capitis, 95
longus colli, 33
of the shoulder girdle and arms,
twitchings of 85
of upper eyelid, 31 32
prevertebral and lateral verte-
bral, contraction of 95
rectus, 95
relaxant drugs for 159

- rheumatism in, 175
 scalene, 95 145
 scalenus anticus, 33
 semispinalis capitis, 165
 spasm of 2^o 53 125 138-139
 141 159
 limitation of motion of cervical spine from, 22
 traction \equiv used in relief of 141
 sub-occipital 26
 suprascapular 139
 trapezius, 165
 weakness of 94
 Musculotendinous cuff calcareous deposits in, illustration of 122 174
 Musser J H 177
 Mobility of cervical spine 4-11
 Moist packs, hot, 138
 Monocaine, 128 130-131 140, 159 164
 Motion between atlanto-axial joints, 5
 Motorized intermittent traction, 78, 138, 142 147
 illustration of 143 144 146
 Motor vehicle accident victims inadequacy of examination of 137
 Microtherm diathermy 138
 Migraine 86, 175
 Miller J E., 142
 Miller neck brace, illustration of 156
 Measures used in treatment, 138-147
 Mechanical derangements, 40-45 57 58
 extent of as not indicating severity of symptoms, illustration of 57 58
 of intervertebral canals 40-45
 Mechanism of
 cervical nerve root irritation, 35 58
 reflex stimulation of the cervical sympathetics, 53 55
 Median section of cervical and lumbar vertebrae illustration of 14
 Membrane of the joint, impingement of synovial, 86
 Menière's disease, 84 166
 Meningeal branch of the spinal nerve, 63
 Mephenesin preparations, 159
 Malignancies, 126
 Marginal hypertrophic spurs, 69 120 122
 Margins of lateral interbody joint, spur formation at, 173
 Massage, use of 138-139
- ## N
- Narrowing of the intervertebral canals
 by hypertrophic spurs, 70
 illustration of 112
 discs, 39 111 124
 at various levels, illustration of 39 124
 foramen, 44 65
 illustration of 44
 Nausea, 85
 Neck
 brace
 Miller illustration of 156
 Yellin, illustration of 156
 "crick" in, 86
 flexion, prolonged, 157
 hyperextension of 20-22, 35 37 52, 60-64 67 120, 129-132 134 155 157
 case history of 129-131
 illustration of 62
 instructions essentials to avoid, 155 157
 inability to flex or hyperextend 84
 motion, normal range of illustration of 90
 muscles, spastic, 128

- sprain injury of radiographs of 104
 - stiffness of 63
 - whip-lash injury to 60-64 83 137 163
 - safety belt as valueless in preventing 60
 - seat belts as increasing and intensifying, 137
 - with and without pillow photographs and radiographs of 160-162
 - Neoplasm intermedullary 119
 - Nerve
 - cardiomotor 31
 - cervical, 28-30
 - dural sheath of 29-30
 - lesions of 126
 - roots
 - adhesions about, 93 173
 - bulging anterior misinterpreted as a posterolateral disc extrusion, 50
 - compression of 35 3 45 52 63 112, 173
 - facet fenestration relieving illustration of 173
 - illustration of fractures of atlas and axis which may be causes of 45
 - symptoms of 63
 - within foramina, 52
 - without mechanical alterations, 112
 - dorsal and ventral, illustration of 29
 - illustration of relationships of 27
 - illustration of safety zone for 47
 - inflammatory reactions of 34
 - irritations of 27 139 142
 - cervical ribs as not causing 80
 - diagnosis of, 112
 - swelling of 52
 - spinal meningeal, 31
 - Nervous
 - system, sympathetic, 30-31
 - tension, 80
 - Neuritis, 86, 175
 - "Neurotics," 86
 - Normal range of neck motion, illustration of 90
 - Nucleus pulposus of cervical disc, 9 14 15 50
 - elasticity of 9
 - illustration of 15
 - Numberness of the fingers, 84 132, 134
 - tongue, 111
- O
- Oblique views, 110, 112 115
 - showing cause for persistent subluxation, 110
 - Obstructions in the vertebral arteries, 53
 - Occipital headaches, 119
 - Occupational attitudes, postural, 67
 - O'Donoghue, Arch F., 166, 177
 - Odontoid process, 6-8, 11 13 66, 119 166
 - epiphyseal separations of in children, 13
 - fracture-dislocations of 7 12 13 66, 119 166
 - radiographs of
 - of atlas, 6
 - of axis, 12 13
 - relationships of the lateral masses to, 6-7
 - radiographs of 6
 - Oppenheimer A., 91 177
 - On-the-door traction, illustration of 150
 - Orbital muscle, reflex stimulation of the sympathetic nerve supply to, 83
 - Oseous tissue, fragmentation of 51
 - Ossification of the posterolateral margin of the posterior atlanto-occipital membrane, 80

Osteo-arthritic joint, ligaments of
as more susceptible to sprain,
64

Osteophytes, 3/-40 69

of lateral intervertebral joints, 69

Osteoporosis, biochemical altera-
tions accompanying 73

Osteoporotic changes, 163

Overriding spinous processes, illus-
tration of 168

Overton, 5² 177

P

Packs, hot moist, 138

Padgett's disease sclerosis of the
base of the skull, 80

Pain

caused by irritation of cervical
nerve roots, 125

caused by lesion within or about
the spinal cord, 125

in the

arm, 83

chest, 83

wrist, 83 130-131

of psychogenic or psychosomatic
origin, 125

reflexly, referred from somatic
and visceral structures, 125

resulting from lesions of the
brain, 125

tolerances, differences in, 136

Palmar fascia, 91 165

fibrotic changes in, 165

Palpitations, 85

Painents, classification of 86-87

Perineural fibrosis, 70

Perizzolo Joseph, 145

Permeated discs, 120

Persistence of lymphoid tissue in
abnormal amount in the thy-
mus, 134

Peristent

headaches, 131 134 166

case history of 131 134

subluxations oblique flexion

views showing cause for
108 110

Peterson, 177

Pharynx, 31

Photographs and radiographs of
neck with and without pillow
160-162

Phystramine II 159

Physostigmine salicylate, 159

Pillow, cervical contour 138 158-
163

radiographs and photographs of
neck with and without, 160-
162

Plastic collar illustration of 152

Pleural effusion 127 128

Poor dietary habits, 136

Poor posture, correction of 138

Position and mobility of neck as
important factors in vulnera-
bility to injury 4

Positive hyperextension compres-
sion test, 92

Postganglionic fibers, 30-32

Posterior

angulation, 101

arch of the atlas, 33 45

fracture of 45

articulations

absence of 26

degenerative changes of 37

lateral-oblique views of 114

atlanto-occipital

ligament, calcification of radio-
graphs of 79

membrane, ossification of the
inferolateral margin of 80

dislocation, 12

facet

unilateral fracture of 44 115

illustration of 44

fora of the cranium, elevation
of the floor of 79

joints

inflammatory conditions in, 70-
78

unilateral subluxation of 117

- longitudinal ligaments, 35
 - illustration of 17 49
 - in the cervical area as denser 48
 - margins of vertebral bodies, illustration of spur formations on, 37 38
 - or apophyseal joints, fractures and dislocations of 65
 - lamina or arch, fracture of 66
 - subluxation, 35 36, 54 61 103 130
 - as occurring in the absence of ligamentous instability 103
 - illustration of 54
 - of vertebral bodies, 61
 - Posterolateral
 - disc extrusion, bulging anterior to the nerve root manifesting as, 50
 - herniation, illustration of 47
 - interbody joints
 - as favored sites of hypertrophic spurs, 70
 - degenerative changes about, 51
 - margins, 17
 - projections, 14-15 48
 - Postural and occupational attitudes, 6
 - Posture correction, 155 158
 - Power brakes as hazardous, 60
 - Preganglionic fibers, illustrations of 31
 - Premenstrual tension, 163
 - Prevertebral and lateral vertebral muscles, contraction of 95
 - Primary ram, anterior 30
 - Procaine, 120 126-129 134 140, 145 159 164
 - injection test, 126
 - Progressive degenerative changes, illustration of 71
 - Prolonged neck flexion, 67 70, 157
 - in daily activities, 67 70
 - Proximal root, inferior groove of 77
 - Pseudo-angina, 86, 175
 - Psychogenic
 - or psychosomatic origin, pain of 125
 - reactions, 80
 - Psychoneurotic changes, 163
 - Psychotherapy 138 163
 - Pupil, dilation of 31 34, 55 94
- R
- Radicular pain, 61
 - Radiographs
 - and photographs of neck with and without pillow 160-164
 - demonstration relationships of lateral masses of atlas to odontoid process, 6
 - made immediately after a whiplash injury 101
 - of
 - ankylosing arthritis of the spine, 75 76
 - basilar impression, 18
 - cervical spine
 - demonstrating the absence of motion between the 5th and 6th vertebrae, 103
 - following a recent sprain injury of the neck, 77
 - in traction, 148
 - of patient with gouty arthritis, 74
 - of patient with rheumatoid arthritis, 73
 - with and without traction, 147
 - with hyperextension, 167
 - congenital anomalies of the atlas, 79
 - congenital fusion, 77
 - Davis series of x ray films, straight lateral view 96
 - fracture of the base of odontoid process, hyperextension view 97 98
 - ligamentous instability 77

Radio-opaque material 17 19 120, 122

danger of injection of into cervical spinal canal, 122

illustration of use of 19

Rami, 30

Range of

backward movement as greater than forward 5

normal motion of cervical spine 4-11

Reactions, psychogenic, 80

Rectus muscle, 95

Recurrent spinal meningeal nerve and its sympathetic communication, illustration of 32

Reduction accomplished by skeletal traction, illustration of 106

Reflex

dystrophy 90-91

hyperactive, 126

stimulation of

cervical sympathetics, 31

mechanism of 53 55

sympathetic supply 83 87

to the orbital muscle, 83

sympathetic irritation, 90 125

Relationship of

atlanto-axial joints, 6

lateral masses to the odontoid, 7

nerve roots, illustration of 27

Removal of disc material, 120, 122

Respiratory infections, upper 73

Rheumatoid arthritis, radiographs of the cervical spine of a patient with, 73

Rib fracture, case history of 127 128

Role of the cervical disc, 48-52

Round shoulders, illustration of braces used to correct, 157

Ruedemann, Albert D 177

Rupture, 100

Ruptured disc, 47 120-121 168 170-171

illustration of 47 121 171

myelograph of 121

lateral radiographs of the cervical spine of patient who had an exploratory operation for 170

S

Safety belts,

as valueless in preventing whiplash injury to neck, 60

use of 137

zone for nerve roots, illustration of 47

Saline solution, 165

Scalene muscles, 33 91 95 145

scalenus anticus, 33

tenderness of 91

Scapula, supermedial angle of 139-140

Sclerosis of the

artery 52

base of the skull in Padgett's disease 80

Scoliosis and kyphosis of the upper dorsal vertebrae case history of 127

Seat belts

as increasing and intensifying neck injuries, 137

use of 137

Sedative, 159

Segmental distribution of the fifth nerve root, chart on, 88

Selection of patients for cervical spine surgery 174

Semioaqueous x ray of cervical spine, 42

Semispinalis capitis muscles, 165

Sensation of "blacking out" 85

Sensory changes over the cutaneous distribution of the axillary nerve, 94

Severity of symptoms, illustration of mechanical derangements as not indicating 57 58

- Shock treatment, 132
- Shortness of breath, 85
- Shoulder
braces, 130, 133 155 157
to correct round shoulder illustrations of 157
cuff calcareous deposits within tendon of 91
illustration of 123 124
depression test, 92-93
illustration of 93
drooping of 67
films, 122 123
frozen, 122 164
joint, stiffness in, 84
muscles, twitchings of 85
tenderness at tip of 91
- Sites of deep tenderness, illustration of 92
- Skeletal traction, 142
reduction accomplished by illustration of 106
use of head tongs in, 151
- Skin test, 141
- Skull traction, 56, 141 142
- Sneezing, 126, 128, 133
- Solution, saline, 165
- Somatic and visceral structures, pain reflexly referred from, 125
- Space occupying lesion, 119 120, 122, 126
within the spinal canal, 126
- Spasm, muscle, 53 125 138-139 159
- Spasticity 126, 128
of neck muscles, 128
- Specific conditions, treatment of 163 173
- Spinal canal
injection of radio-opaque material into, damage of 122
space occupying lesions with in, 126
- cord
compression of 48
dural covering of 33-34
pain caused by lesion within or about, 125
meningeal nerves, 31 32 63
illustration of 32
- Spine as more subject to injury than any other part of vertebral column, 4
- Spinous processes, 61 108, 110
avulsion of the tip of 61
fractures of 108 110
- Sprain
injury of neck, radiographs of, 99 104
ligaments of osteo-arthritic joints as more susceptible to, 64
of capsular structures, 53 63
hemorrhage within, 63
swelling of 63
of cervical spine, miscellaneous causes of 59-60
- Spur formations, 18, 37-40, 48, 69-70, 113 115 120, 122, 127 128 173
case history of 127 128
foraminal, 37-40
marginal hypertrophic, 37-40, 69-70, 115 120-122, 173
of the intervertebral disc joints, 37 39 115 173
of vertebral bodies, illustration of, 37 38
- Scagging gait, 134
- Seindler A., 100 177
- Stellate ganglion block, 140
- Sternomastoid muscles, tenderness in, 91
- Stiffness
in the shoulder joint, 84
of the neck, 63
- Stoolkey B., 51 177
- Scooping as causing anterior chest pain, 85
- Straight lateral view Davis series of x-ray films, radiograph of 96
- Straining at stool, 128

- Stress and strain
 areas of altered by fixation of
 vertebrae illustration of 23
 25
 in hyperextension illustration of
 " " "
- Stretching of anterior longitudinal
 ligament, 153
- Sub-arachnoid space, effect of head
 posture on the blockage, 170
- Subclavian trunk, 32
- Subluxations, 35 37 54 61 65 86,
 89 100-112, 119 129-130
 anterior 36, 100-112 129
 backward, 61
 due to ligamentous and capsular
 instability resulting from a
 sprain injury of the neck,
 104
 effect of on the intervertebral
 foramina, illustration, 36
 of the atlas, illustration of 119
 posterior 35 36, 54 130
 illustration of 54
 unilateral, 65 86, 89
- Sub-occipital muscles, 26
- Sodeck, 55
- Sunderland, Sydney 56, 177
- Superior
 facets of the axis, 11
 groove of inferior root 27
- Suprascapular muscles, 91 139 164
 local anesthetic injected into 164
 tenderness in, 91
- Supraspinatus muscles, tenderness
 in, 91
- Supraspinous ligament, 35
- Surfaces of cervical vertebrae, il-
 lustration of 20
- Surgical procedures on the cervical
 spine as not too difficult, 173
- Swallowing difficulty in, 85 132
 134
- Swelling of
 capsular structures of lateral in-
 tervertebral joints, 52
 dural sheath, 52
 nerve roots, 52
 sprained structures, 63
 and stiffness of the fingers, 55 84
- Sympathetic
 communication of recurrent
 spinal meningeal nerve il-
 lustration of 32
 irritation, reflex, 175
 nerve supply to the orbital mus-
 cle, reflex stimulation of 83
 nervous system, 30-32
 supply reflex stimulation of 55
 87
- Symptoms of nerve root compres-
 sion, 63
- Synovial
 impingement of membrane of a
 posterior joint, 65 86
 joints, 12 16
 lungs, 15
- Synovitis or capsulitis, toxic, 73
- T
- Tests, blood pressure, 94
- Tension, premenstrual, 163
- Tendinitis, 55 90 173 175
- Tenderness in various muscles,
 chest and shoulder 91 92
- Tearing of the interspinous liga-
 ments, 100
- Thymus, persistence of lymphoid
 tissue in abnormal amount in,
 134
- Thickening of capsular ligaments,
 40, 50, 145
 of the lateral intervertebral
 joints, 50
- Therapy
 drug 158 159
 calcium, 163
 hydrochloric acid, 163
 electro-shock, 131
 x ray 129
- Tingling and numbness of the fin-
 gers, 84
- Toxic capsulitis or synovitis, 73
- Toxemia, acute, 134

Tophaceous formations, 71
 Tongue, numbness of 84
 Trolard A., 15 177
 Triceps reflex, 94
 Traction, 56, 78, 120, 127 129 131
 133 138, 141 165 166
 as used in relief of muscle spasm,
 141
 continuous, 138, 150-163
 gentle, 163
 halter 151
 intermittent, 78 120, 133 138,
 147 150, 159 165 166
 blurring of vision as relieved
 by 166
 hand controlled, 138, 147 150
 illustration of 149
 loss of balance as relieved by
 166
 motorized, 78, 138, 147 150
 illustration of 143 144 146
 radiographs of cervical spine
 with and without, 147 148
 skeletal, use of head tongs in,
 151
 skull, 56, 141 147
 Tractolator 143 146
 (bed unit) illustration of 144
 146
 (chair unit) illustration of 143
 cineradiographic studies of cervi-
 cal spines during treatment
 with, 145
 Transitory deafness, 84
 Transverse axis, 5
 Trapezius muscles, 91 165
 tenderness in, 91
 Treatment, 132, 136-175
 measures used in, 138-147
 of specific conditions, 163 173
 Tumors, 126
 Twitchings of the
 muscles of the shoulder girdle
 and arms, 85
 upper eyelid, 84

U

Ulcer duodenal, 130-131
 Ultrasonic heat, 139
 Unilateral
 fracture of a vertebral arch and
 posterior facet, 115
 subluxations, 65 86, 89 117
 acute, 89
 Upper
 eyelid, twitching of 84
 respiratory infections, 73
 rhomboid, area tenderness in, 91
 Use of
 diathermy 138
 drugs, 138, 158-159 163
 head tongs in skeletal traction,
 151
 heat, ultrasonic and hot moist
 packs, 138-139
 local anesthetic, 126, 138
 massage 138-139
 psychotherapy 138
 seat belts, 137
 traction, 138
 vitamins, 159 163

V

Vasoconstriction, 55 56
 Vasomotor ischemia, 53
 Ventral
 and dorsal nerve roots, illustra-
 tion of 29
 fibers, 28-29 66
 of the nerve roots, irritation
 of 66
 Vertebrae, congenital fusion of 5
 Vertebral
 arch, fractures of 44 65 110, 115
 illustration of 110
 unilateral, 115
 arteries, 32 33 53 55 80
 anatomy of 32 33
 bony arch over 80
 illustration of 55
 obstructions in, 53
 bodies

- Illustration of spur formations
on the posterior margins
of 37 38
posterior subluxations of 61
canal, anteroposterior narrowing
of 66
- Vertical
axis, 5
diameter of the cervical discs, 50
- Vestibular portion of the ear 37
- Views, anteroposterior 115 119
- Visceral and somatic structures,
pain reflexly referred from,
125
- Vision, blurring of 55 84 166
as relieved by intermittent trac-
tion, 166
- Vitamins, use of 159 163
- Voluntary immobilization 90
- Vomiting, 85
- Von Luschka, 15 177
- W
- Weakness of
arm, 85
extensor muscles, 56
- Webb, 177
- Weight of head as whip-lash fac-
tor 60-61
- Whip-lash
action in head-on collisions, illus-
tration of 62
hyperextension phase of 60-61
injury to neck, 60-64
radiographs of 101 107
safety belts as valueless in pre-
venting 60
weight of head as factor in, 60-
61
sprains of capsular ligaments, lat-
eral, 61
- White rami communicantes, 30
- Widening of a lateral interbody
joint space, 115
- Woodhall, 177
- Wrist, pain in, 83 130-131
- X
- X ray
films, use of to determine hyper-
trophic changes, 39-40
findings, 95 124
therapy 129
- Y
- Yellin, Louis, 142 143 156
neck brace, illustration of 156